AIUM Image Library: Fetal Echocardiography



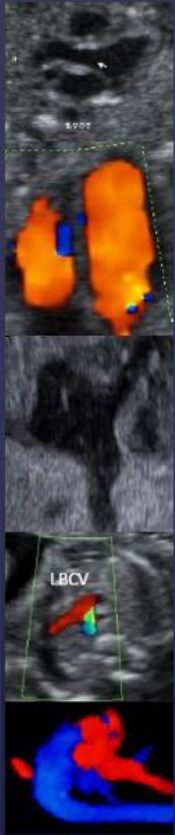

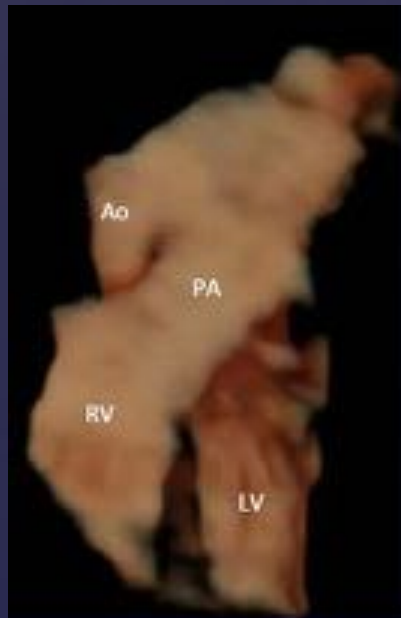

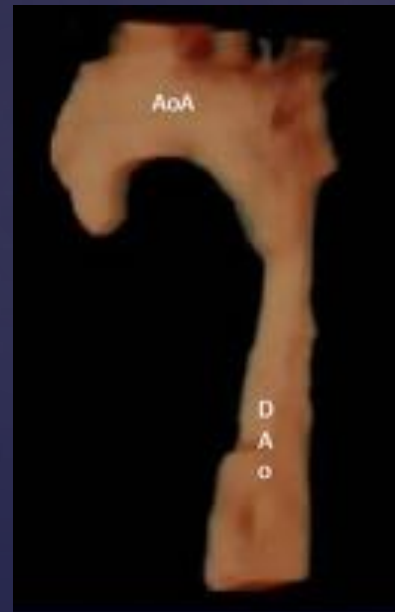

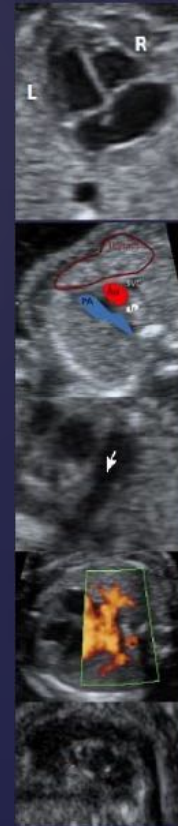

*The American Institute of Ultrasound in Medicine thanks GE for providing equipment used to obtain some of the images within this document.
We appreciate their commitment and generous support for ultrasound education.*

Second Trimester Cardiac Apex Position



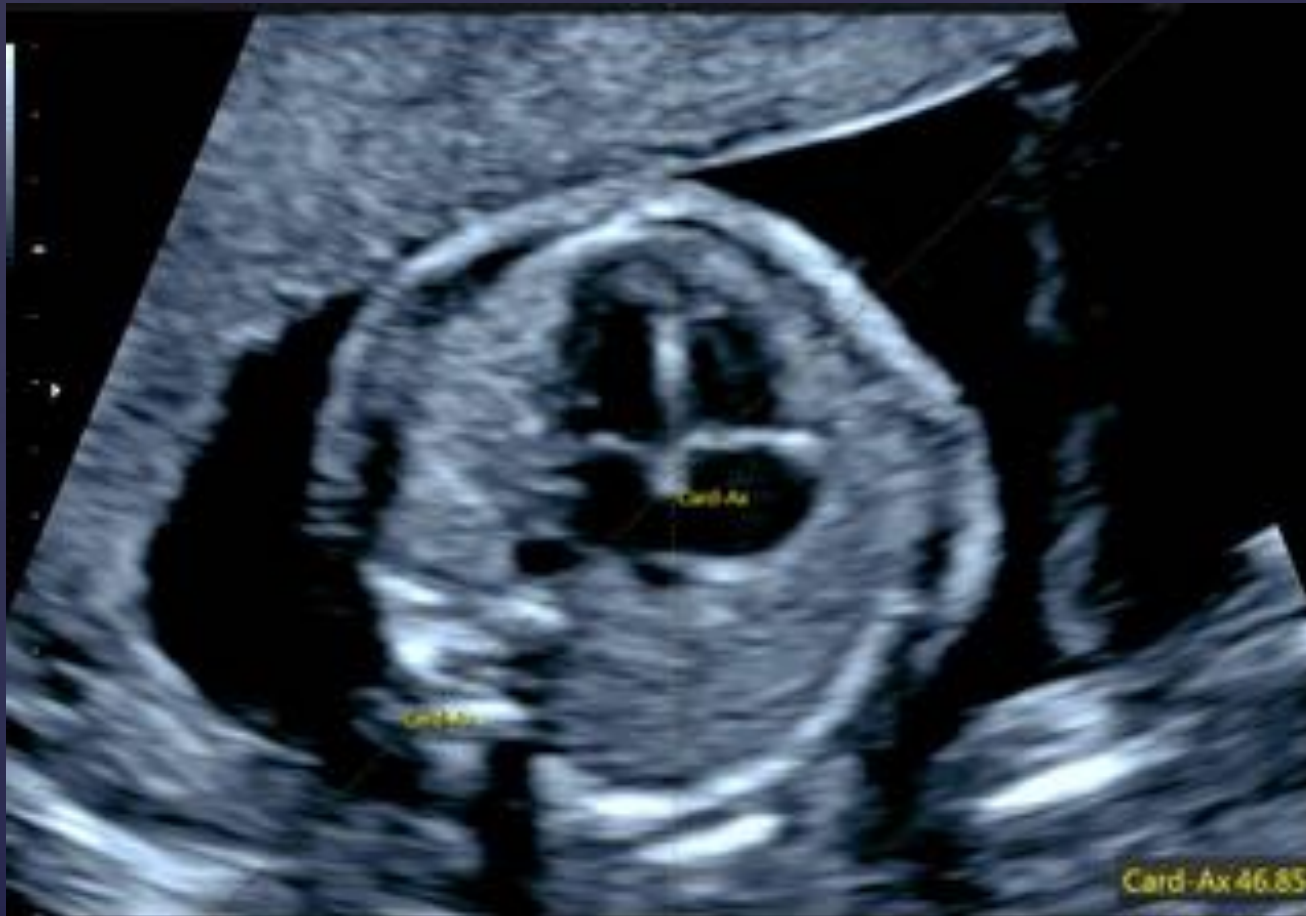

Second Trimester
Situs: Breech Presentation



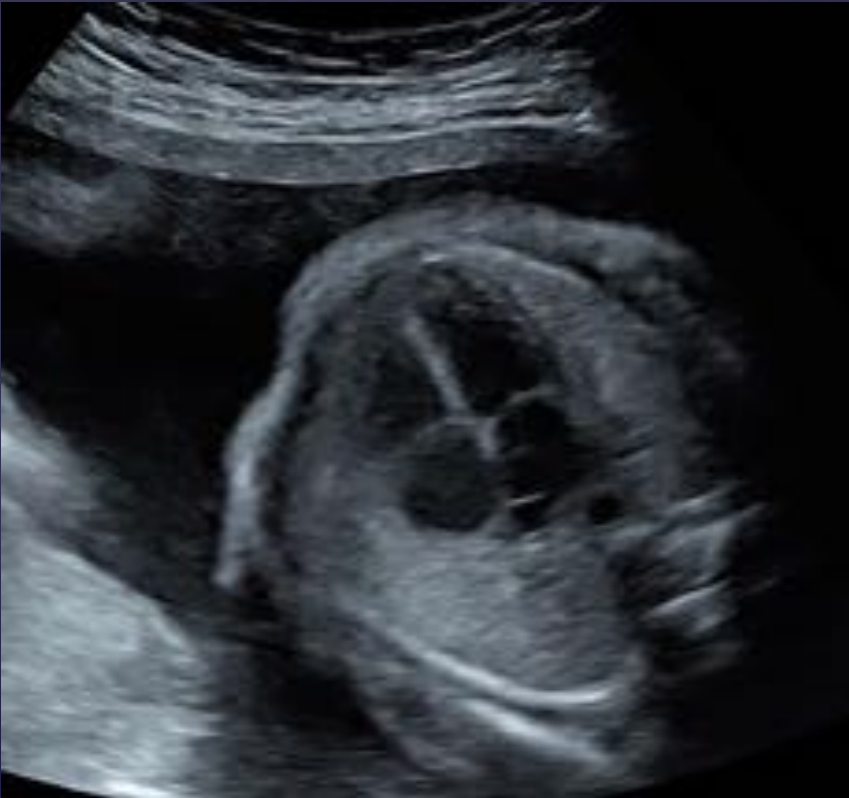

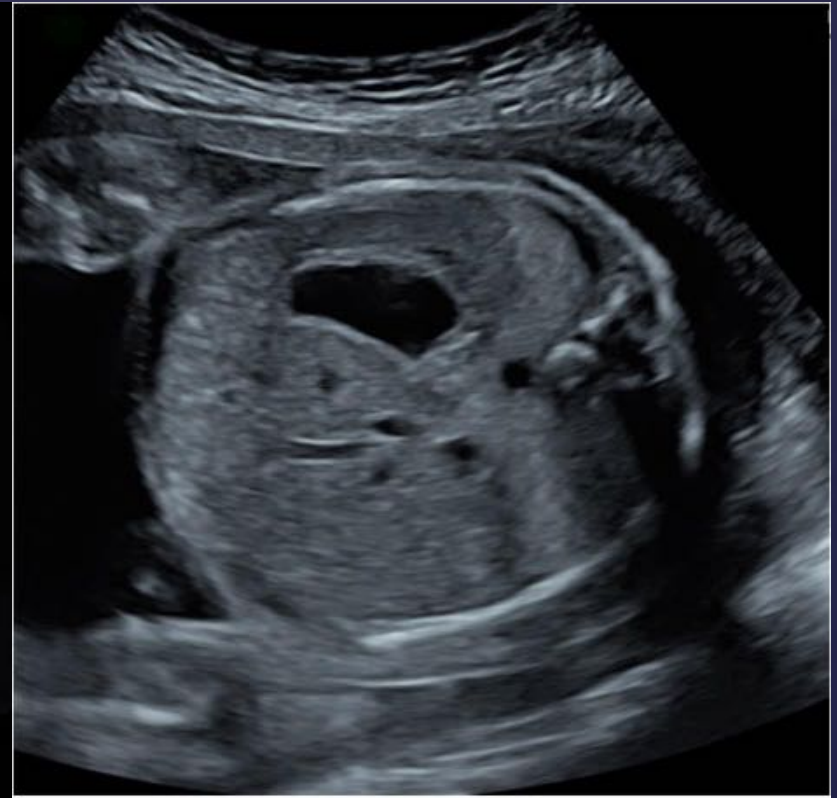

Second Trimester

Situs: Cephalic Presentation



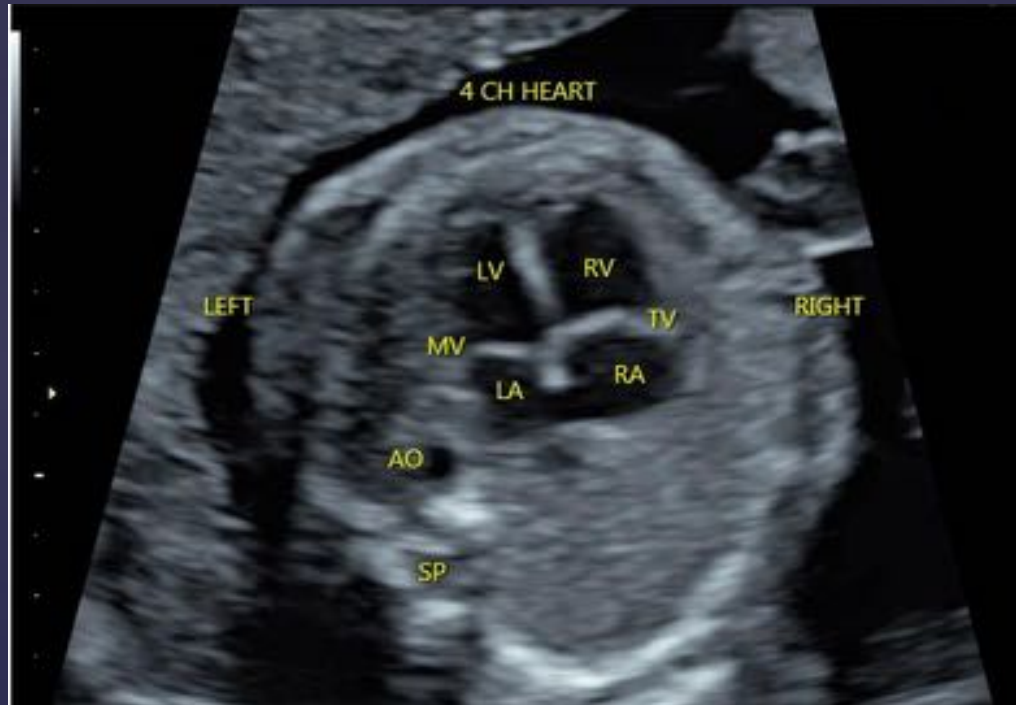

AO = aorta
LA = left atrium
LV = left ventricle
MV = mitral valve

RA = right atrium
RV = right ventricle
SP = spine
TV = tricuspid valve

Second Trimester M-Mode



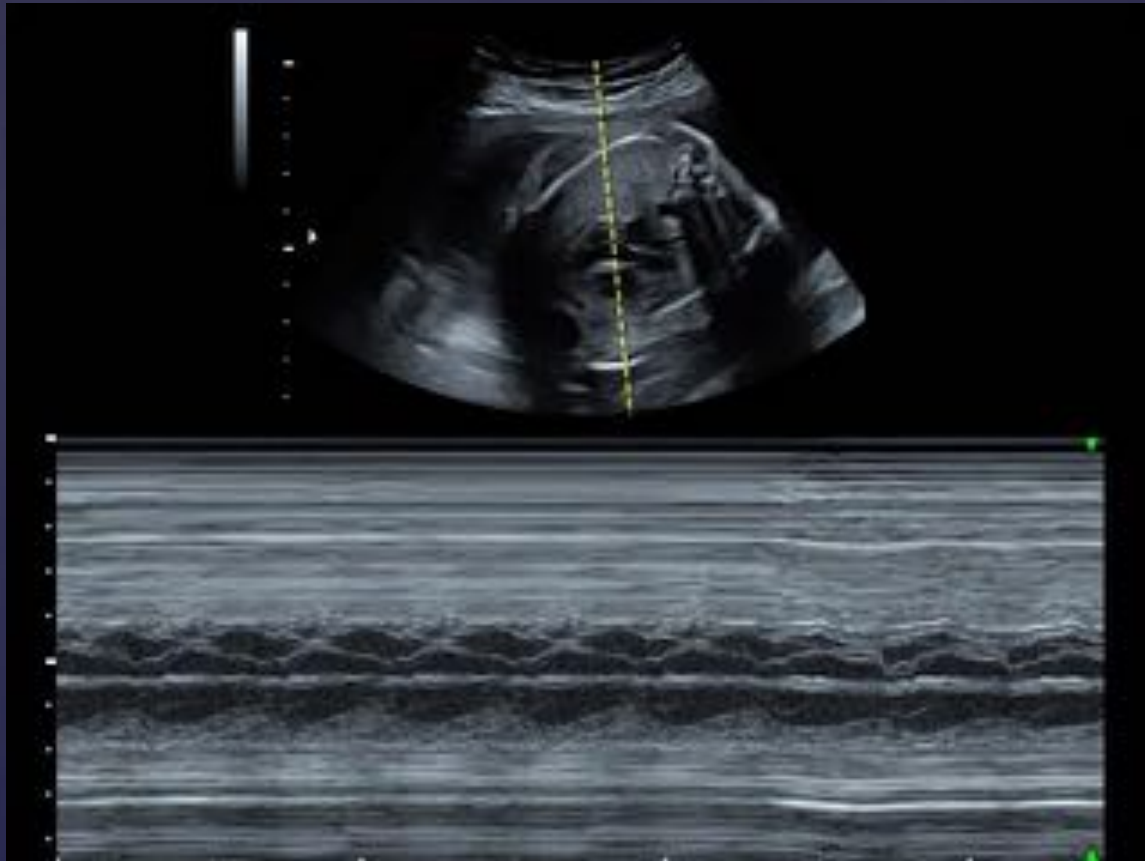

Second Trimester Left Ventricular Outflow Tract (LVOT)



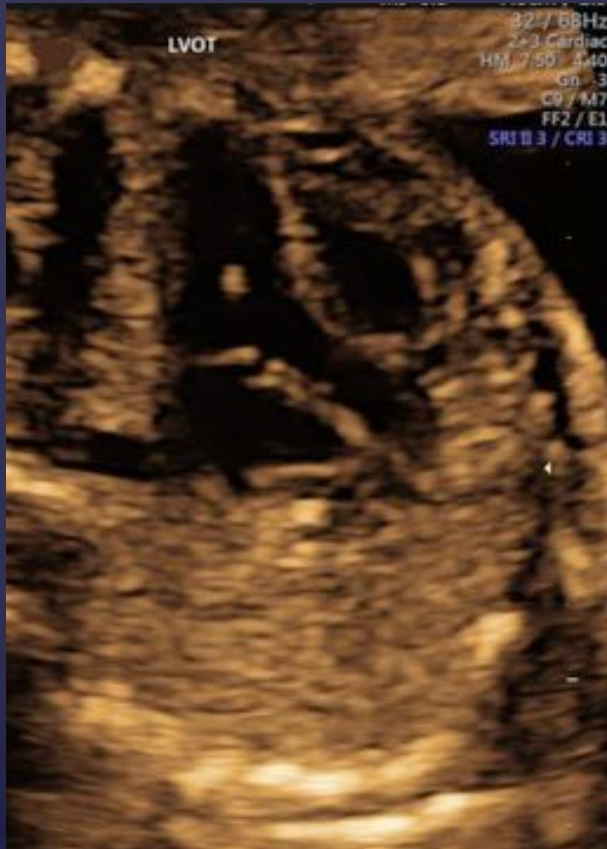

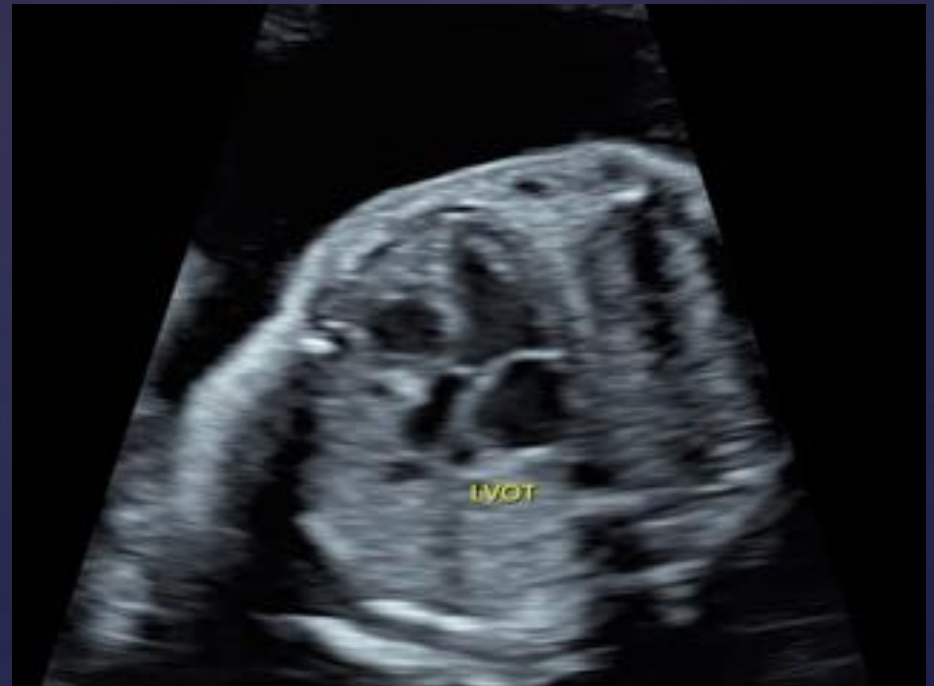

Second trimester
Right Ventricular Outflow Tract
(RVOT)



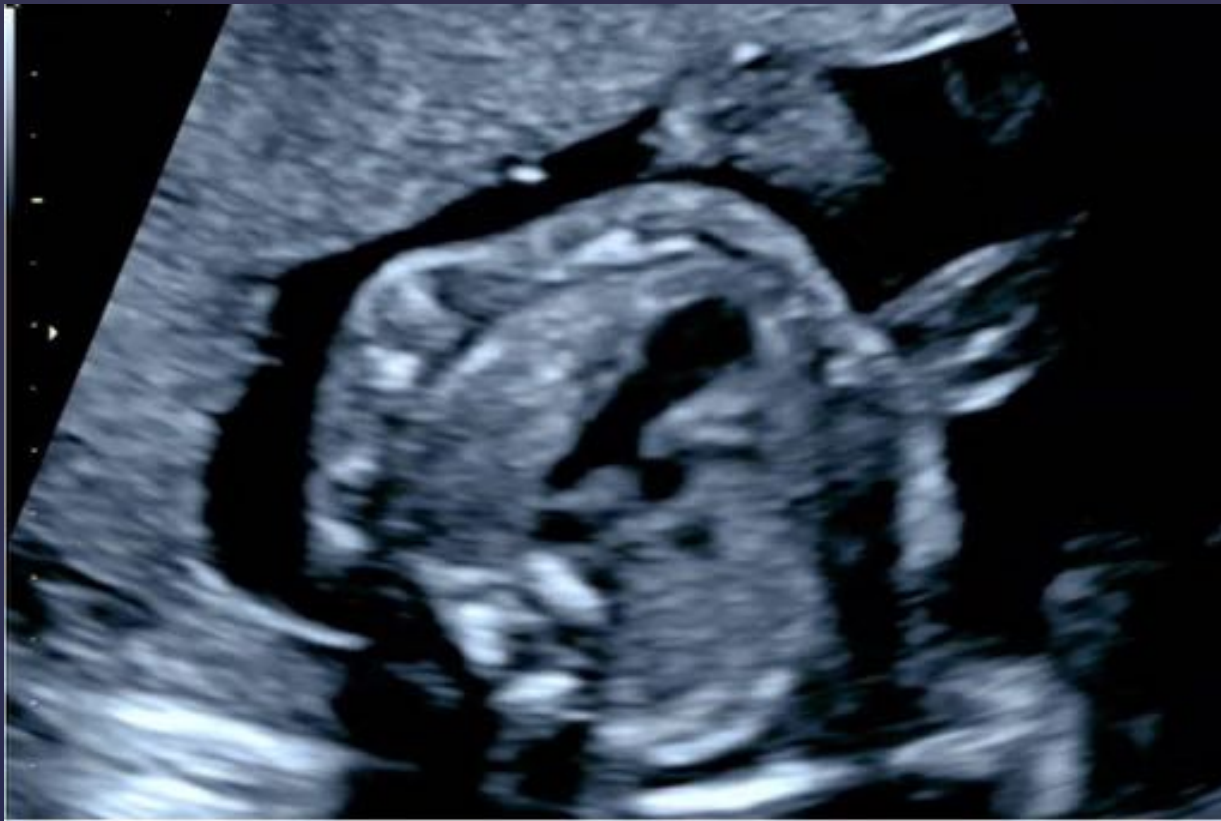

Second trimester
Right Ventricular Outflow Tract



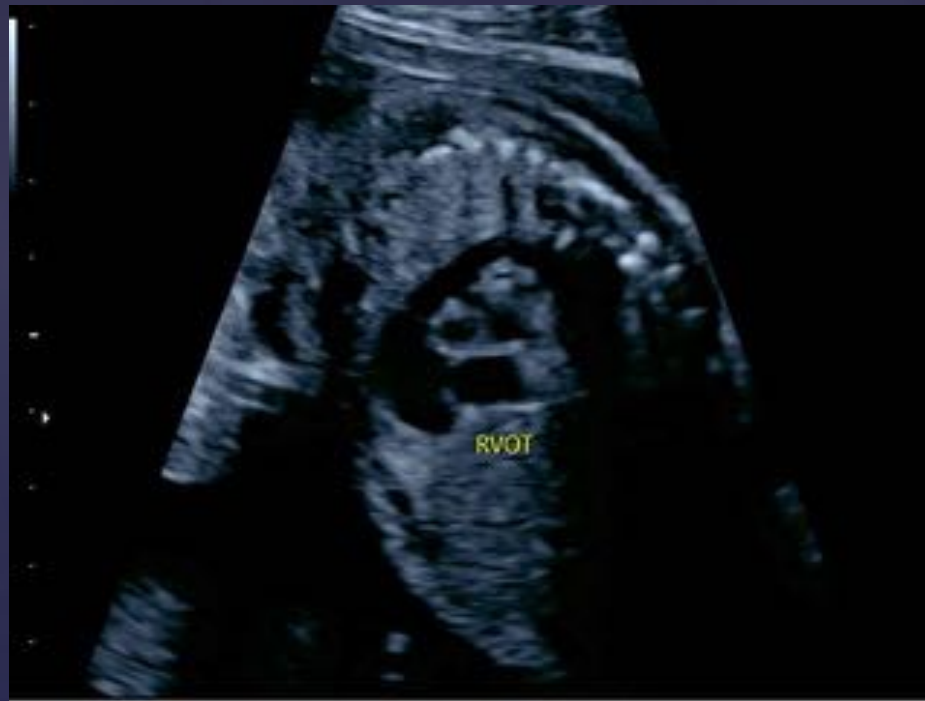

RVOT = right ventricular outflow tract

Second trimester
Outflow Tracts: *Short Axis View*



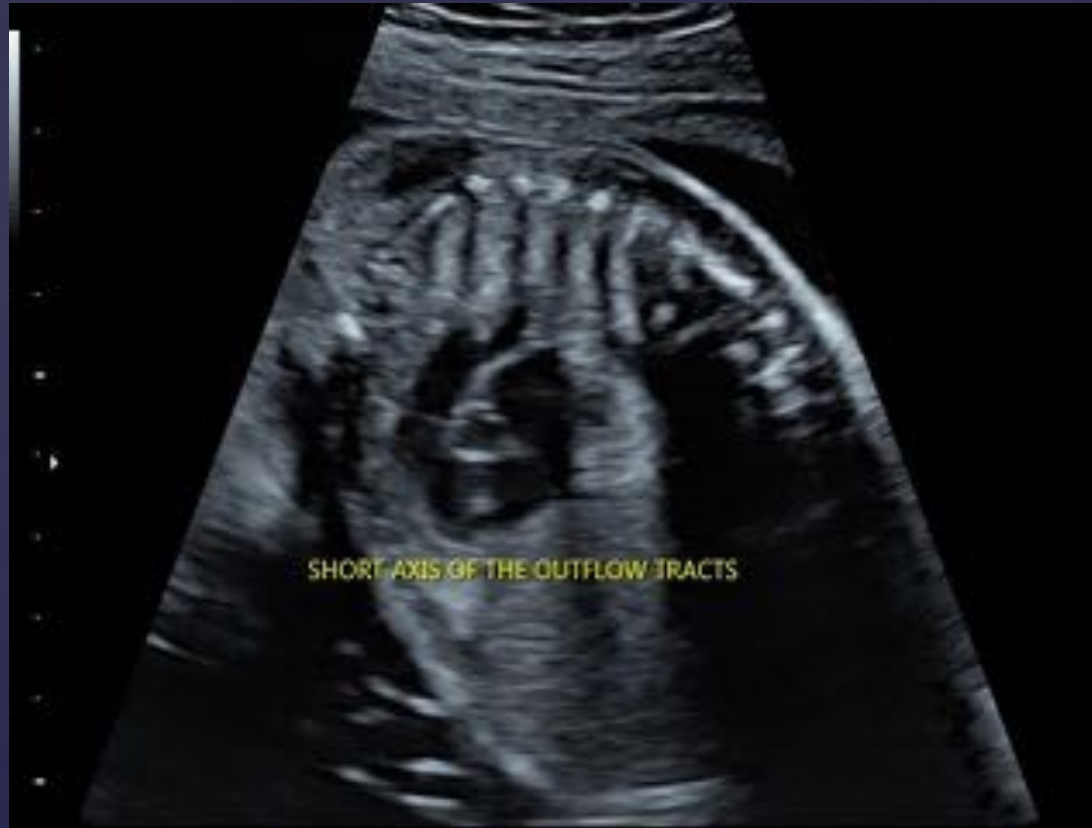

Second Trimester
Great Vessels: *Short Axis View*



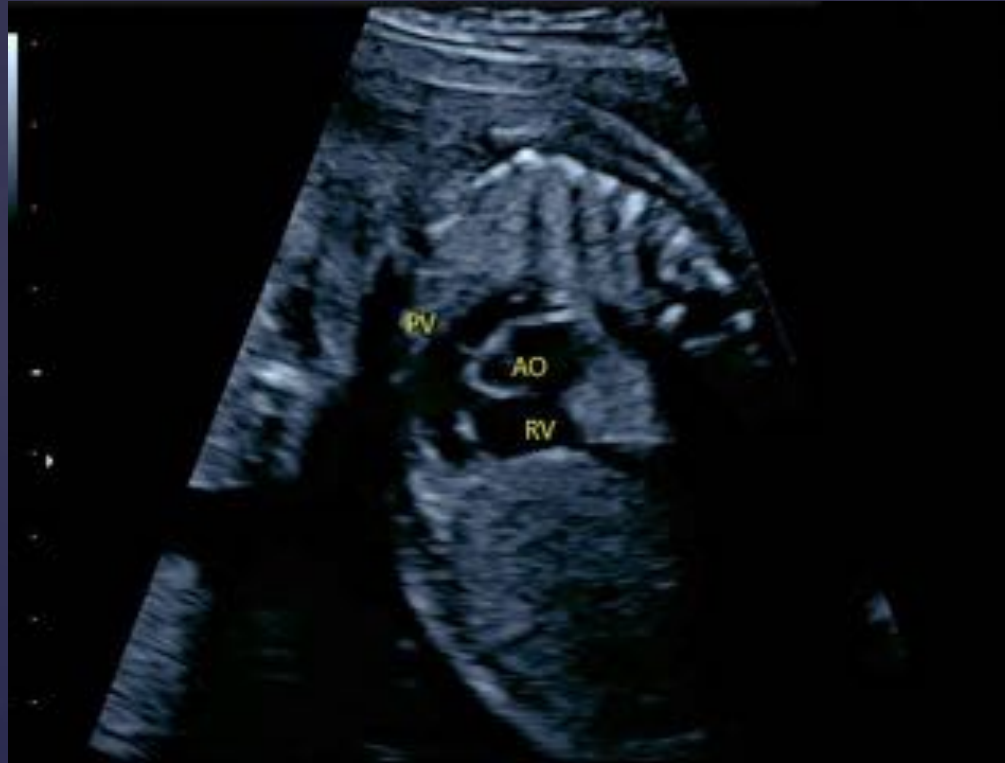

AO = aorta

PV = pulmonary vein

RV = right ventricle

Second Trimester 3 Vessel Views

Ductal Arch View



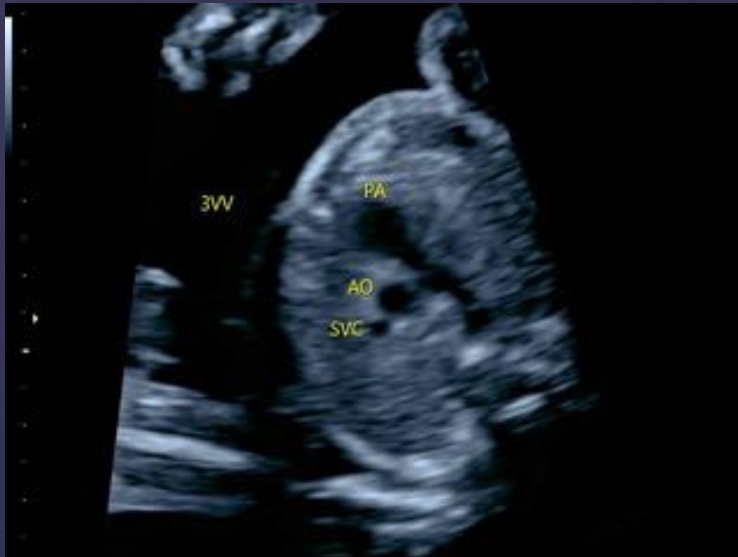

3 Vessel & Trachea View



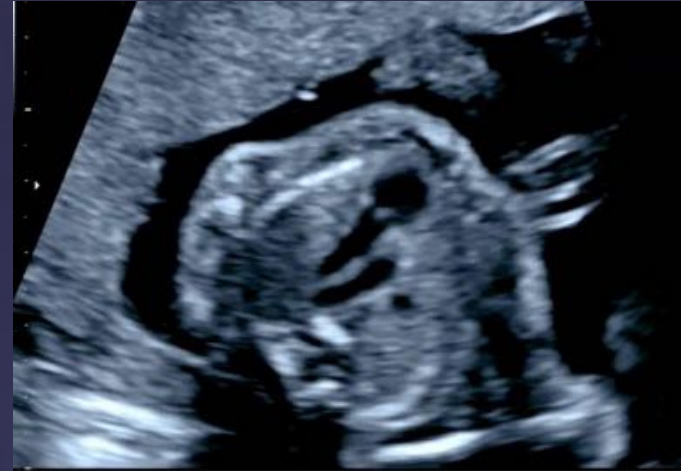

3 Vessel View



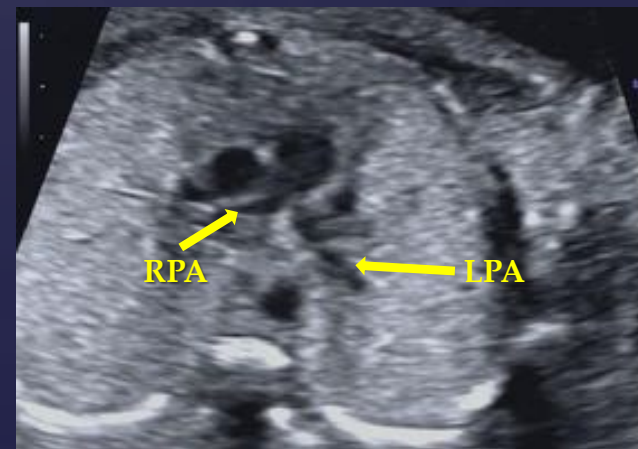

AO = aorta
PA = pulmonary artery
SVC = superior vena cava
LPA = left pulmonary artery
RPA = right pulmonary artery

Second Trimester 3 Vessel & Trachea (3VT) View



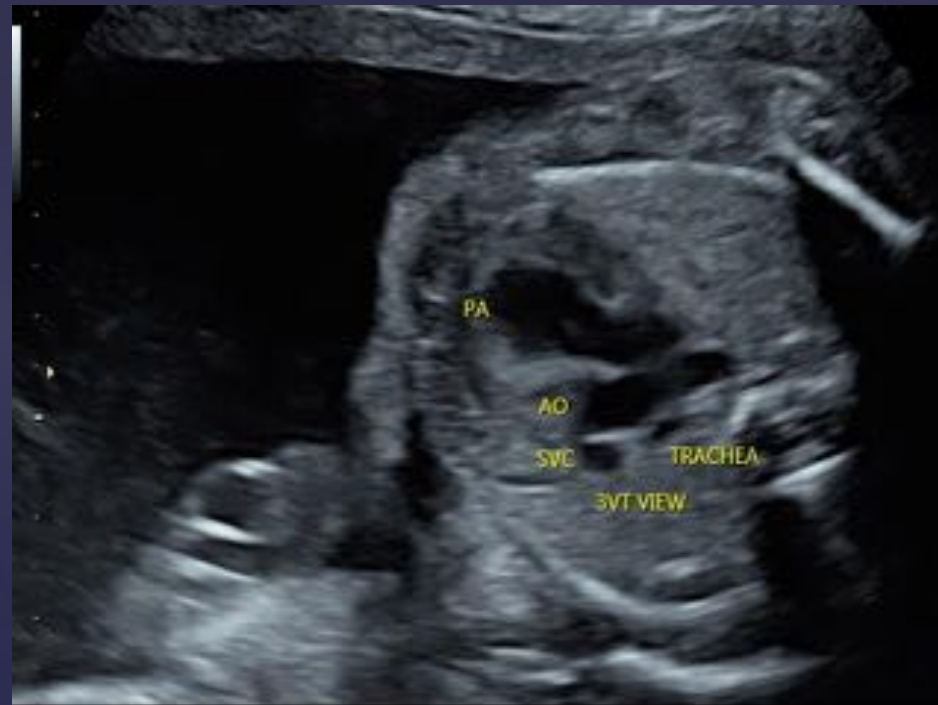

PA = pulmonary artery

AO = aorta

SVC = superior vena cava

Third Trimester 3 Vessel & Trachea (3VT) View



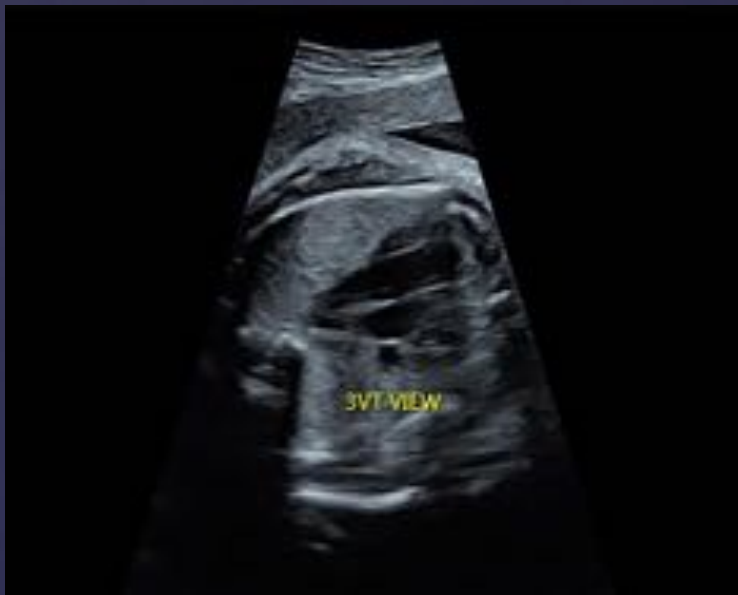

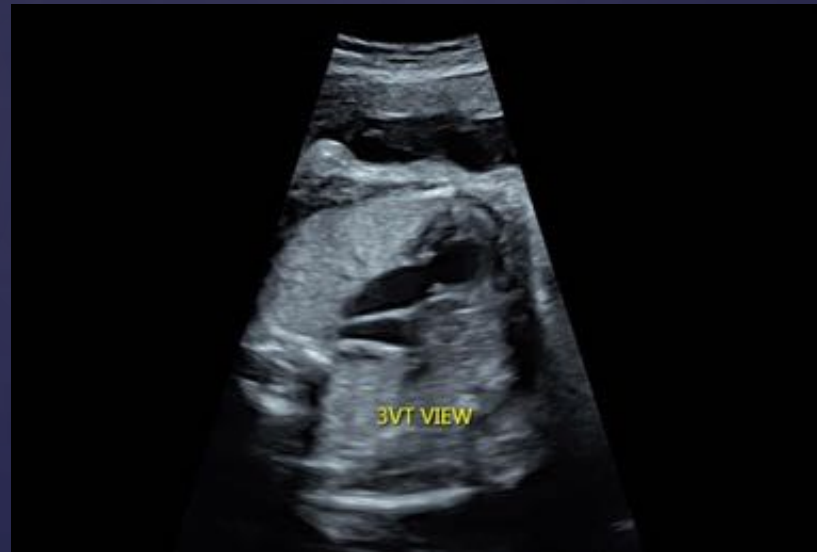

Second Trimester
Pulmonary Veins (PV)



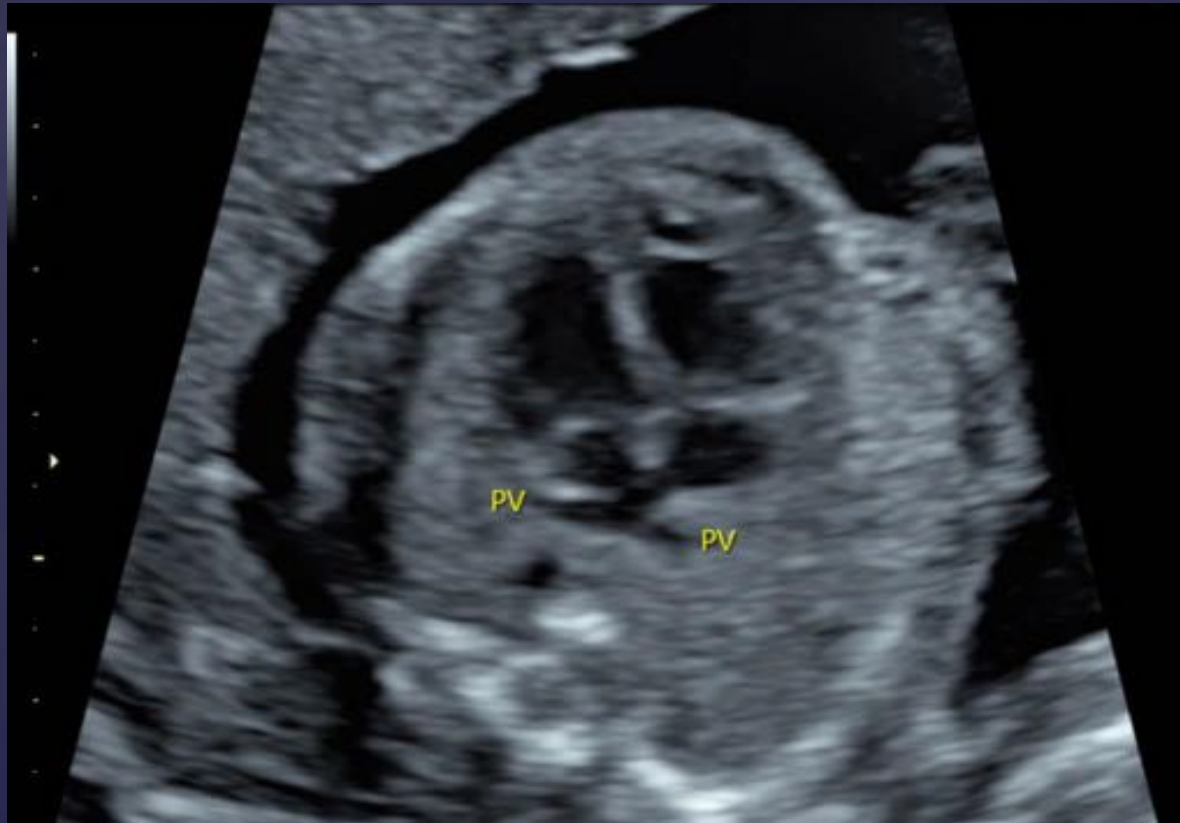

Second Trimester Aortic Arch



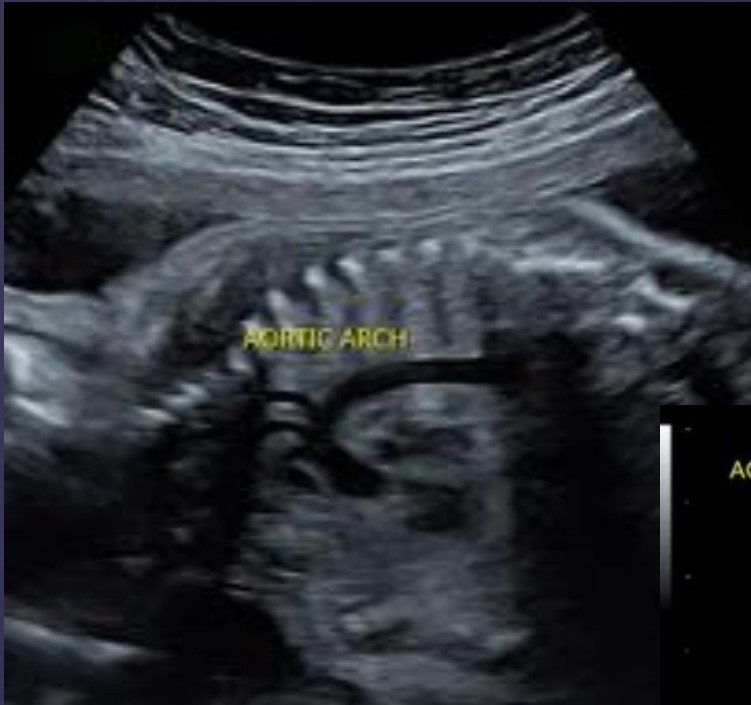

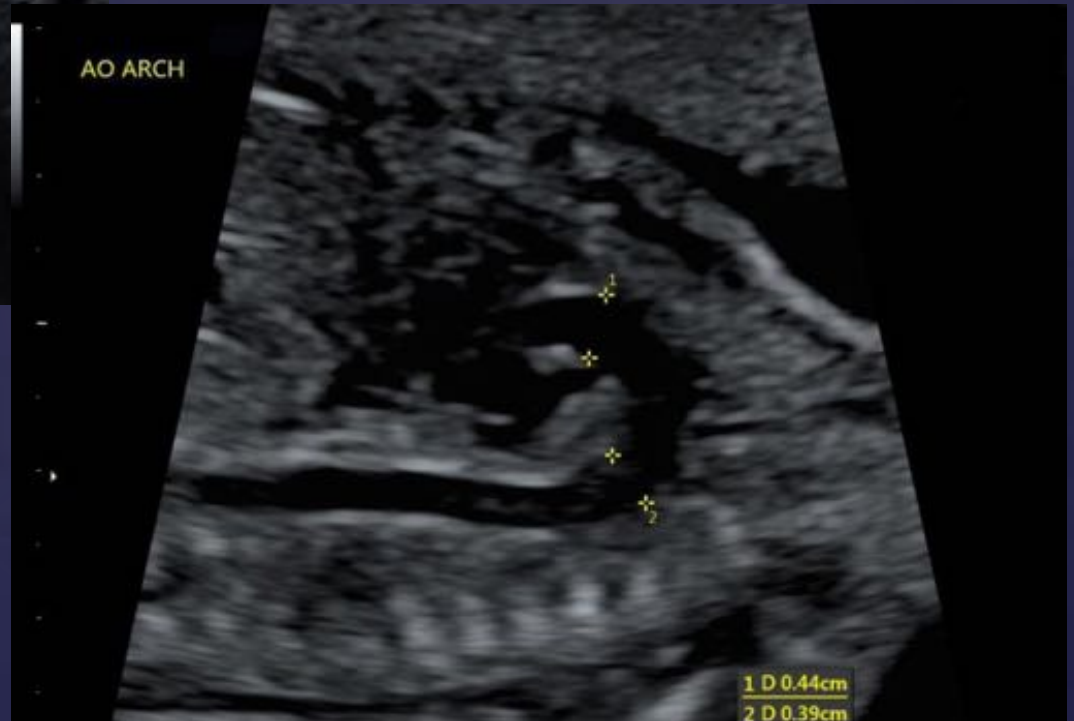

Second Trimester Ductal Arch

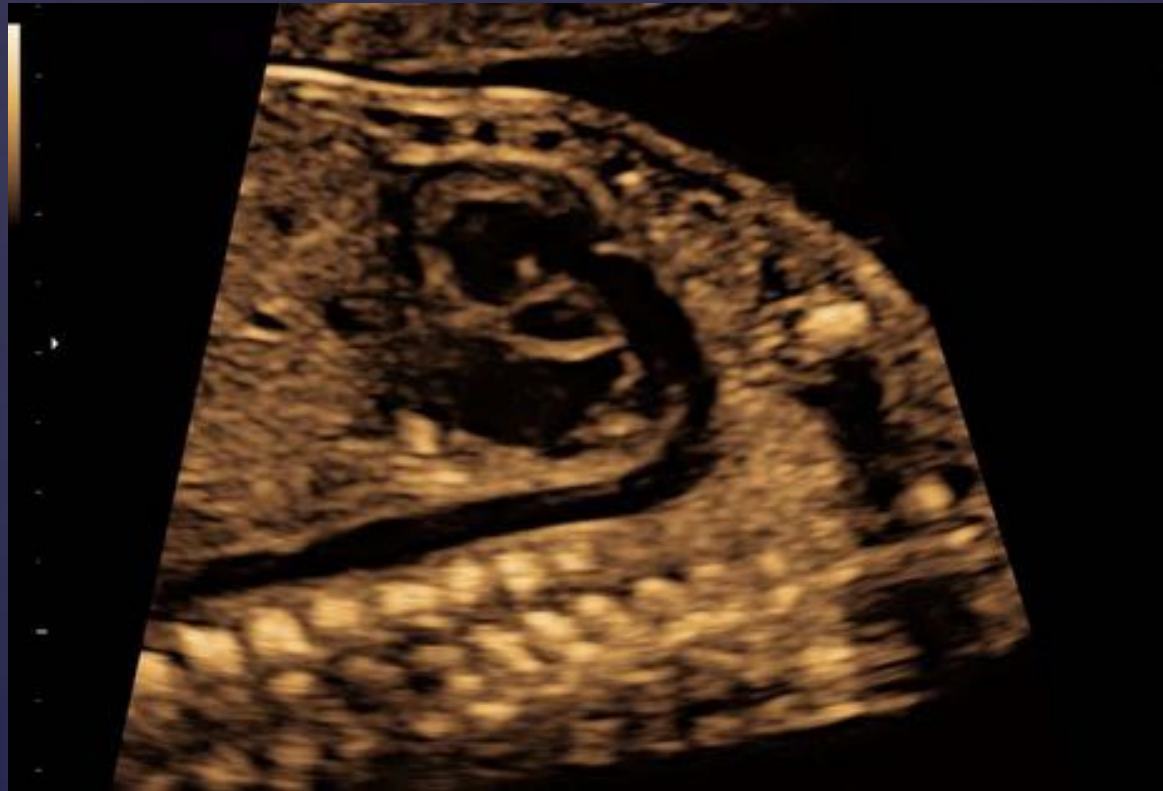

Second Trimester
Ventricles: *Short Axis View*

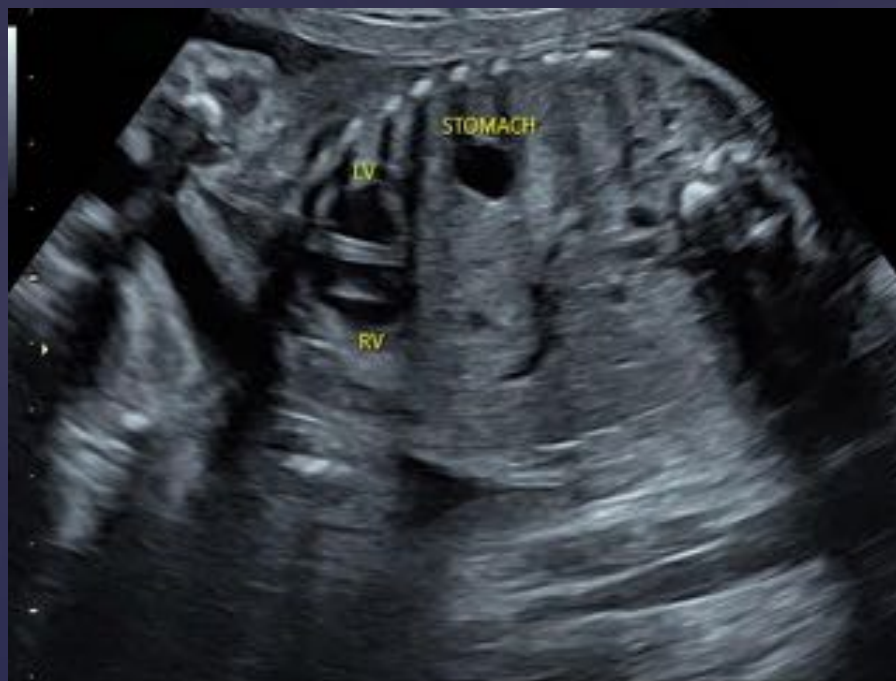

LV = left ventricle
RV = right ventricle

Second Trimester Superior & Inferior Vena Cava



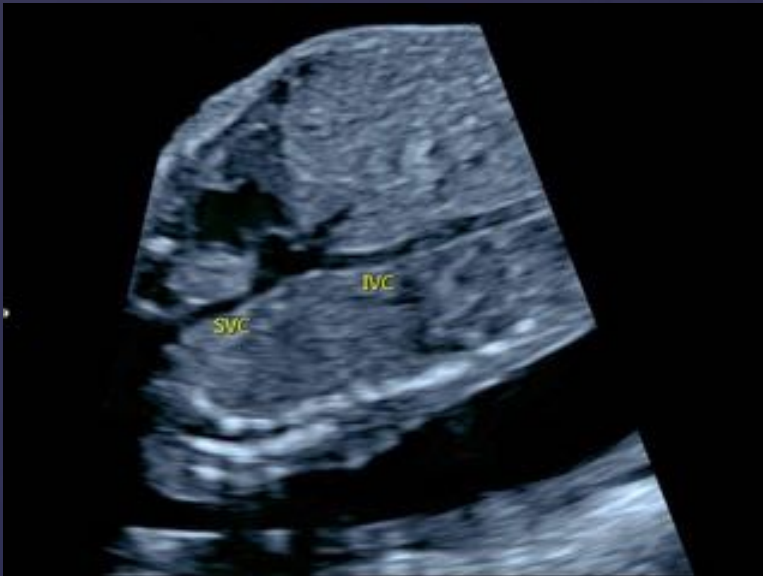

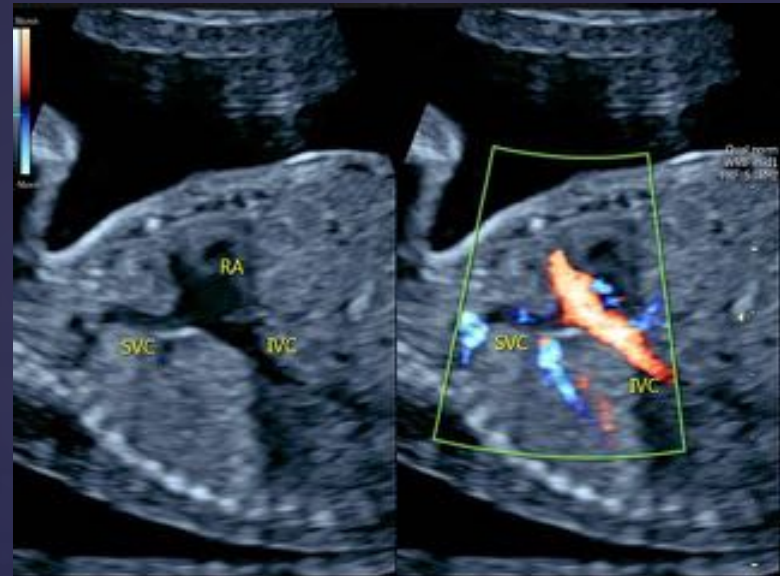

IVC = inferior vena cava
RA = right atrium
SVC = superior vena cava

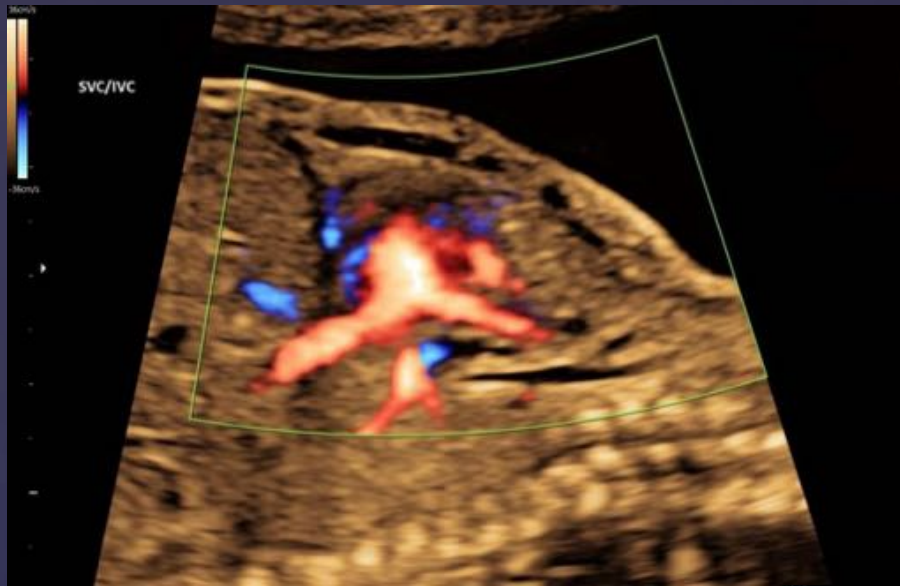

Second Trimester *Color Doppler*

IVC = inferior vena cava
SVC = superior vena cava



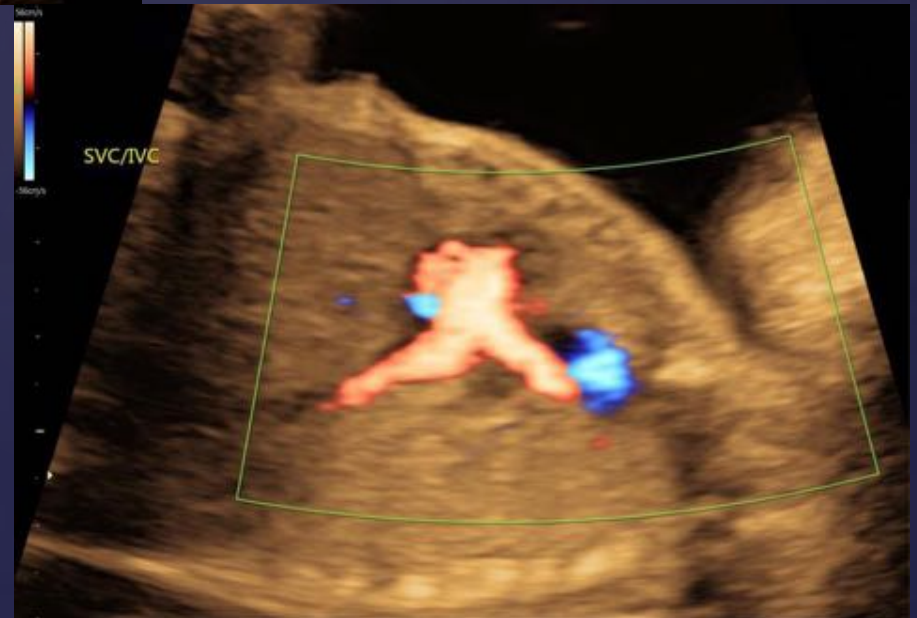

Third Trimester Pulmonary Veins



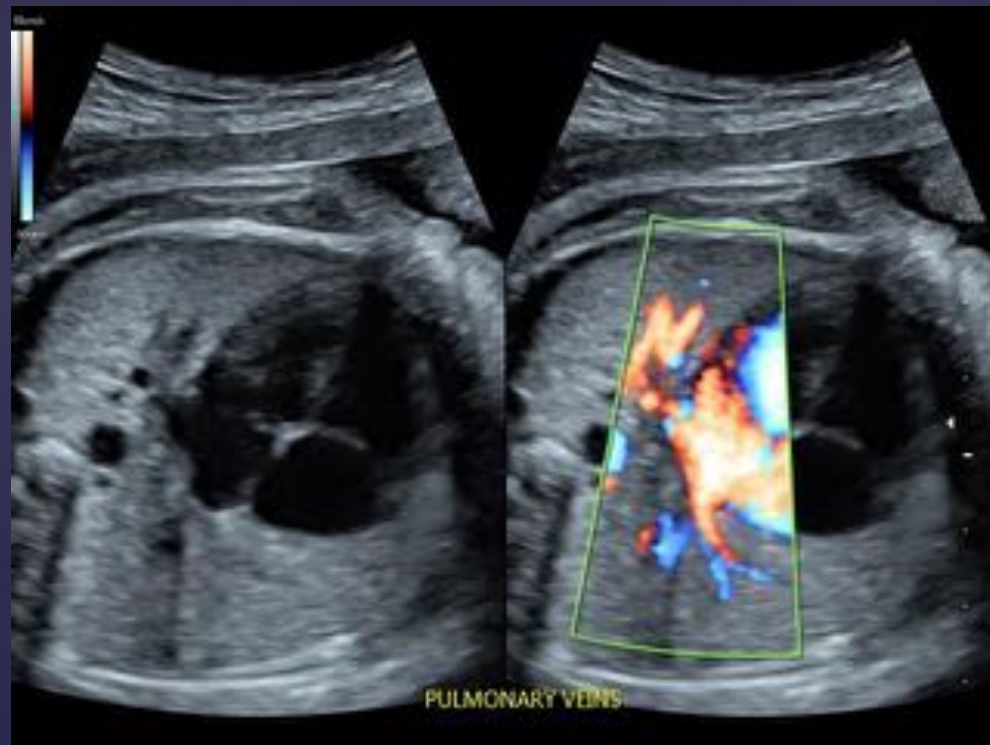

Second Trimester Foramen Ovale



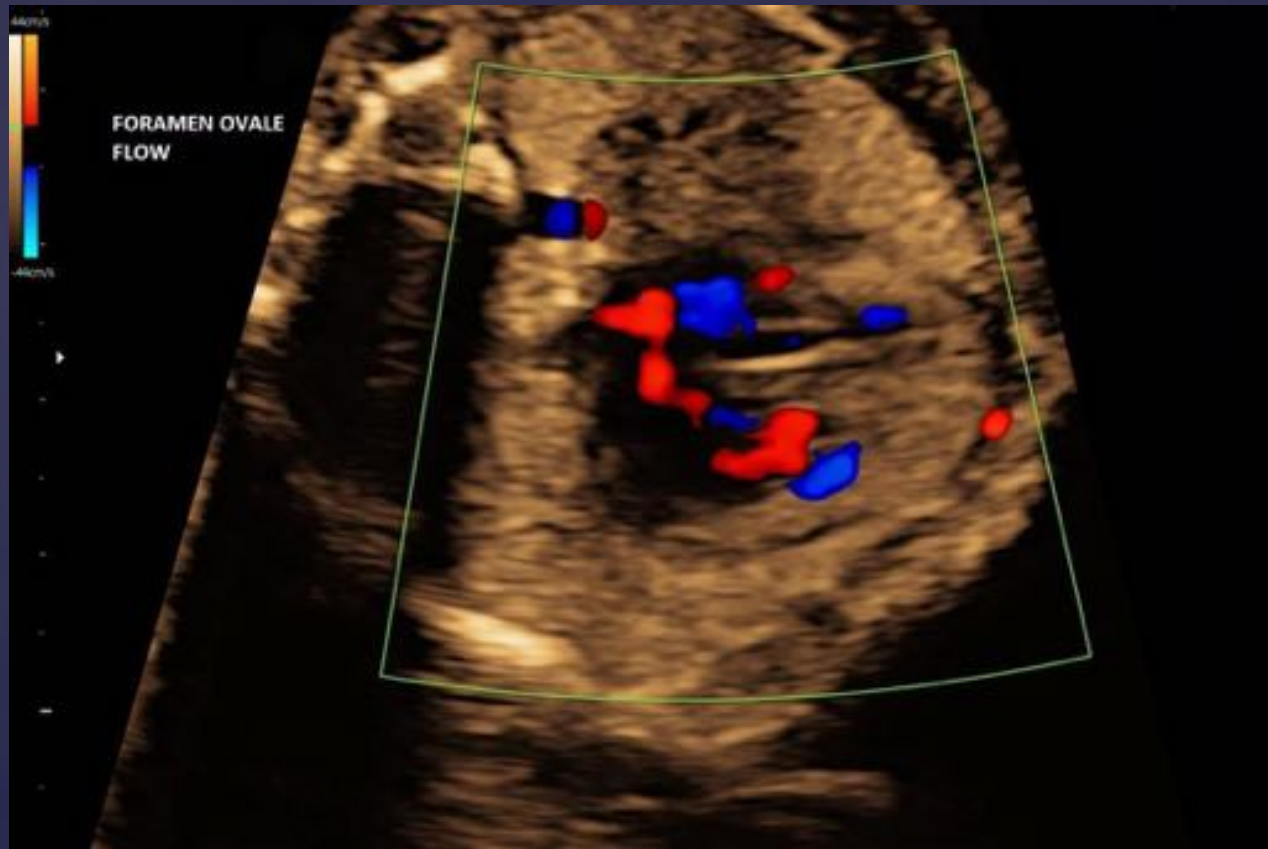

Second Trimester Foramen Ovale



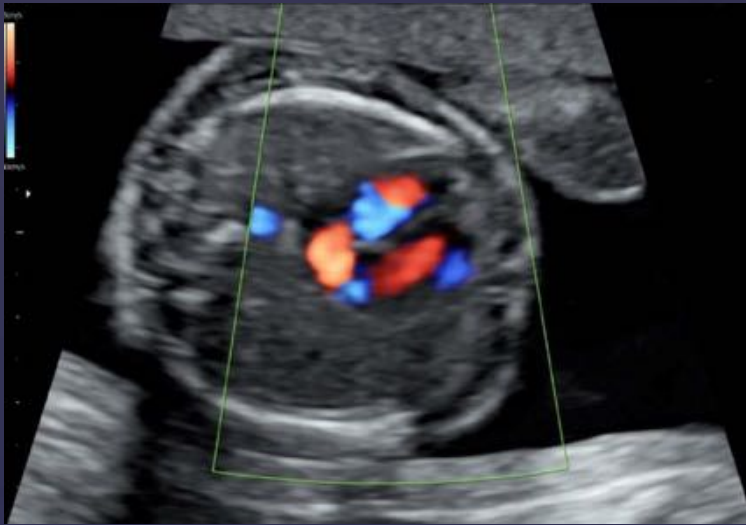

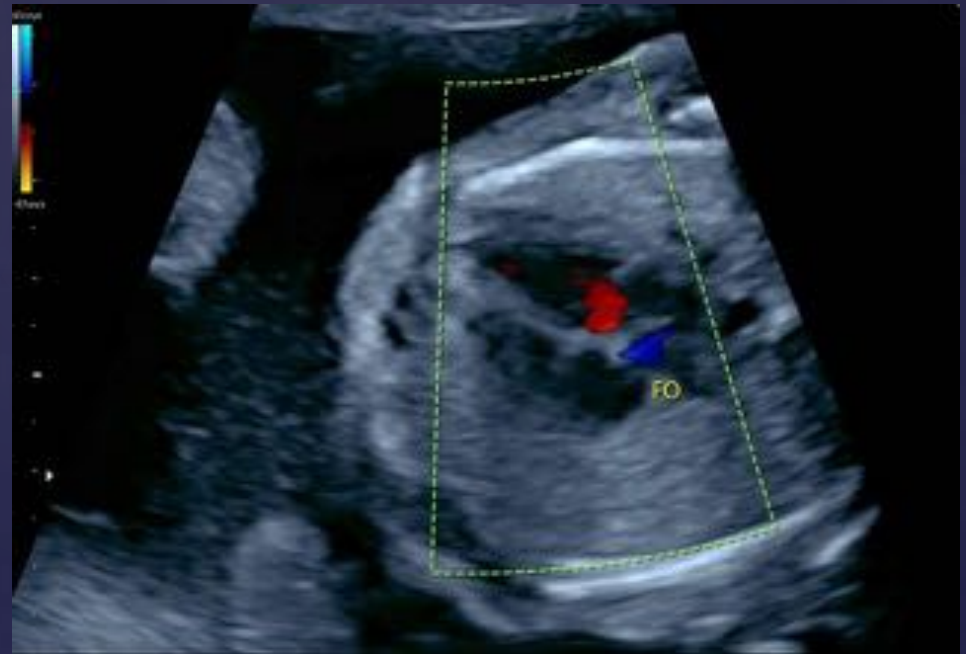

Second Trimester
Atrioventricular Valves: *Color Doppler*



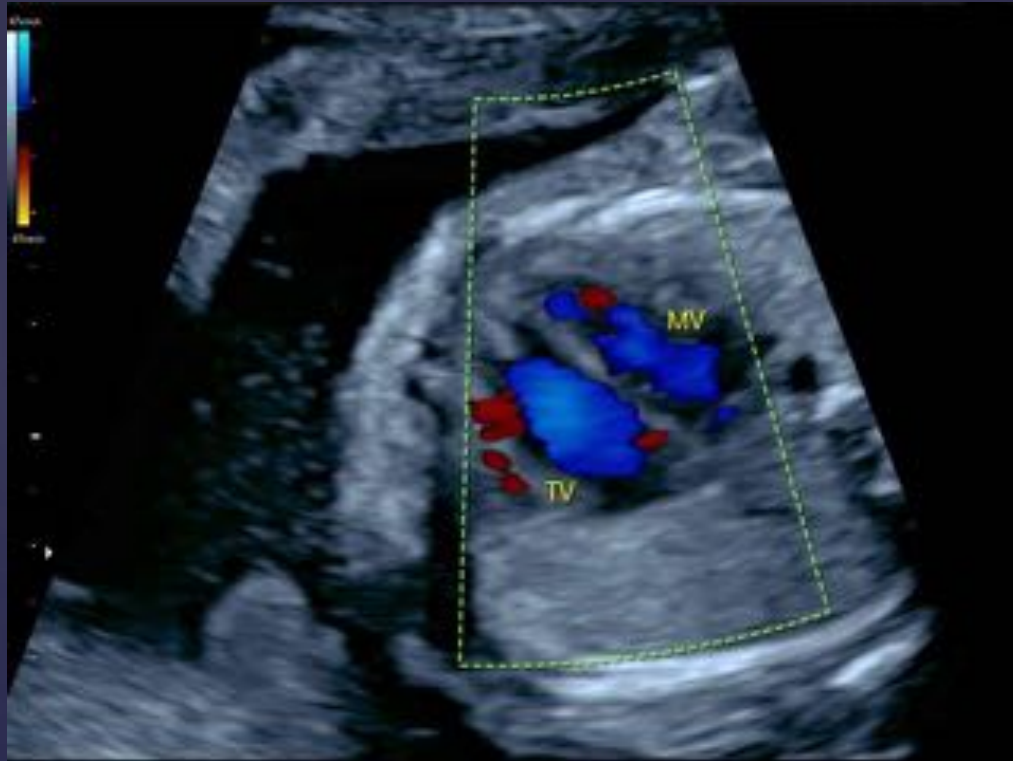

MV = mitral valve
TV = tricuspid valve

Second Trimester Interventricular Septum



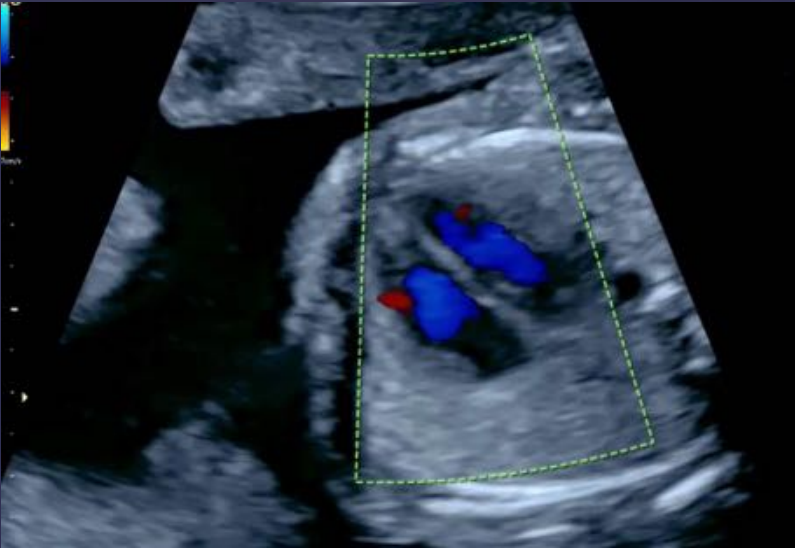

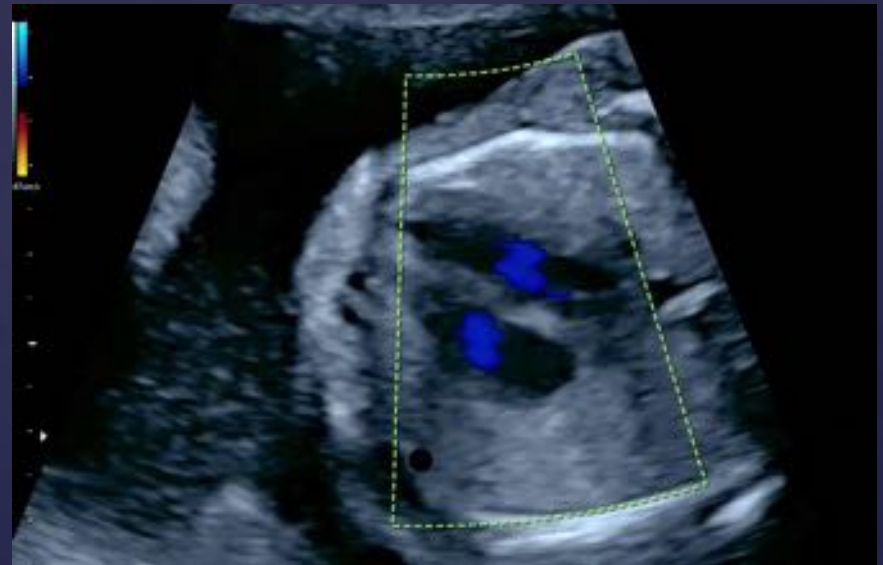

Second Trimester Semilunar Valves: *Color Doppler*



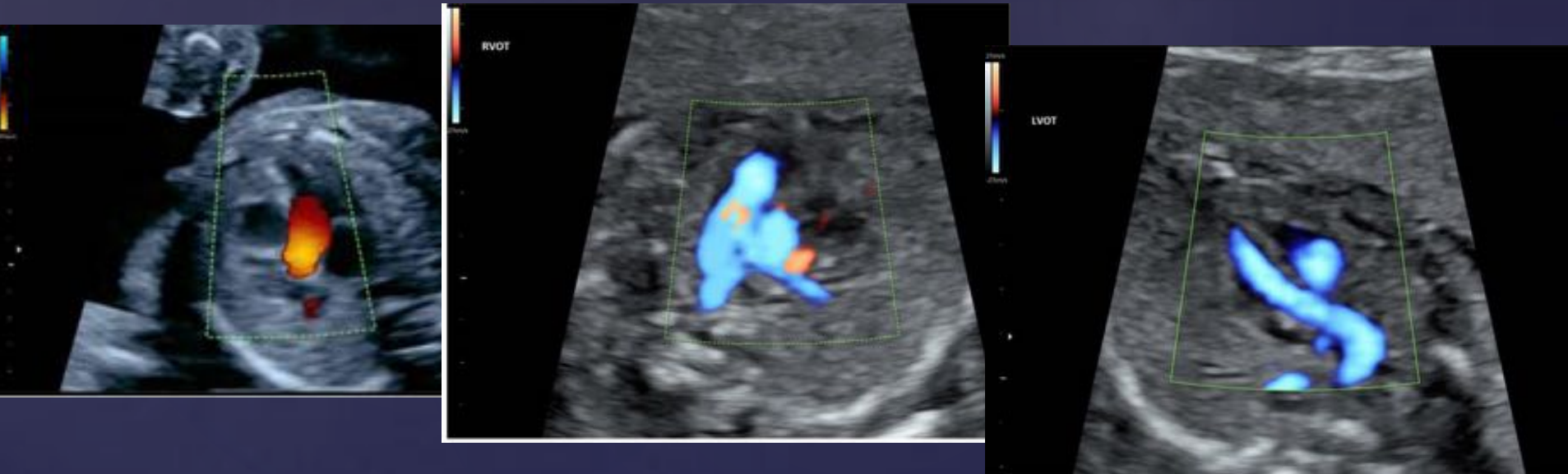

LVOT = left ventricular outflow tract
RVOT = right ventricular outflow tract

Second Trimester

Branching of the Pulmonary Arteries



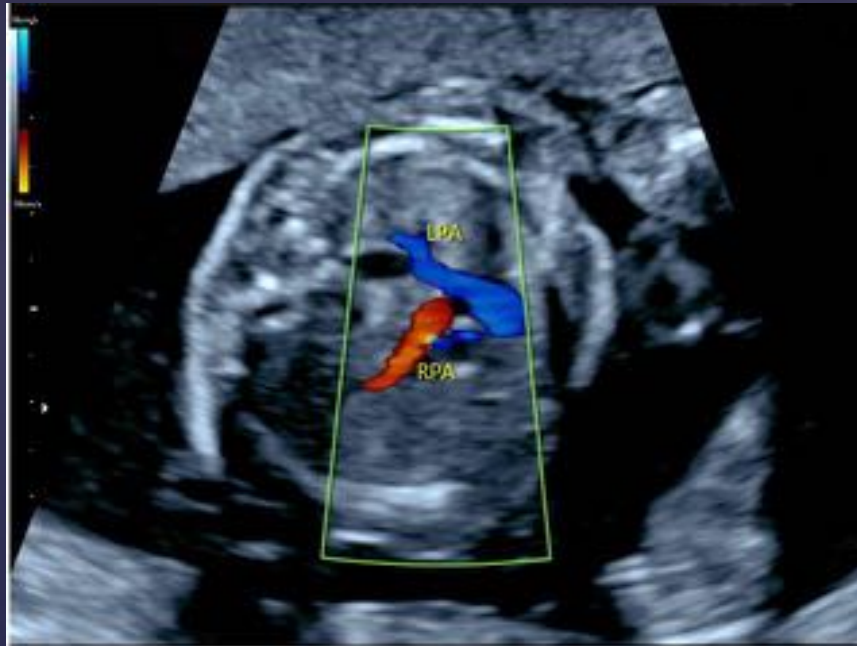

LPA = left pulmonary artery
RPA = right pulmonary artery

Second Trimester Ductal Arch



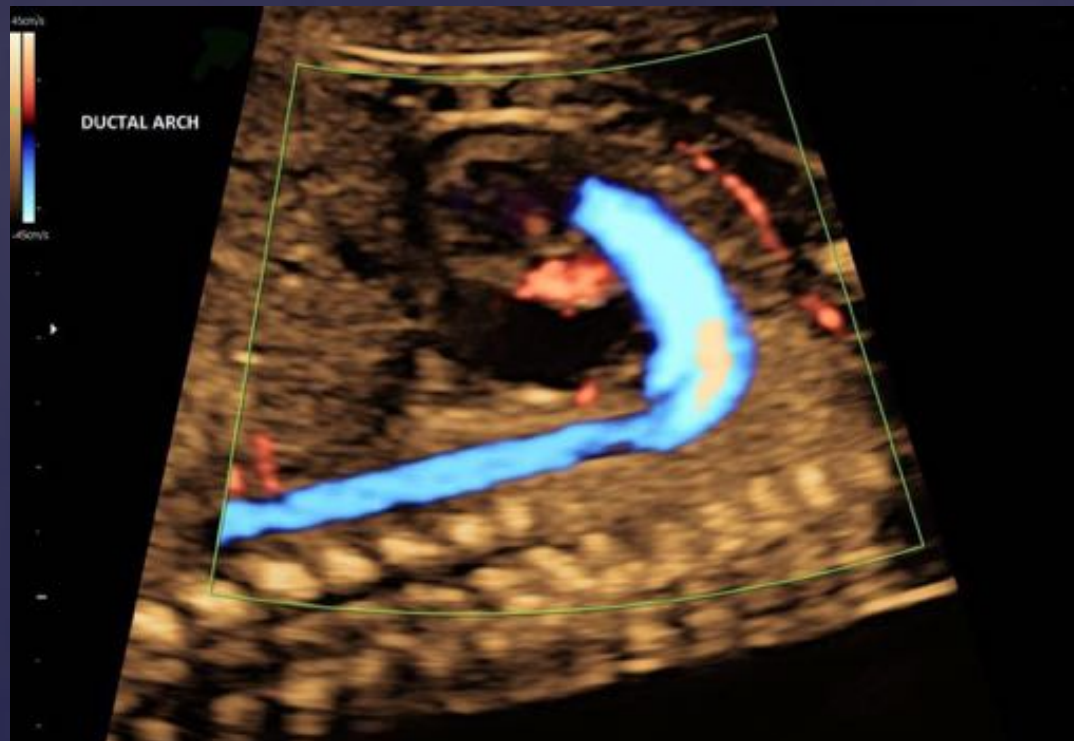

Second Trimester Aortic Arch



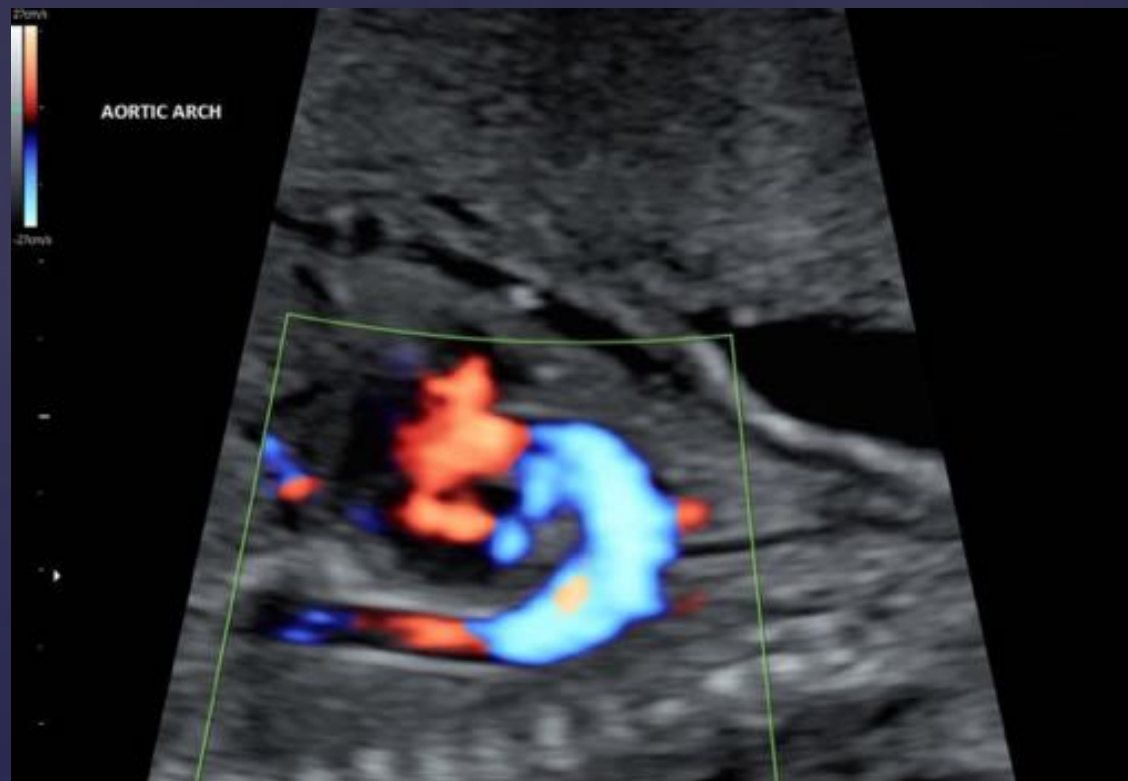

23week gestation
Atrioventricular valves: *Pulsed Doppler*



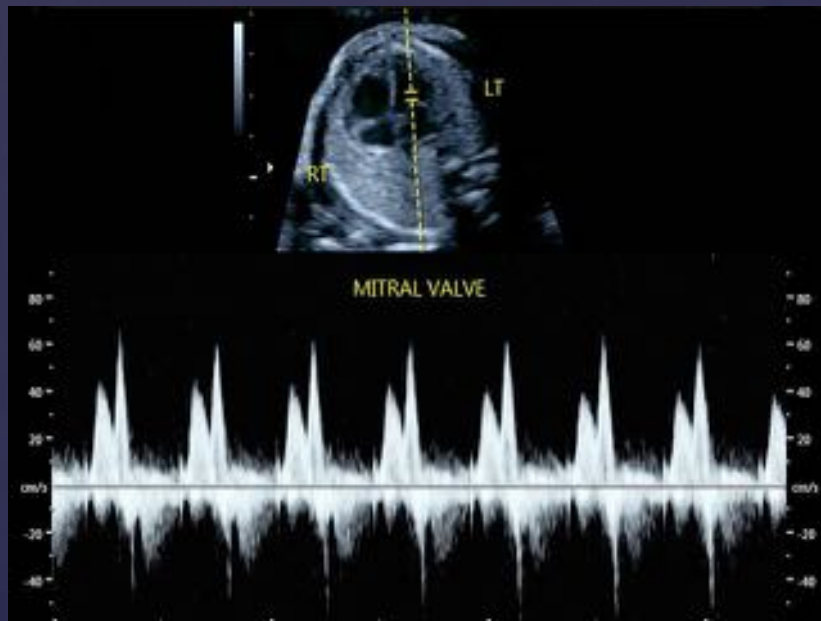

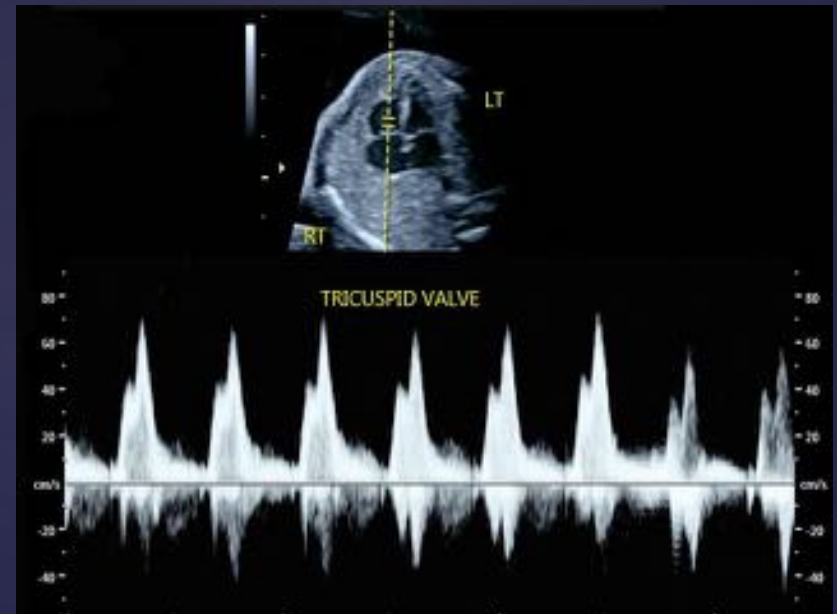

Second Trimester Pulmonary Valve: *Pulsed Doppler*



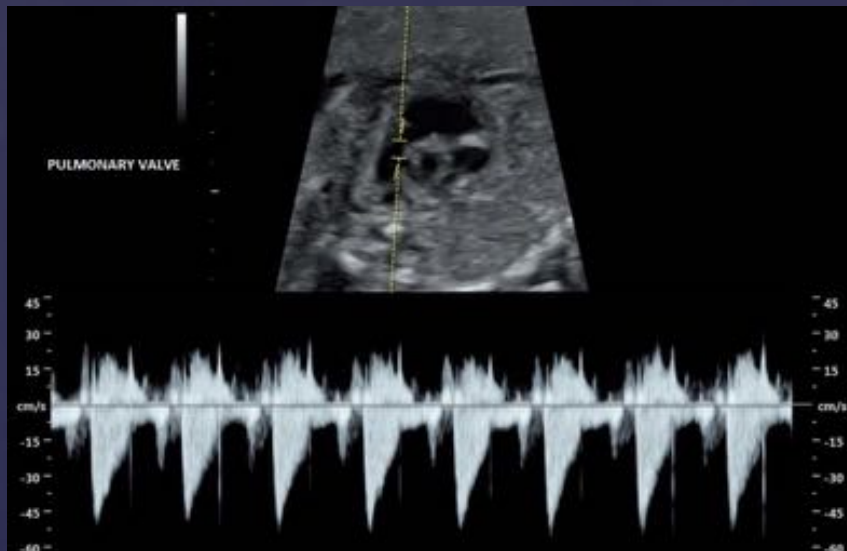

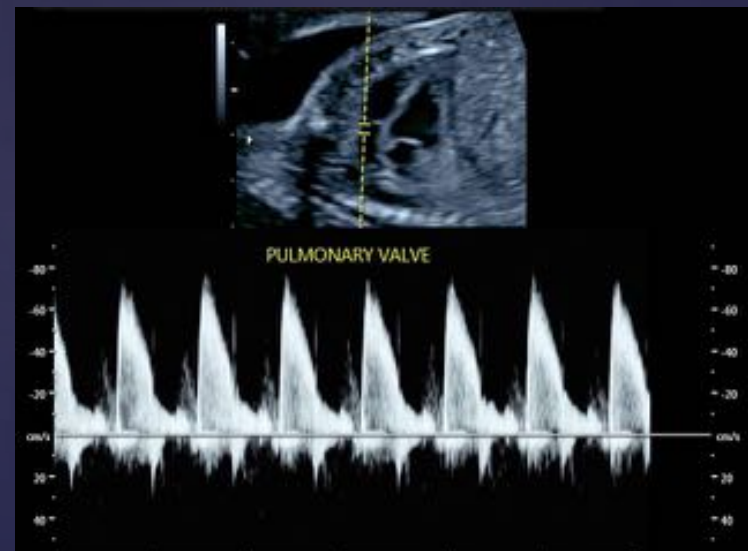

Second Trimester
Aortic Valve: *Pulsed Doppler*



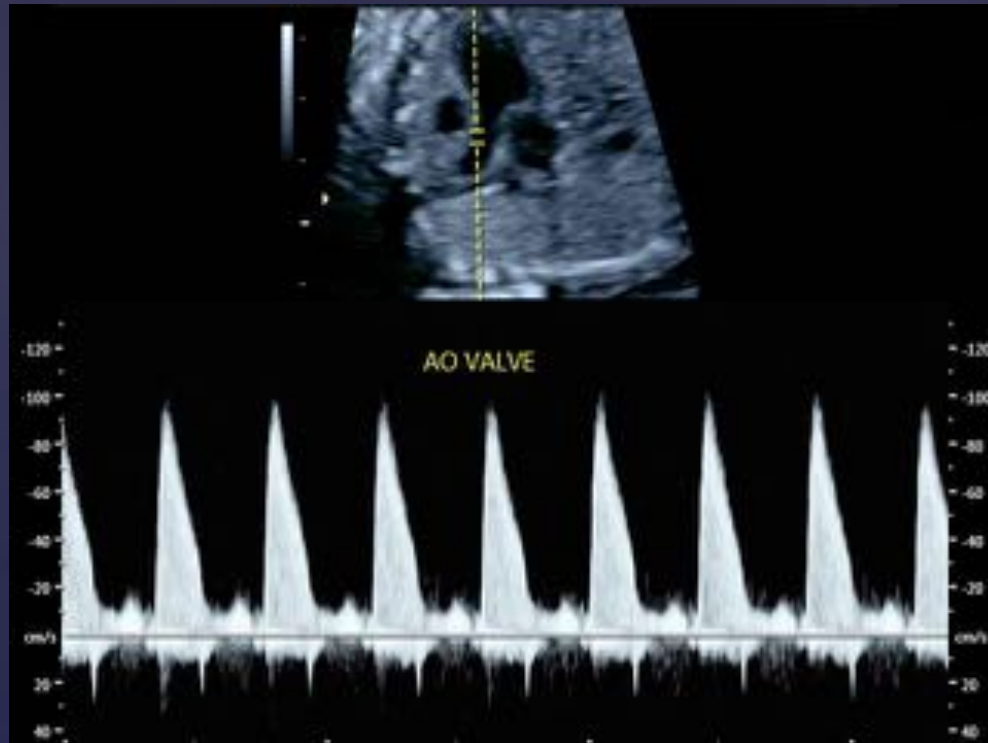

Second Trimester
Ductus Venosus: *Pulsed Doppler*



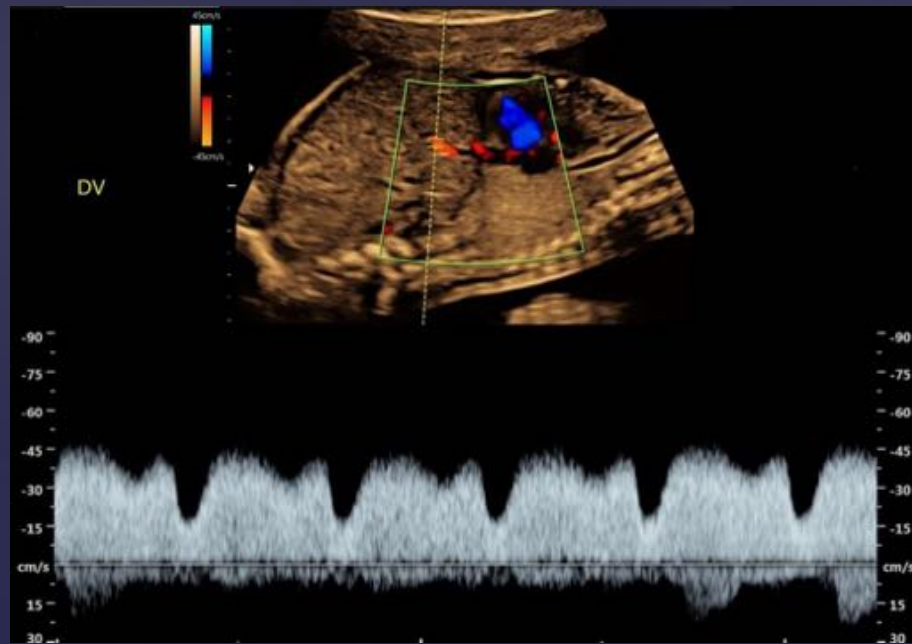

Second Trimester
Aortic Annulus
Measurement in Systole



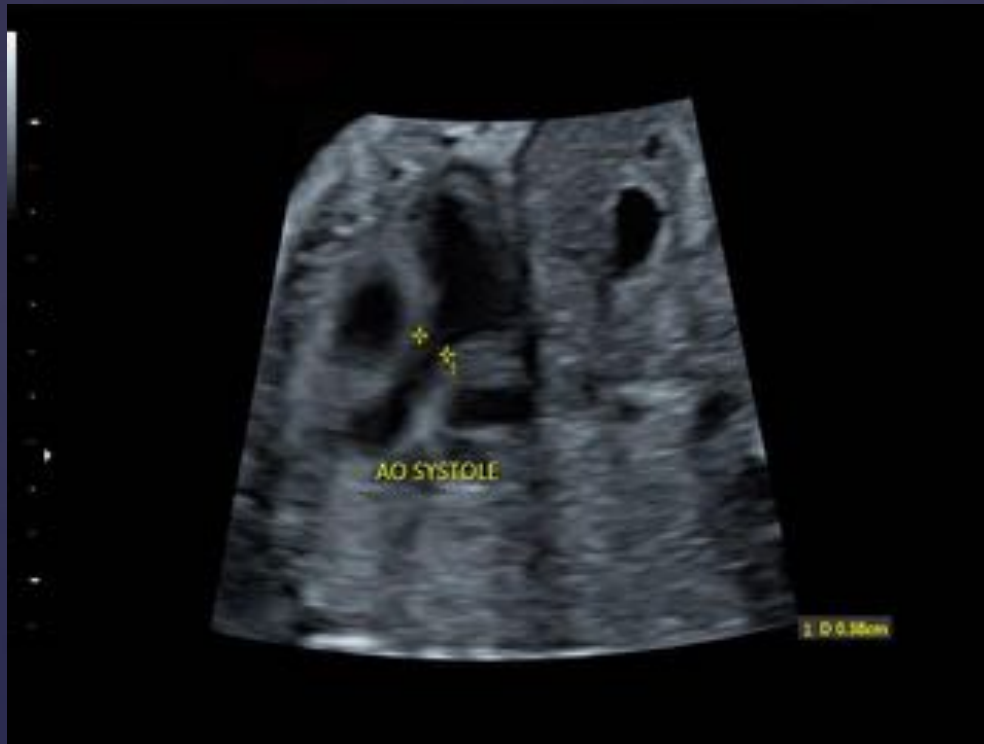

AO = aorta

Second Trimester
Pulmonary Artery
Measurement in Systole



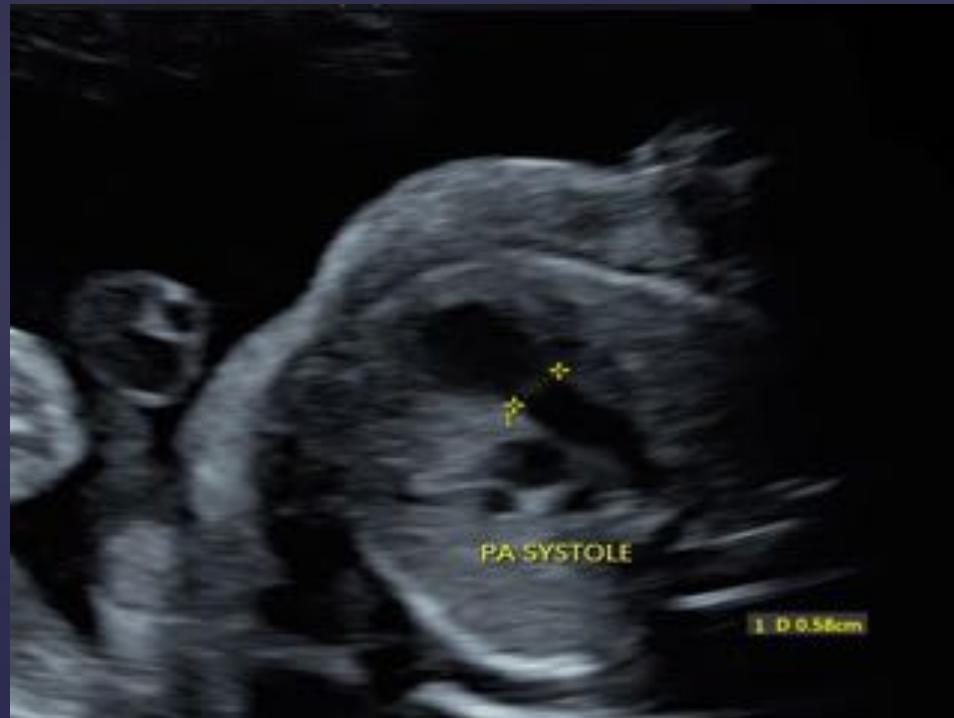

PA = pulmonary artery

Second Trimester
Atrioventricular Valve Annulus:
Measurement in Diastole



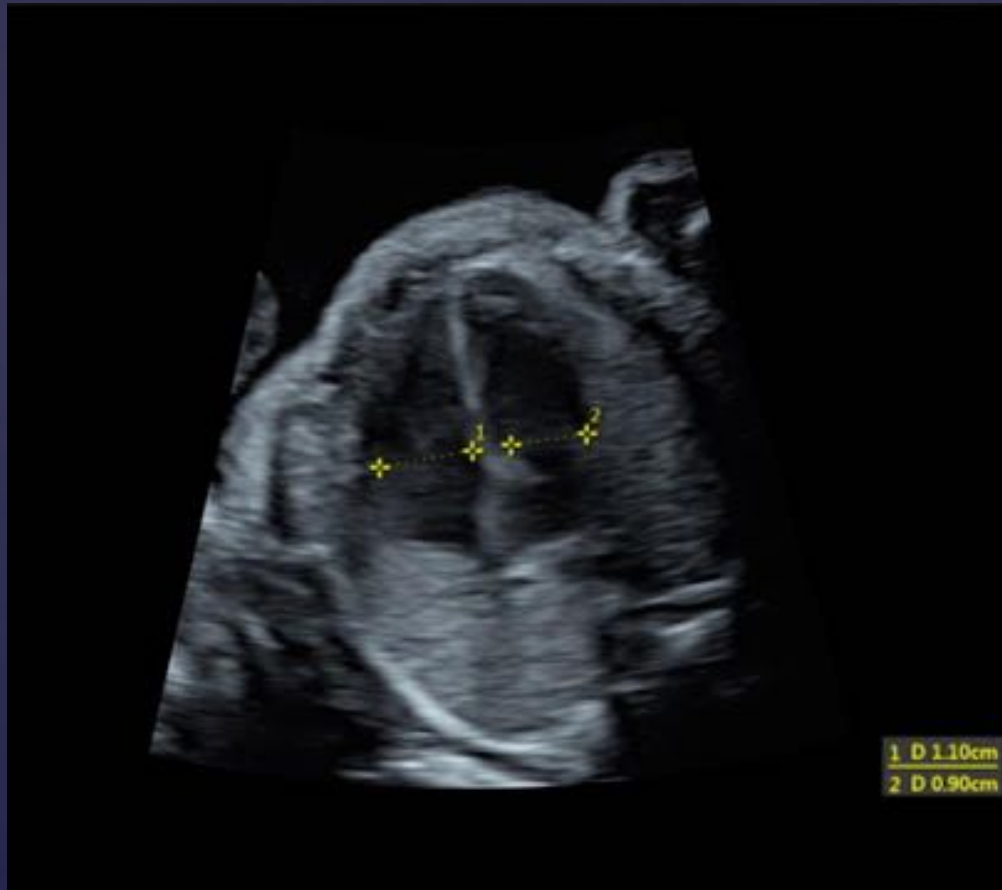

Second Trimester Ventricular Lengths



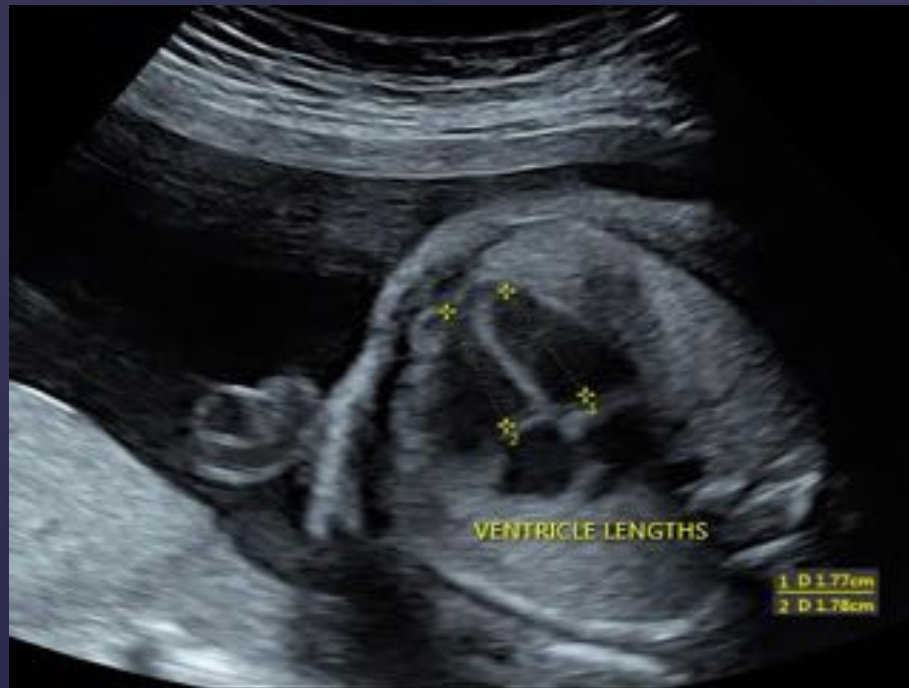

Second Trimester

Aortic Arch, Isthmus, Ductus Arteriosus *Diameter Measurements*



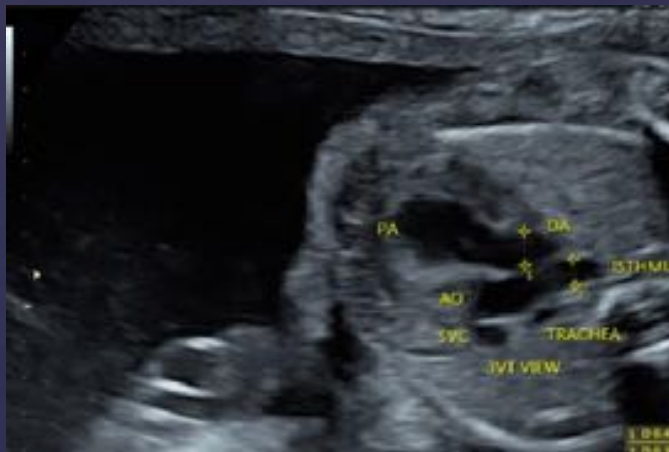

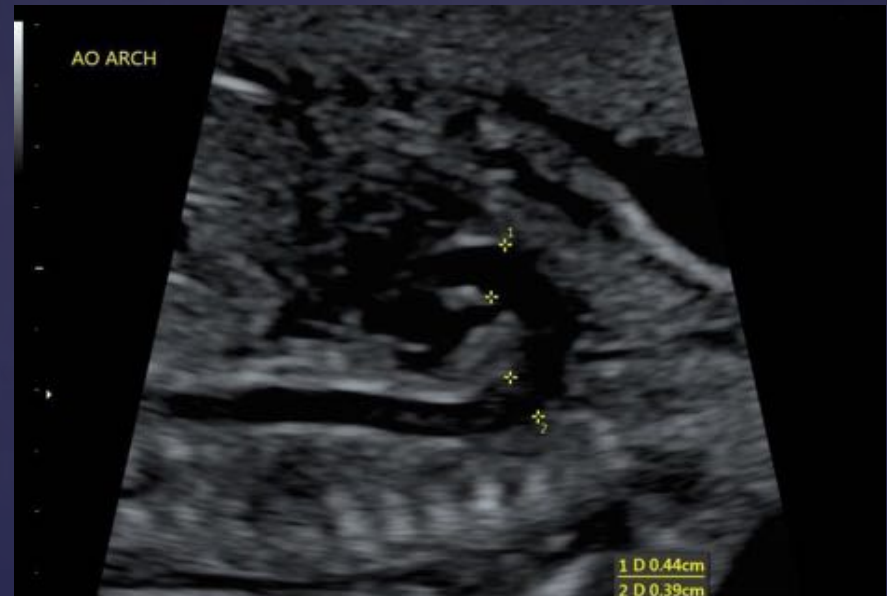

Second Trimester
Main Pulmonary Artery
Diameter Measurement



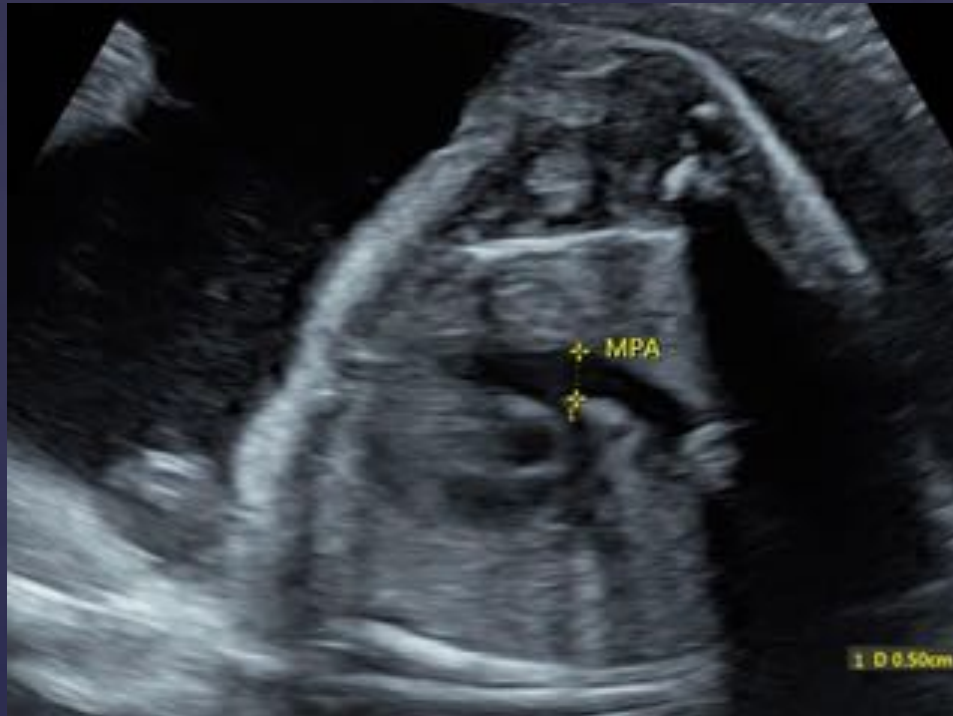

MPA = main pulmonary artery

Third Trimester Ventricular Diameters



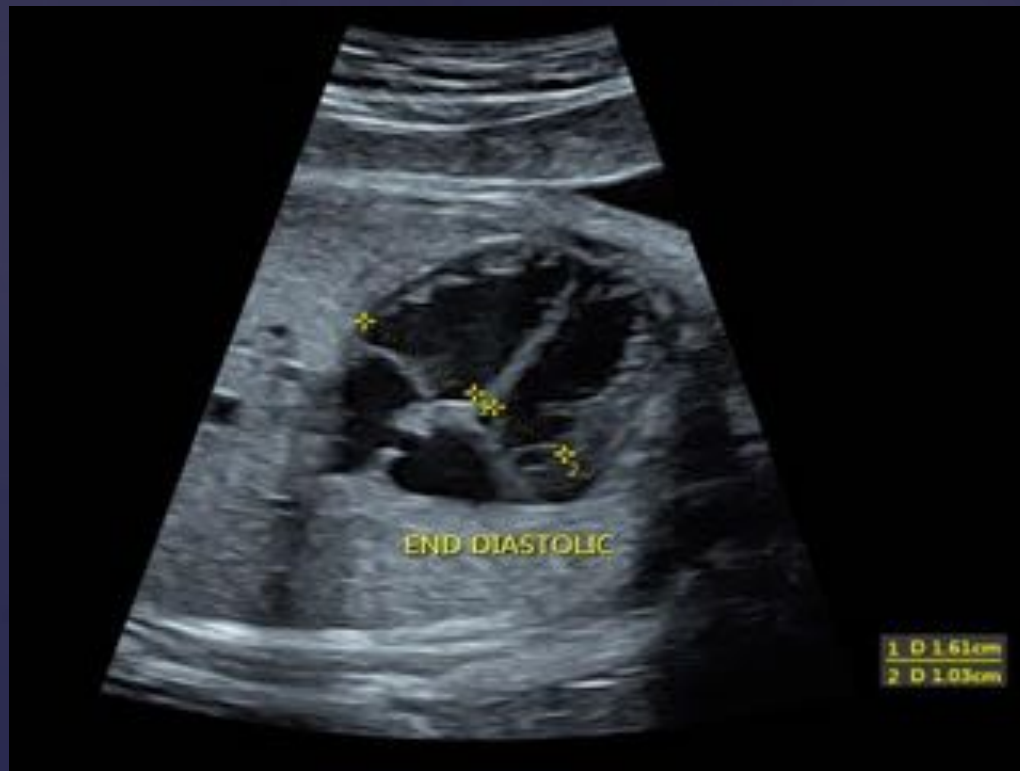

Second Trimester

Ventricular Free Wall Thickness



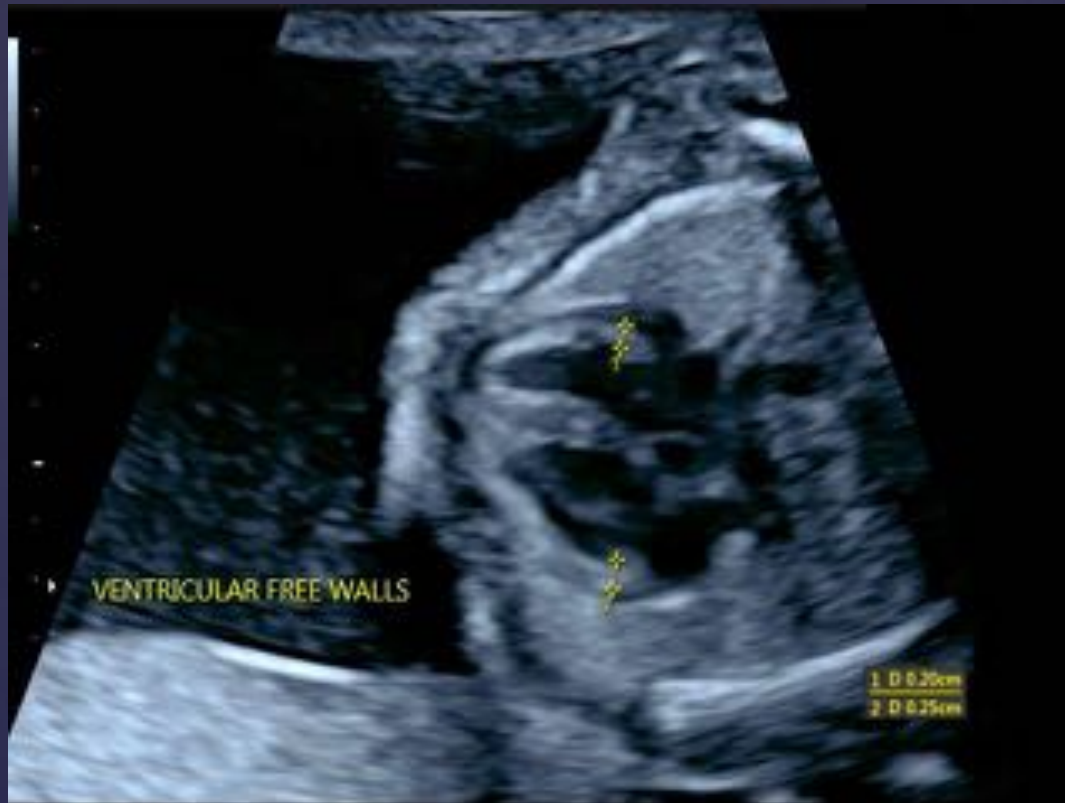

Second Trimester Interventricular Septum Thickness



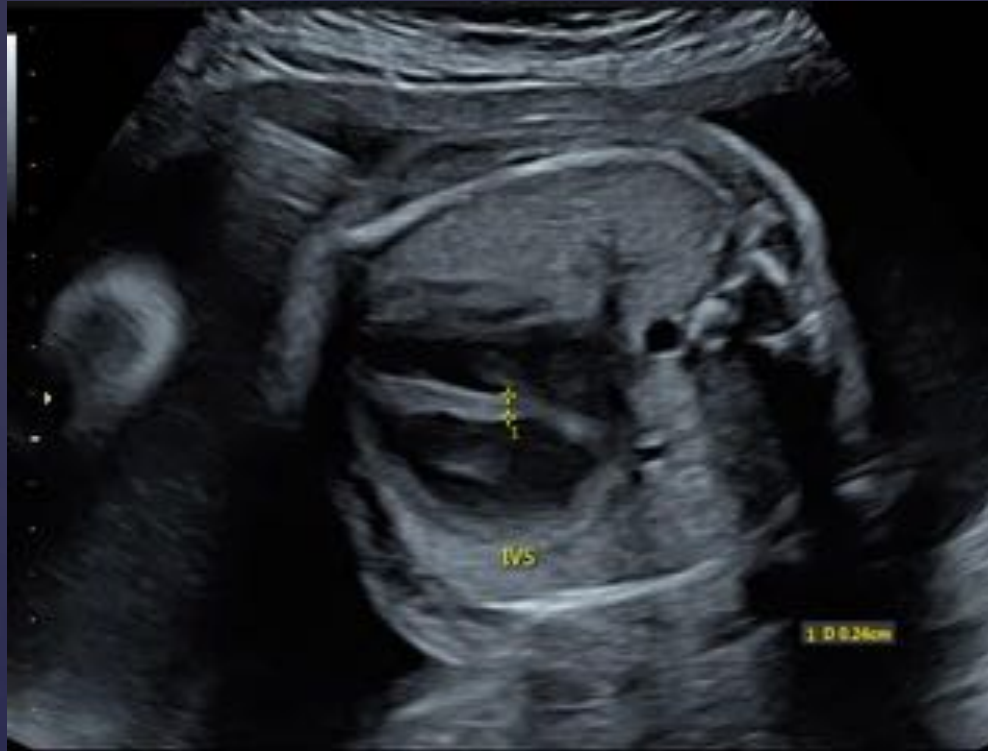

IVS = interventricular septum

Third Trimester Cardiothoracic Ratio



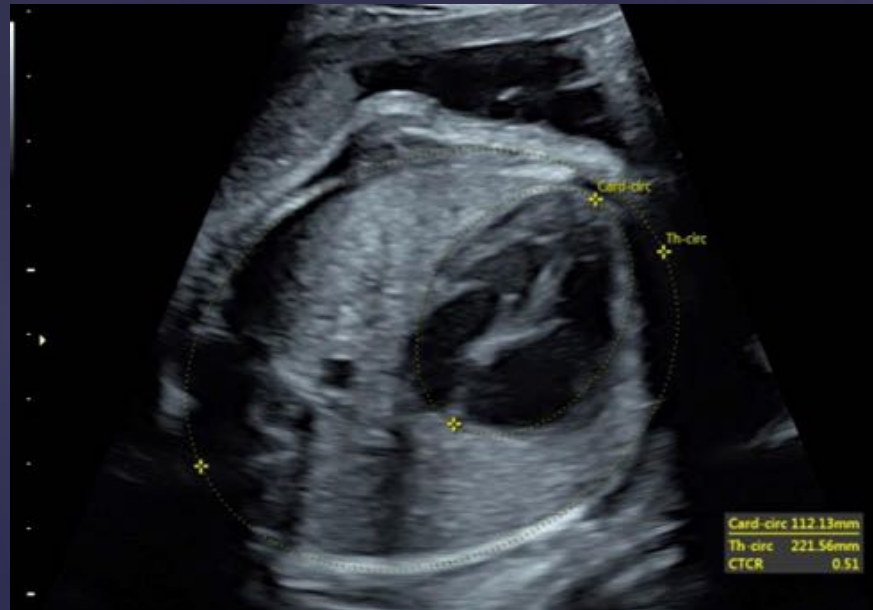

Card-circ = cardiac circumference

Th-circ = thoracic circumference

Third Trimester

Systolic Dimensions of the Ventricles



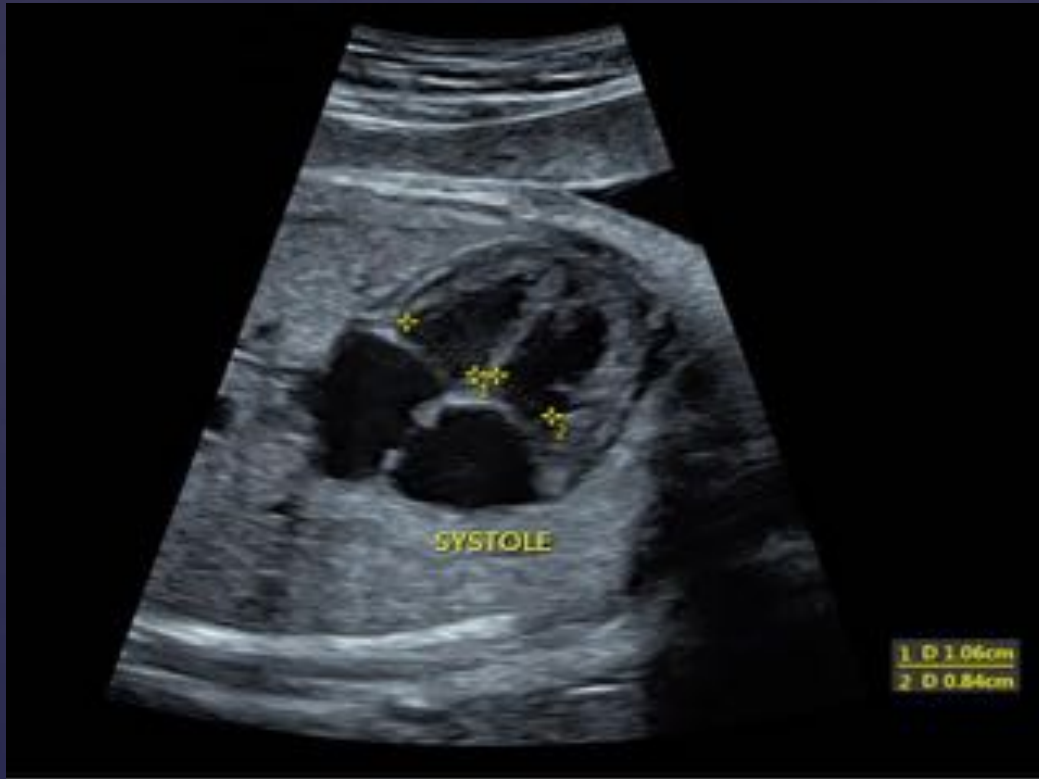

Second Trimester Transverse Dimensions of the Atria



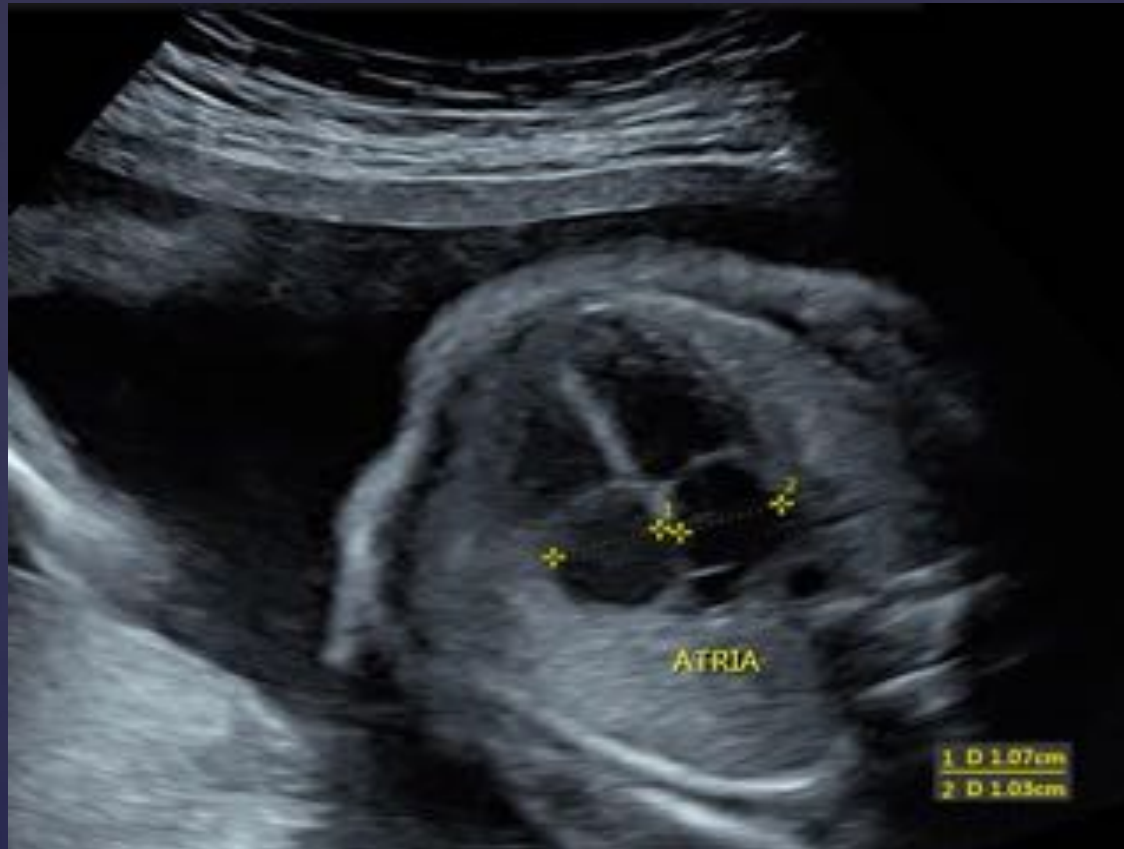

Third Trimester Foramen Ovale



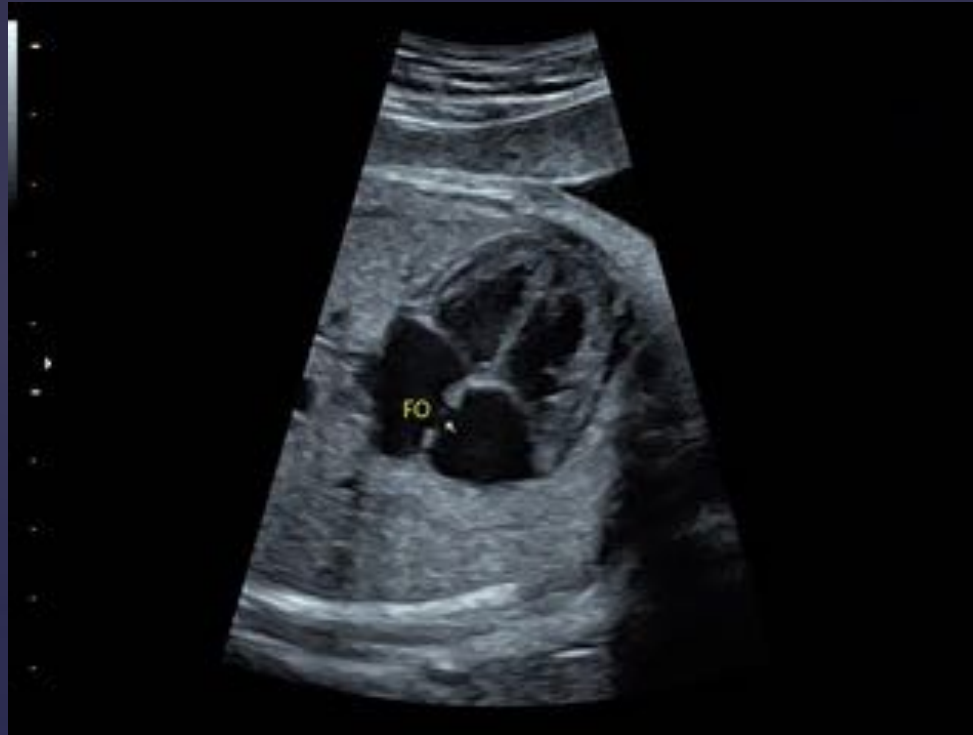

FO = foramen ovale

Third Trimester

Location for Measurement of Branch Pulmonary Arteries

