Detailed Anatomy Example Images

Fetal position cephalic, cervix, and placenta



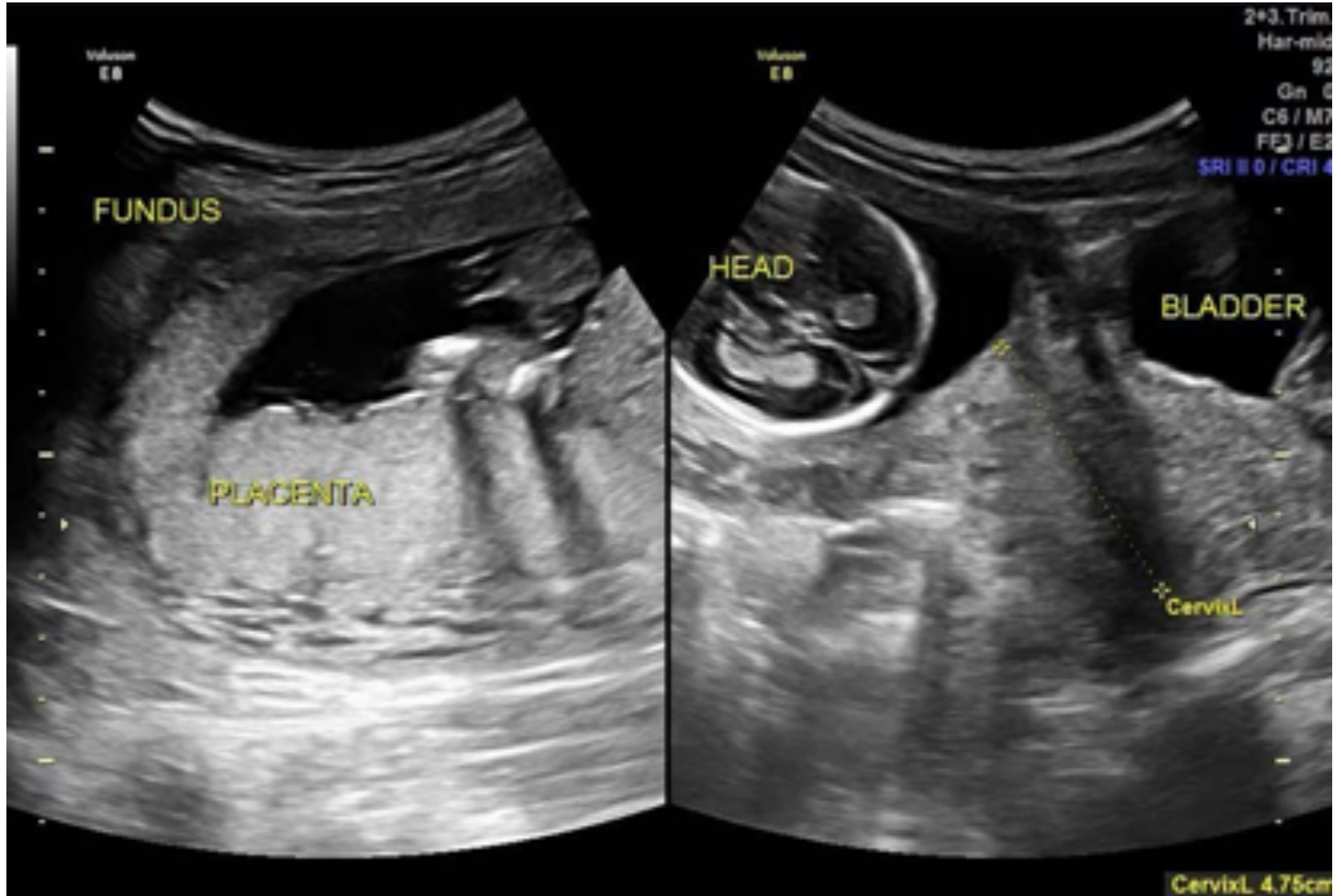

Fetal position breech, cervix



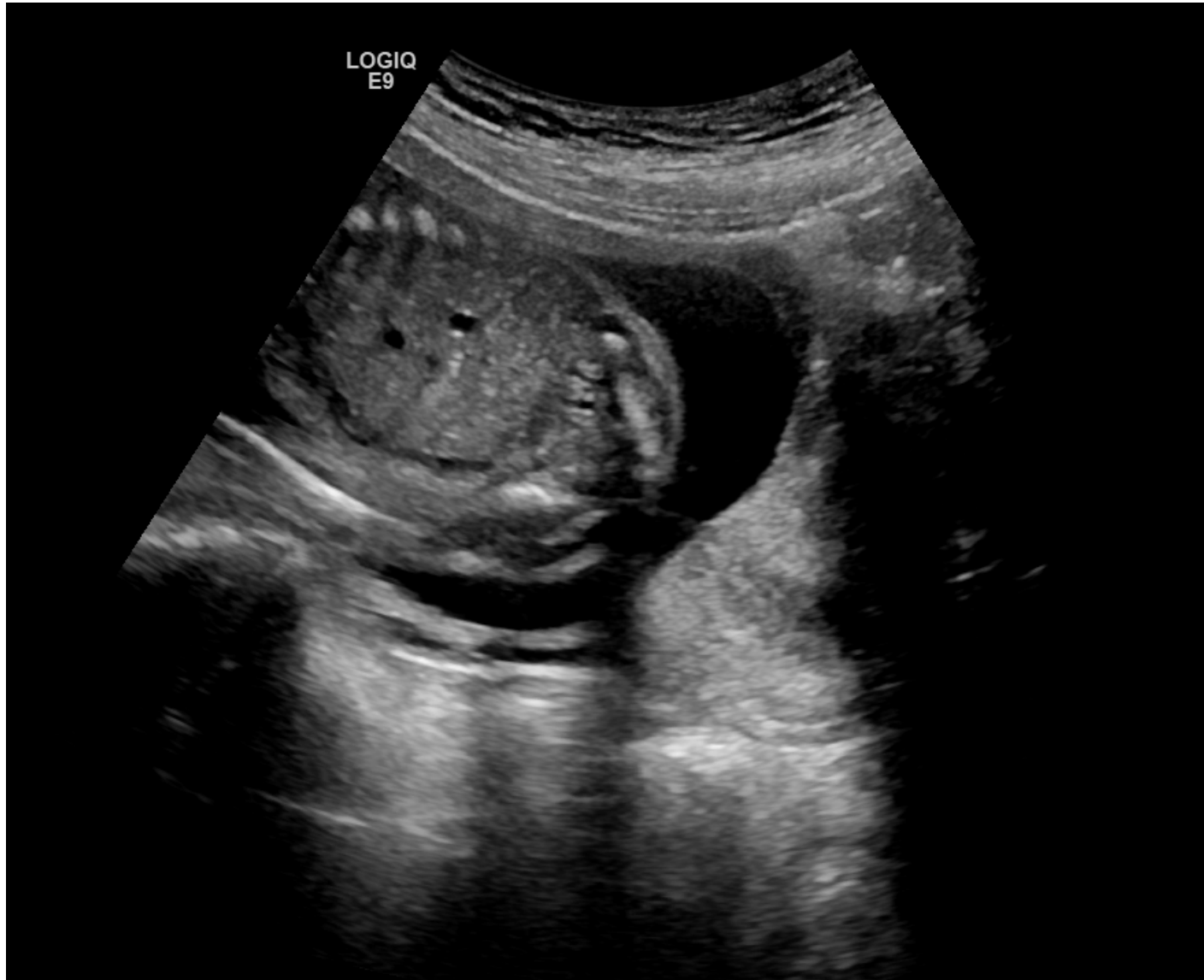

Situs breech



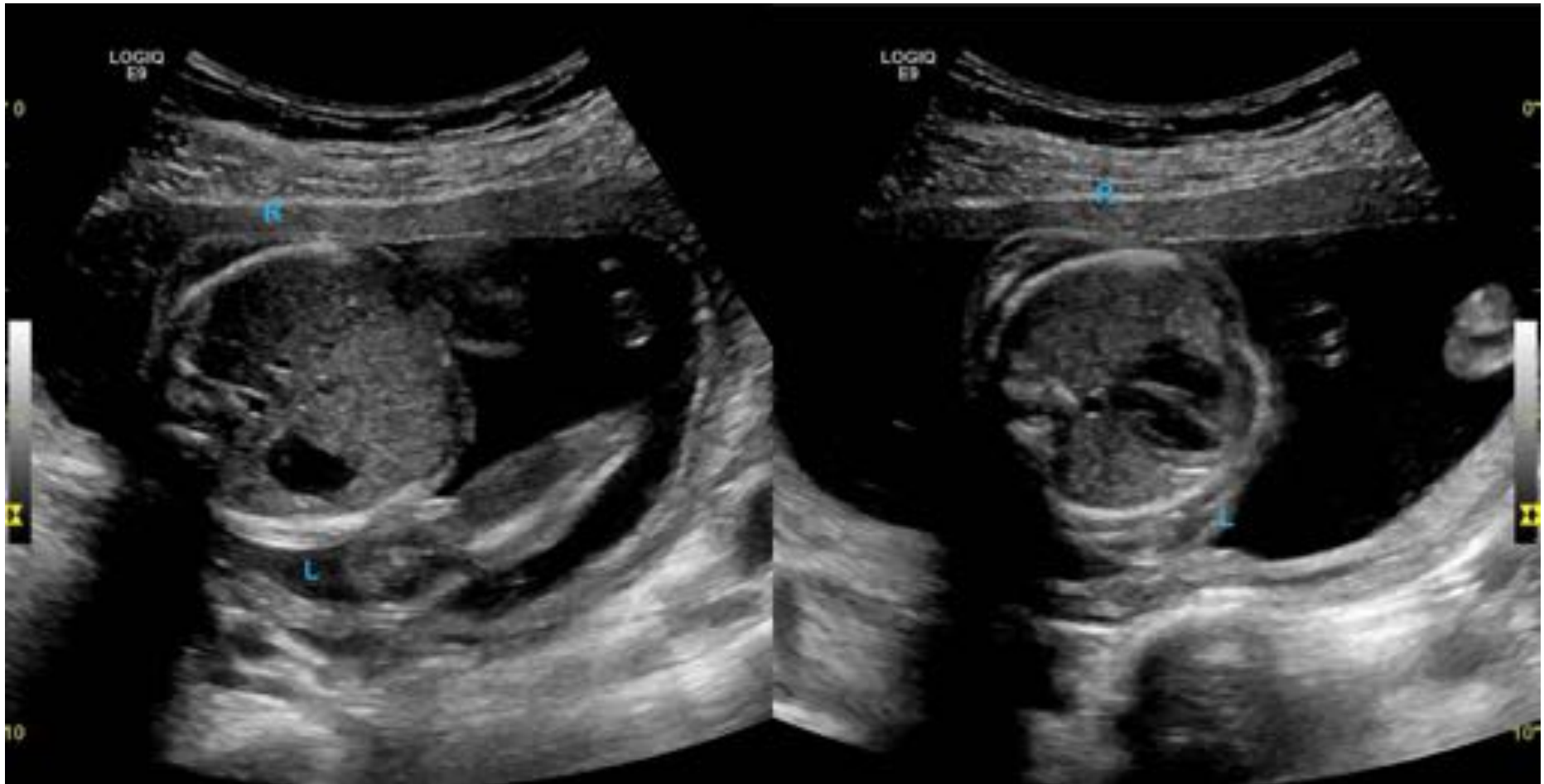

Placental cord insertion

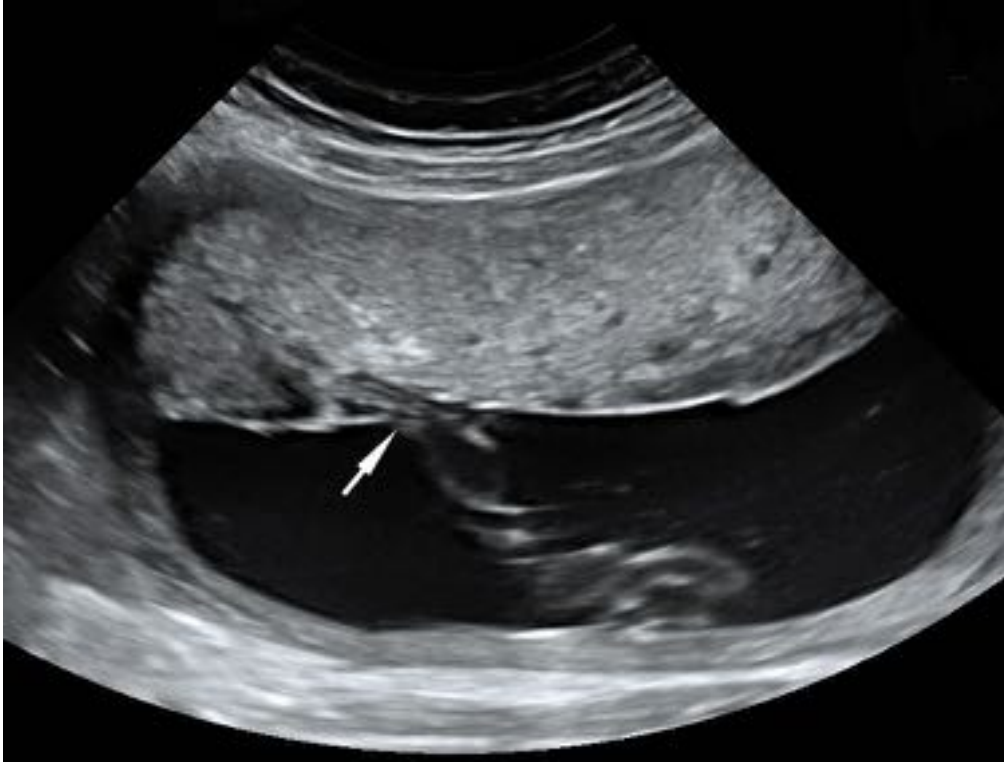

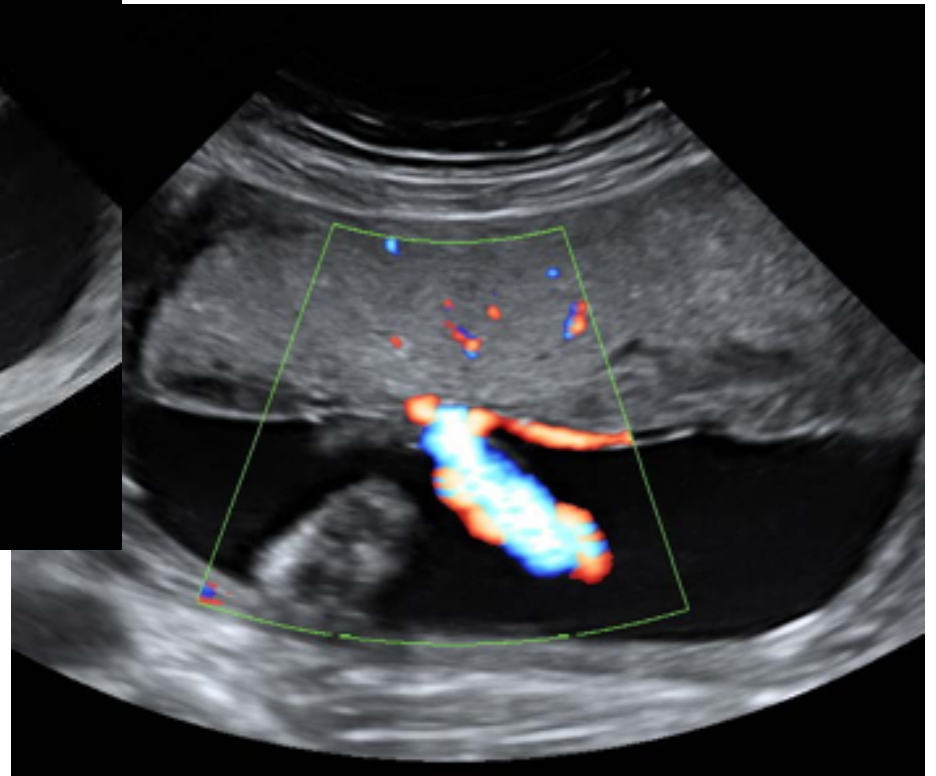

Placental cord insertion: Velamentous example



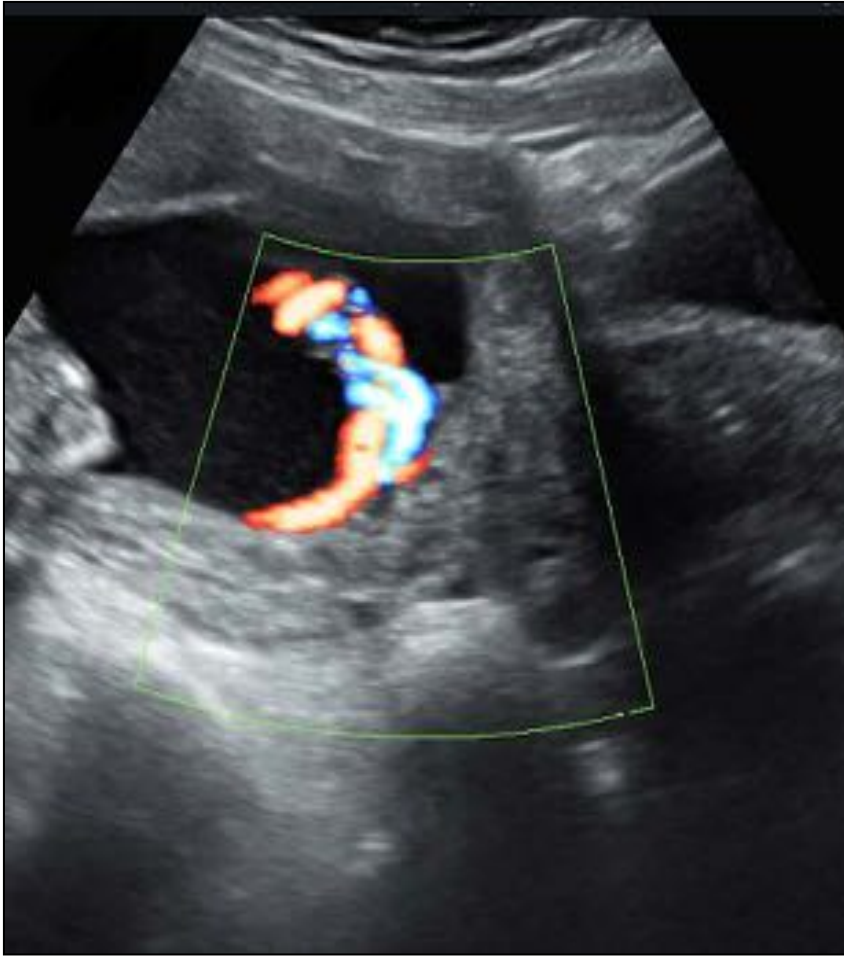

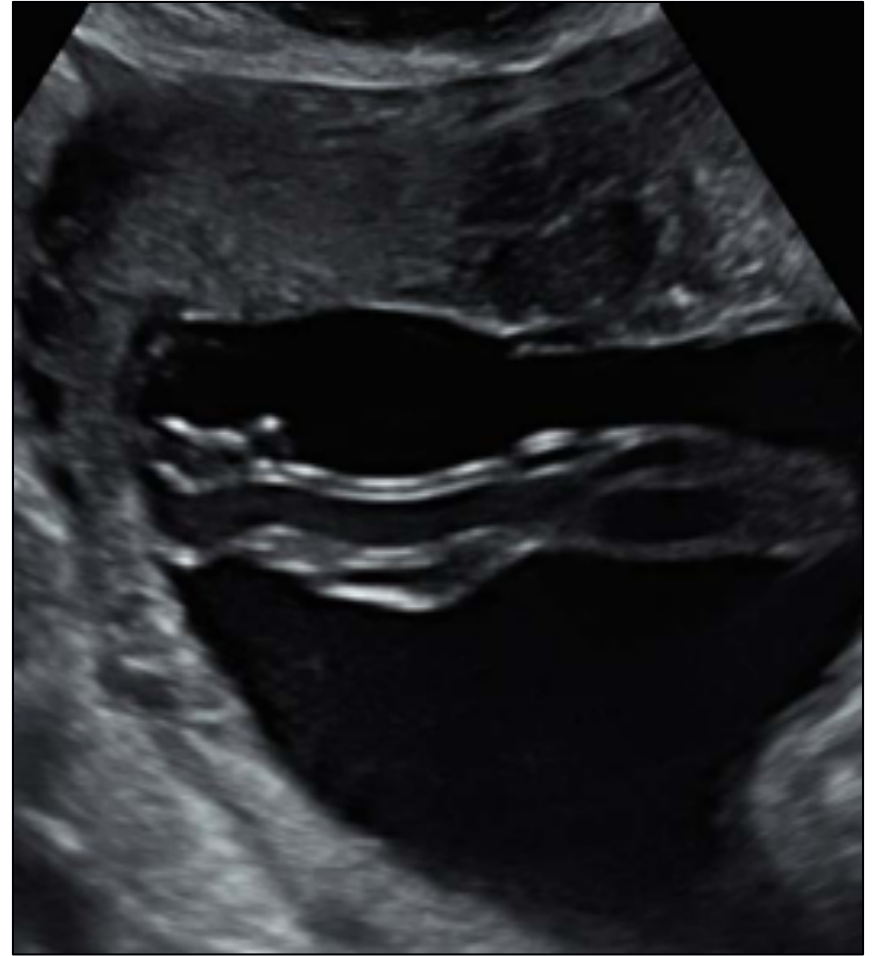

Right ovary

please note: measurements are not required



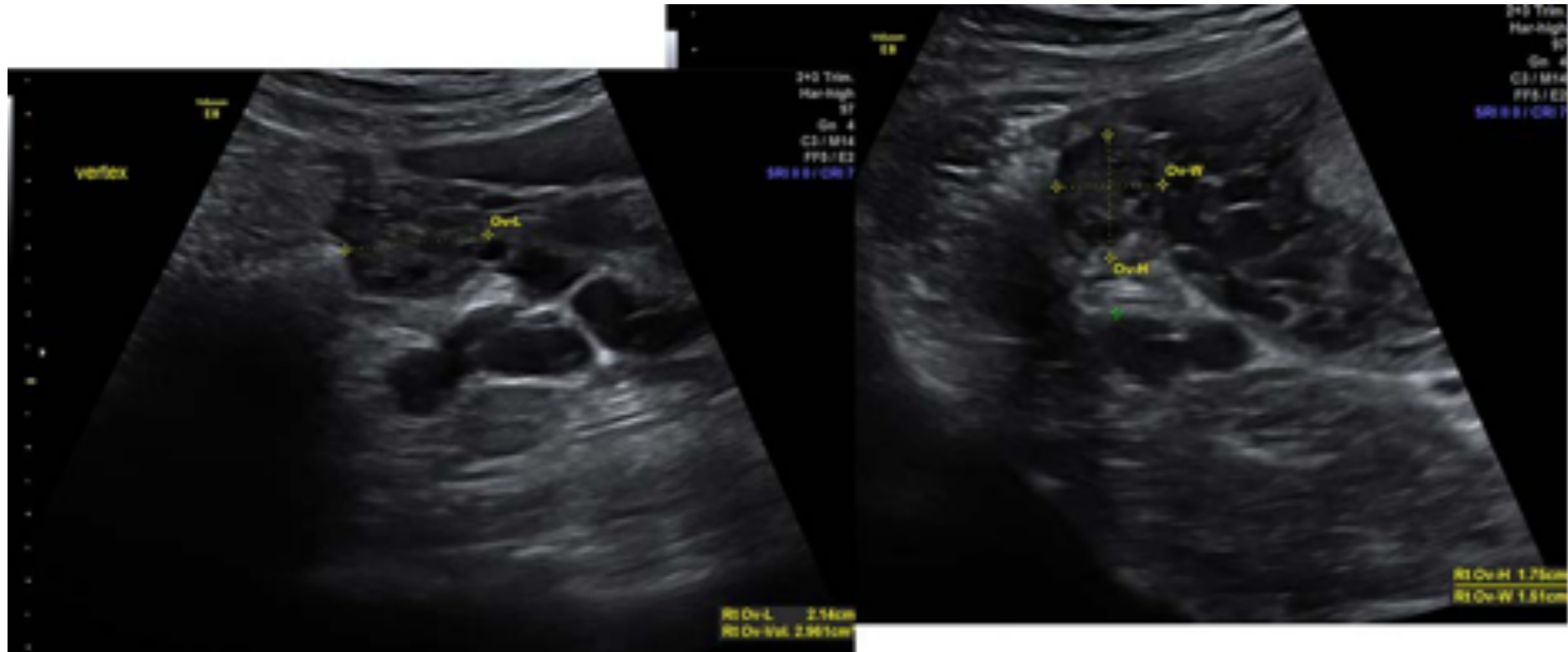

Left ovary

please note: measurements are not required



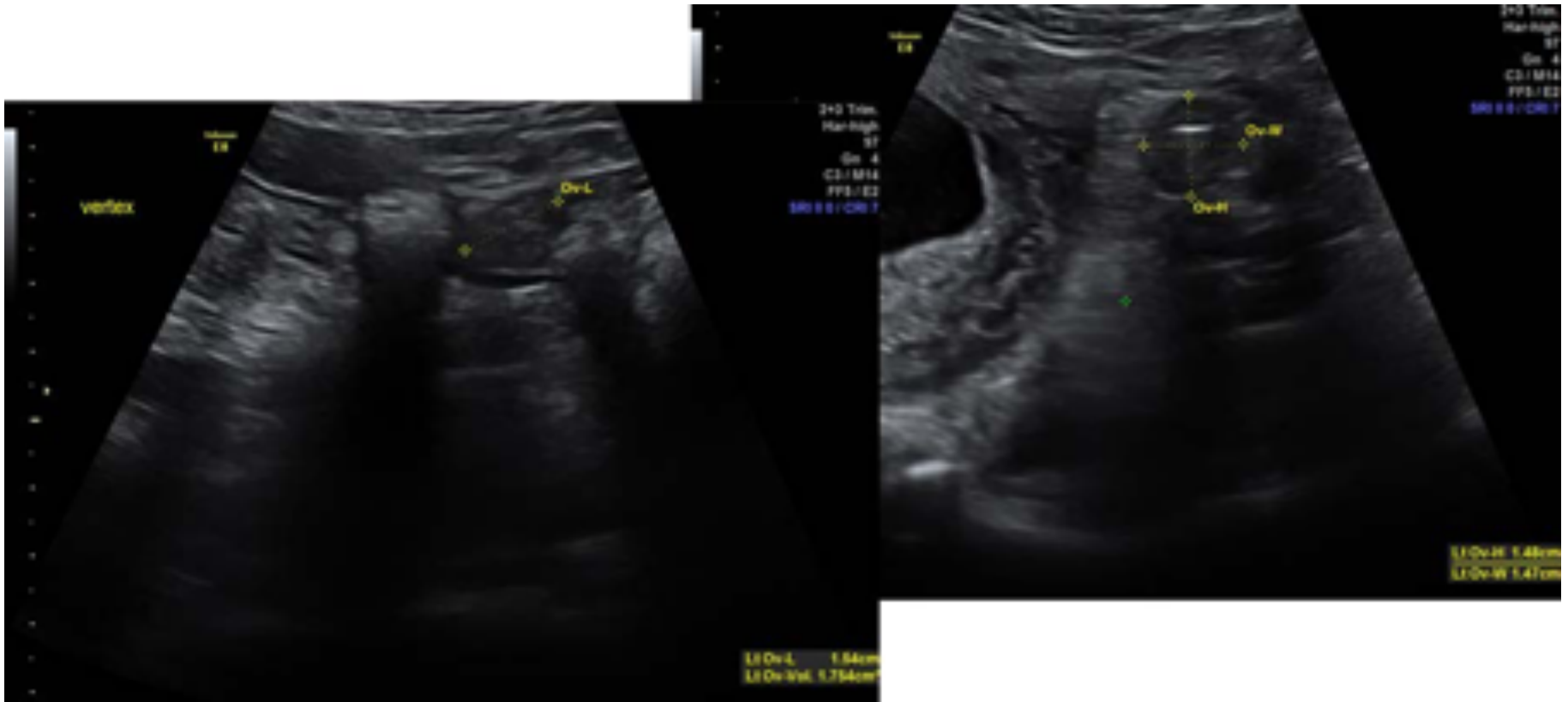

Upper uterus, posterior placenta, Example DVP of amniotic fluid – not required



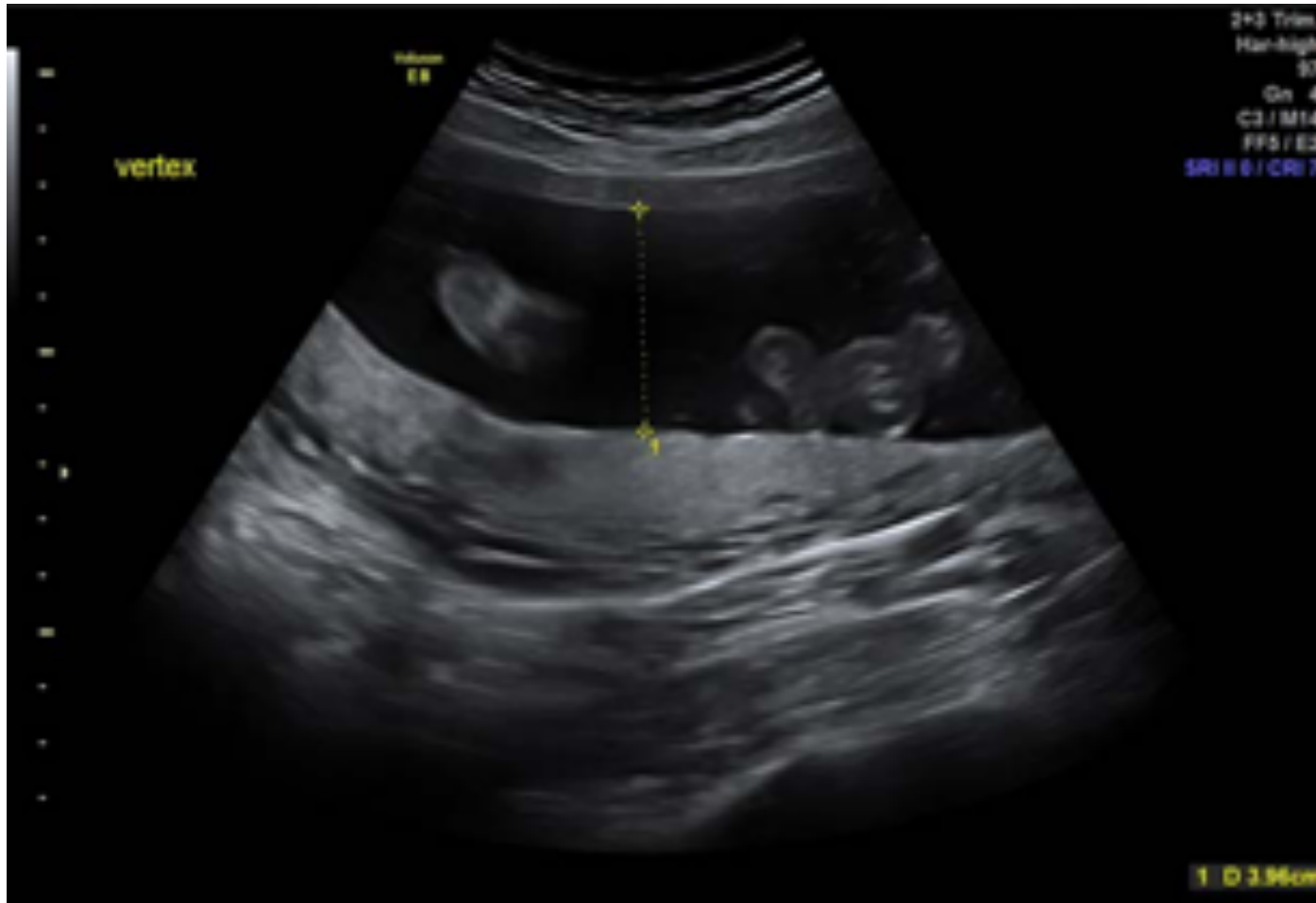

Lateral ventricles



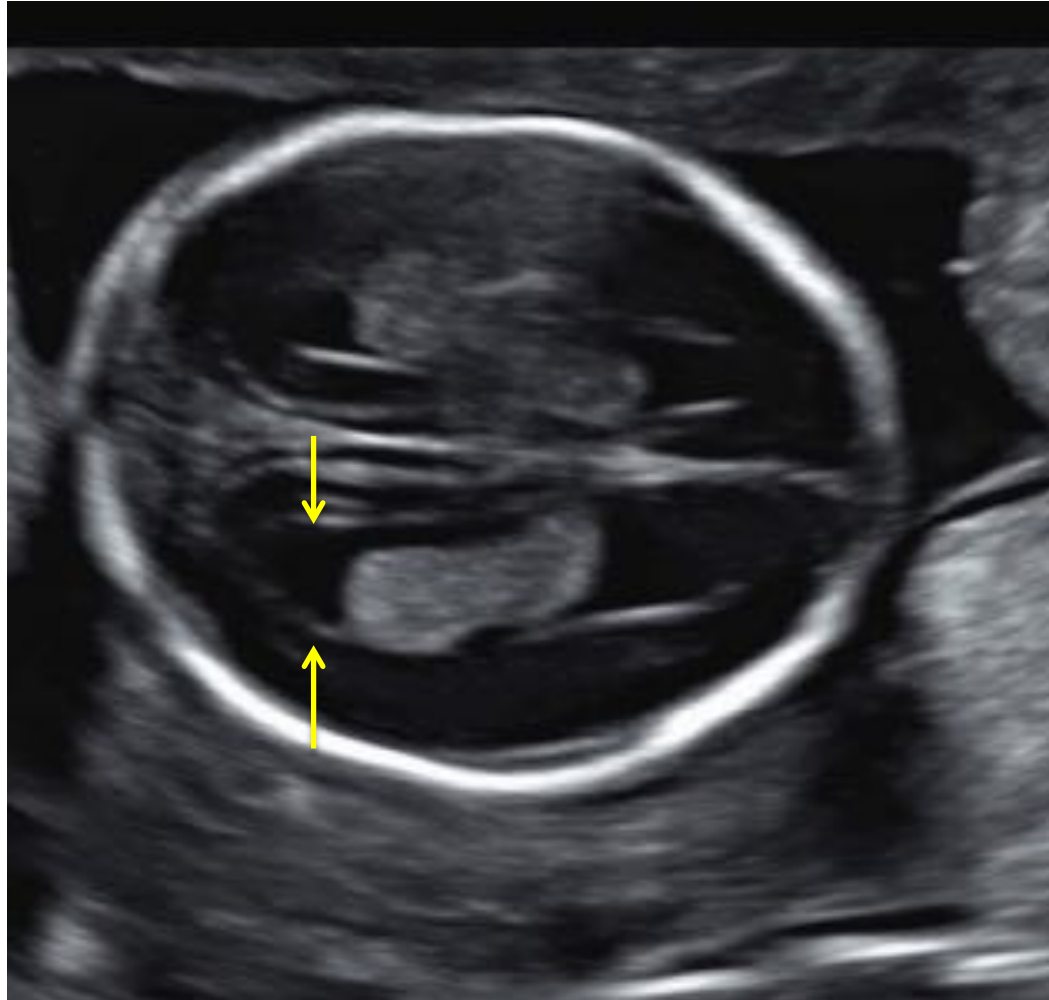

Lateral ventricles with measurement



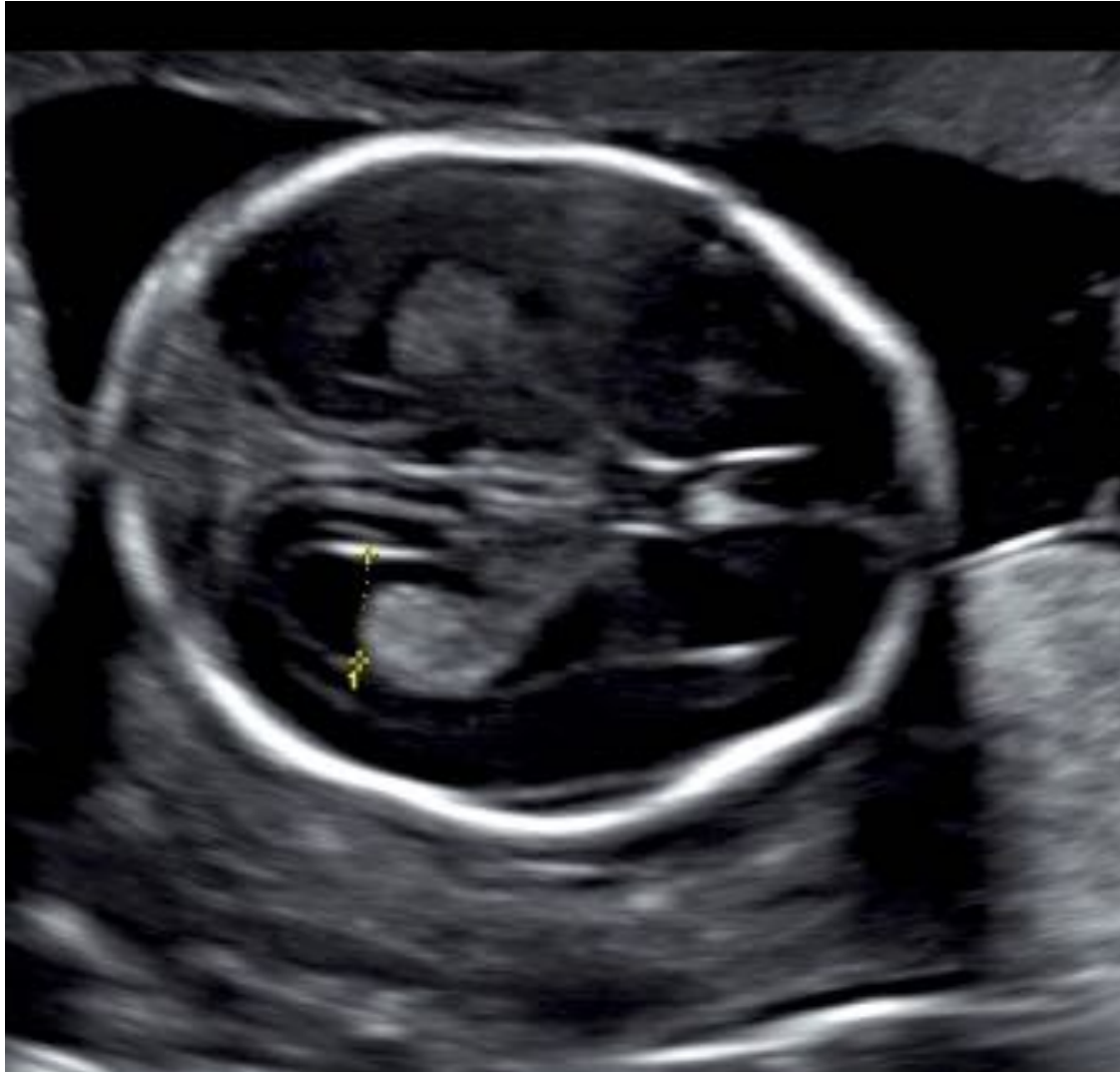

Bilateral choroid plexus



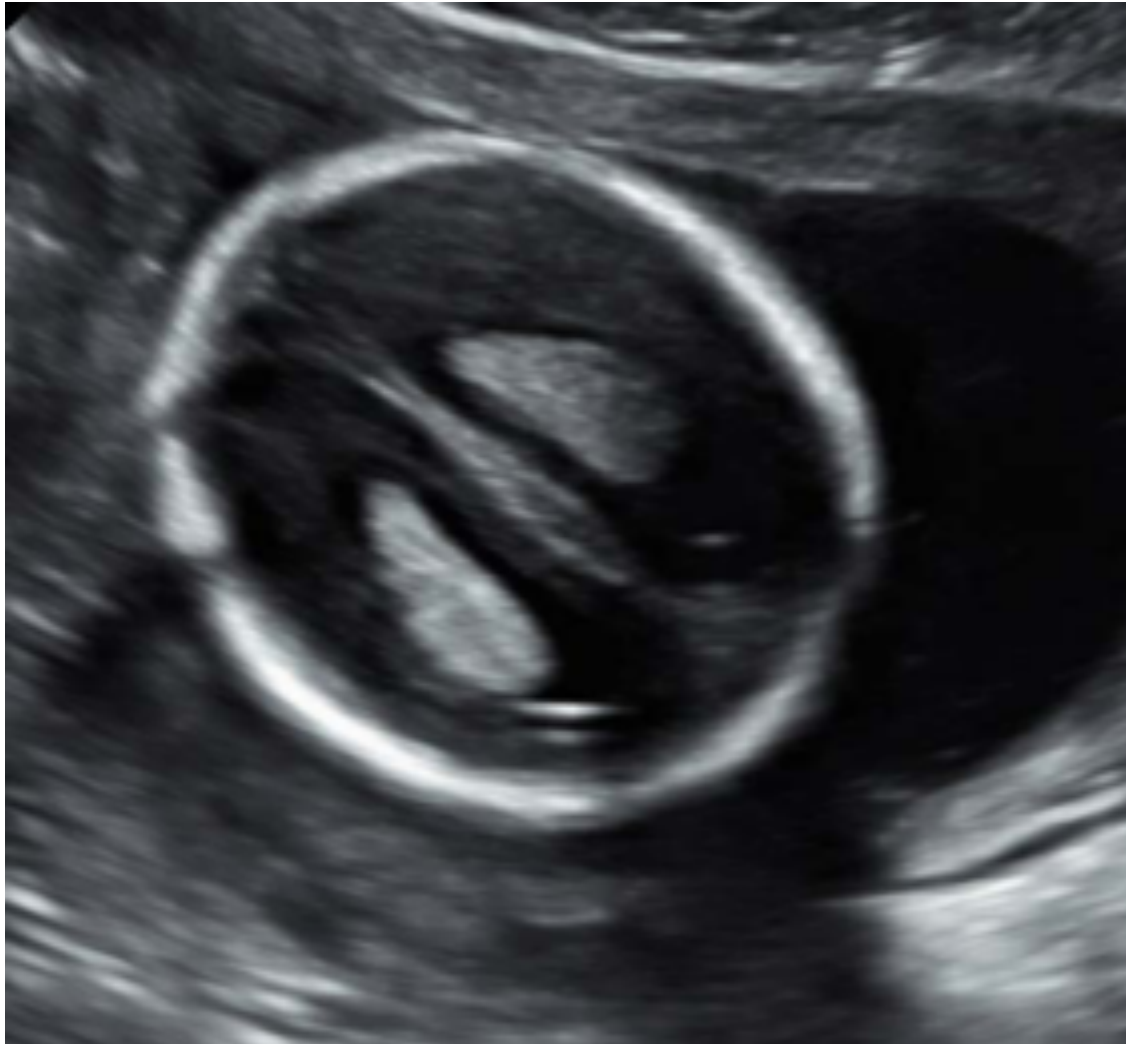

Midline falx, Cavum septi pellucidum (CSP)



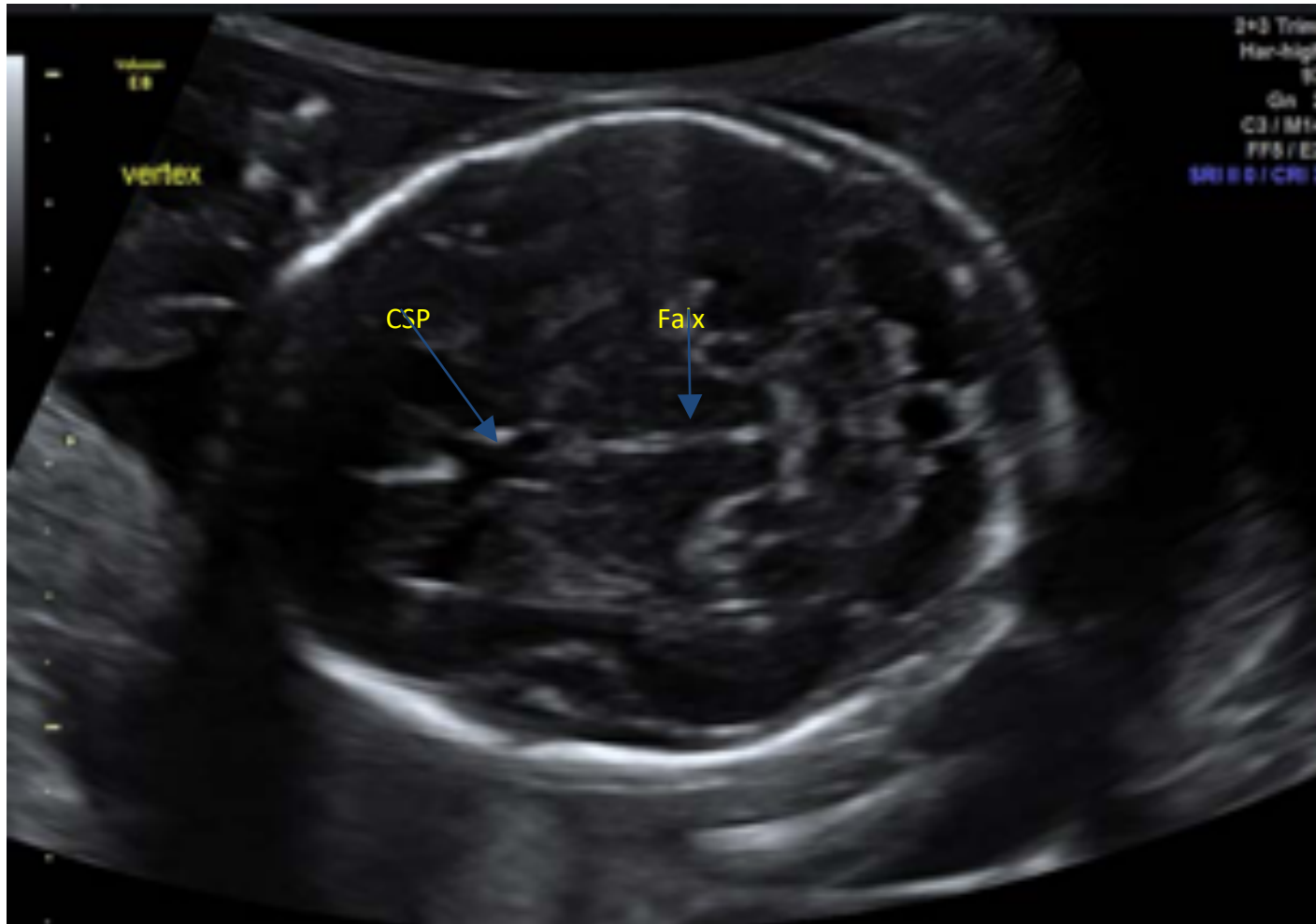

BPD/HC



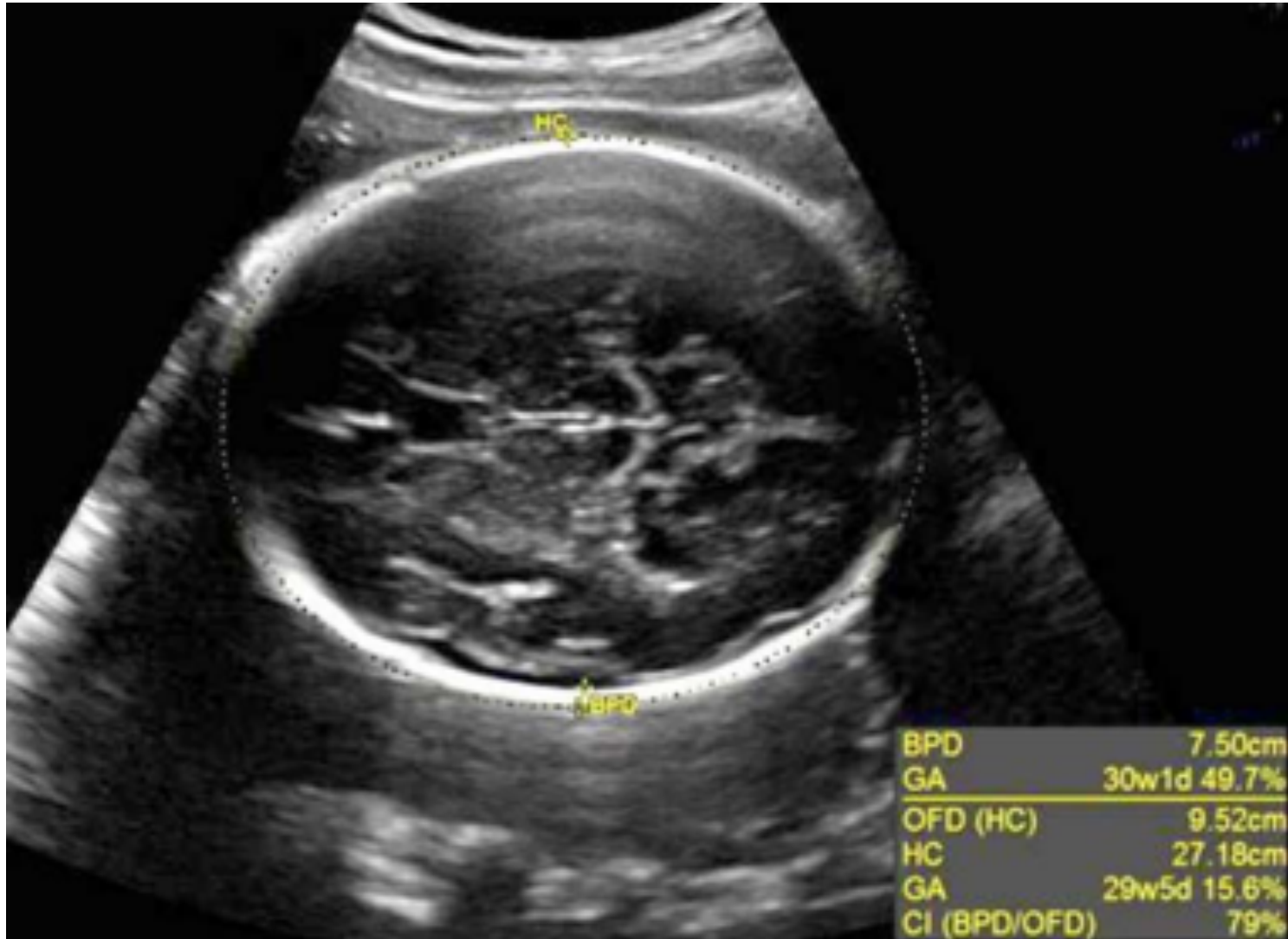

AC, Stomach



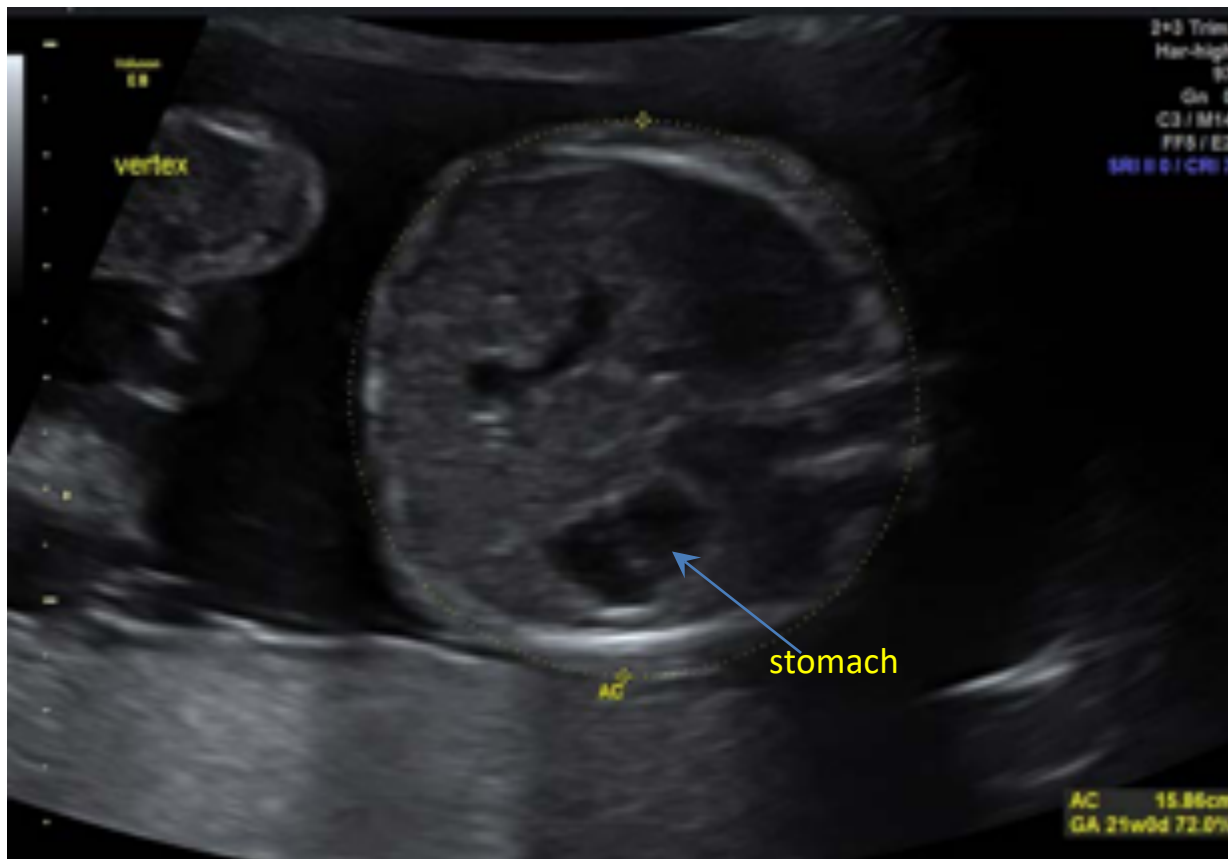

Bilateral Femur with FL



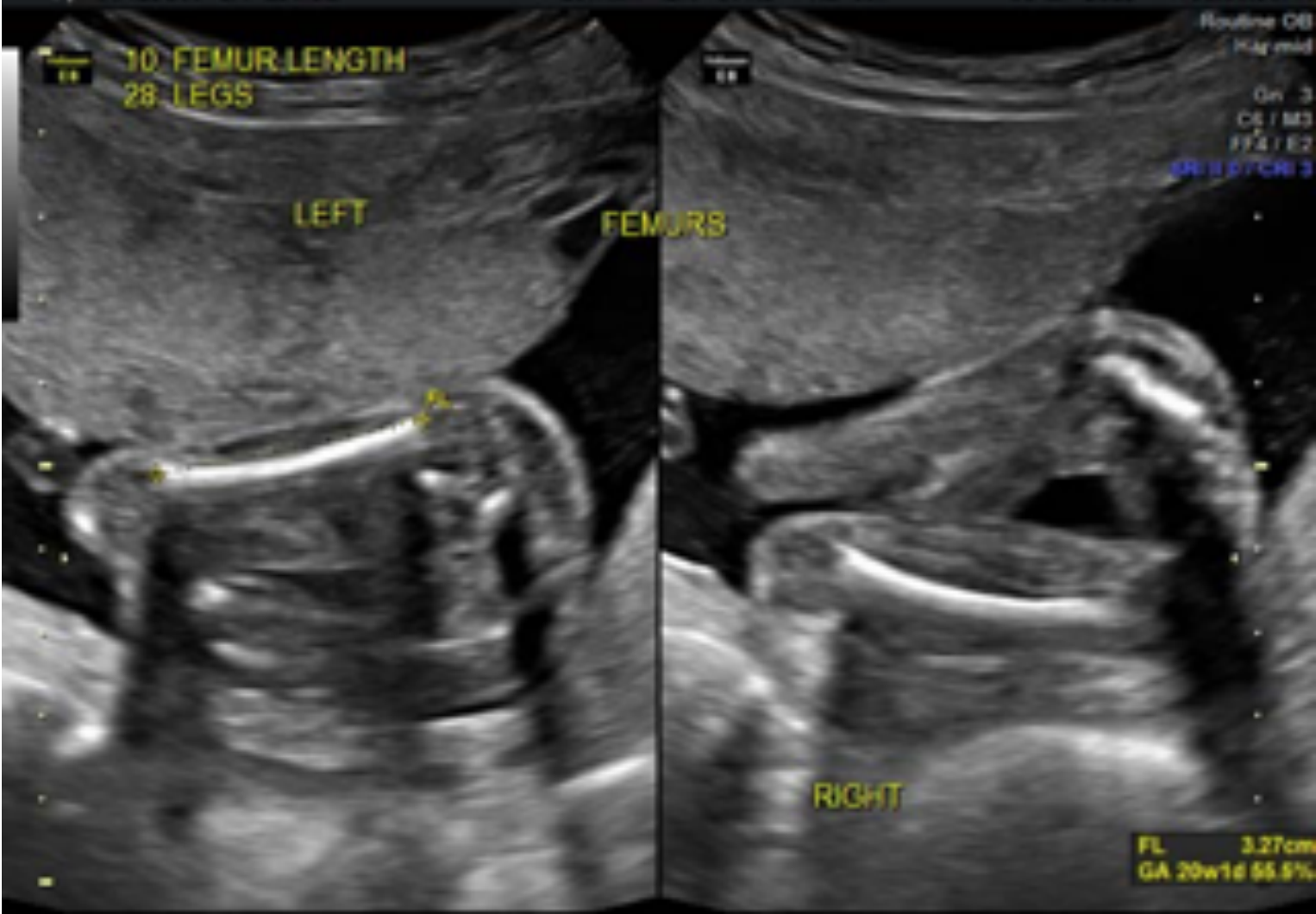

corpus callosum



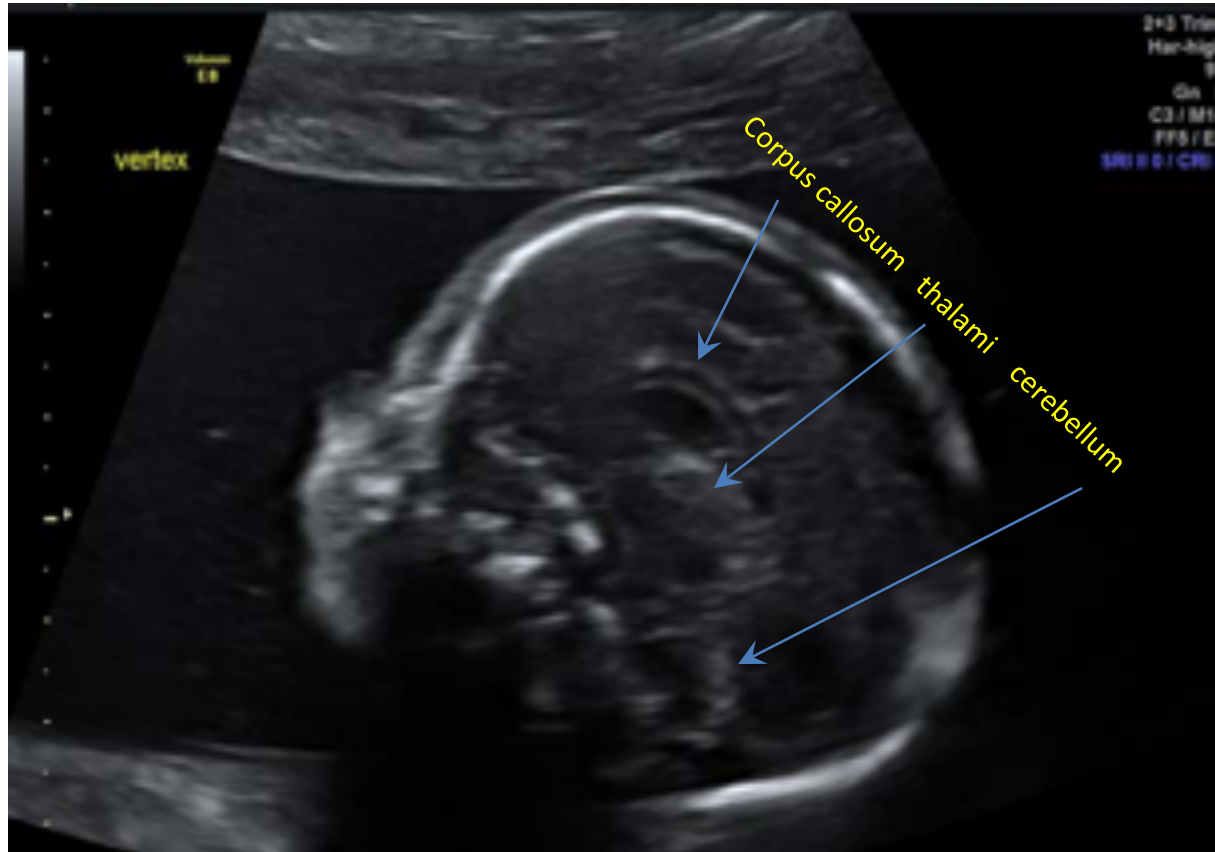

Nuchal Fold



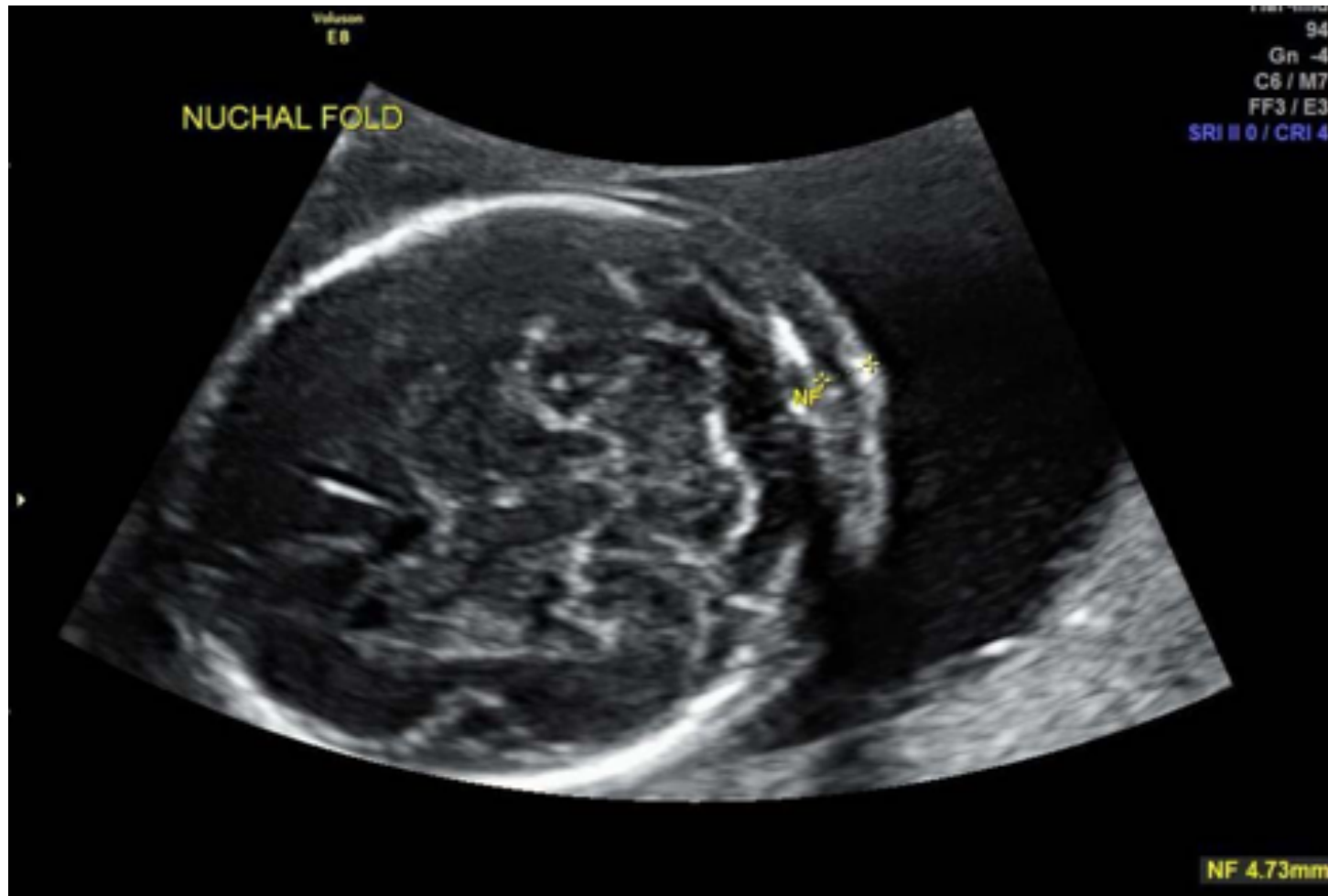

Cerebellum measurement



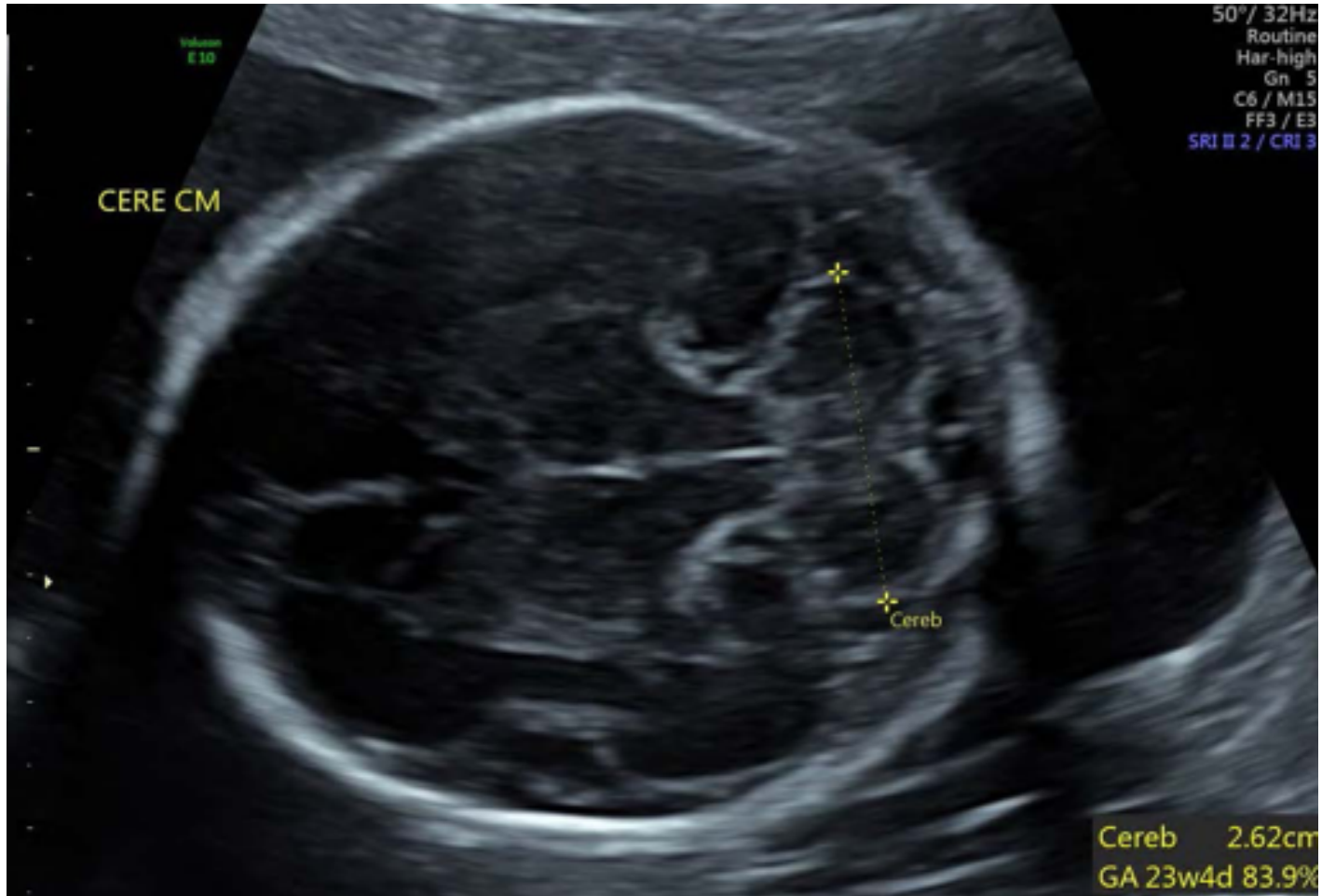

Cerebellum, cisterna magna



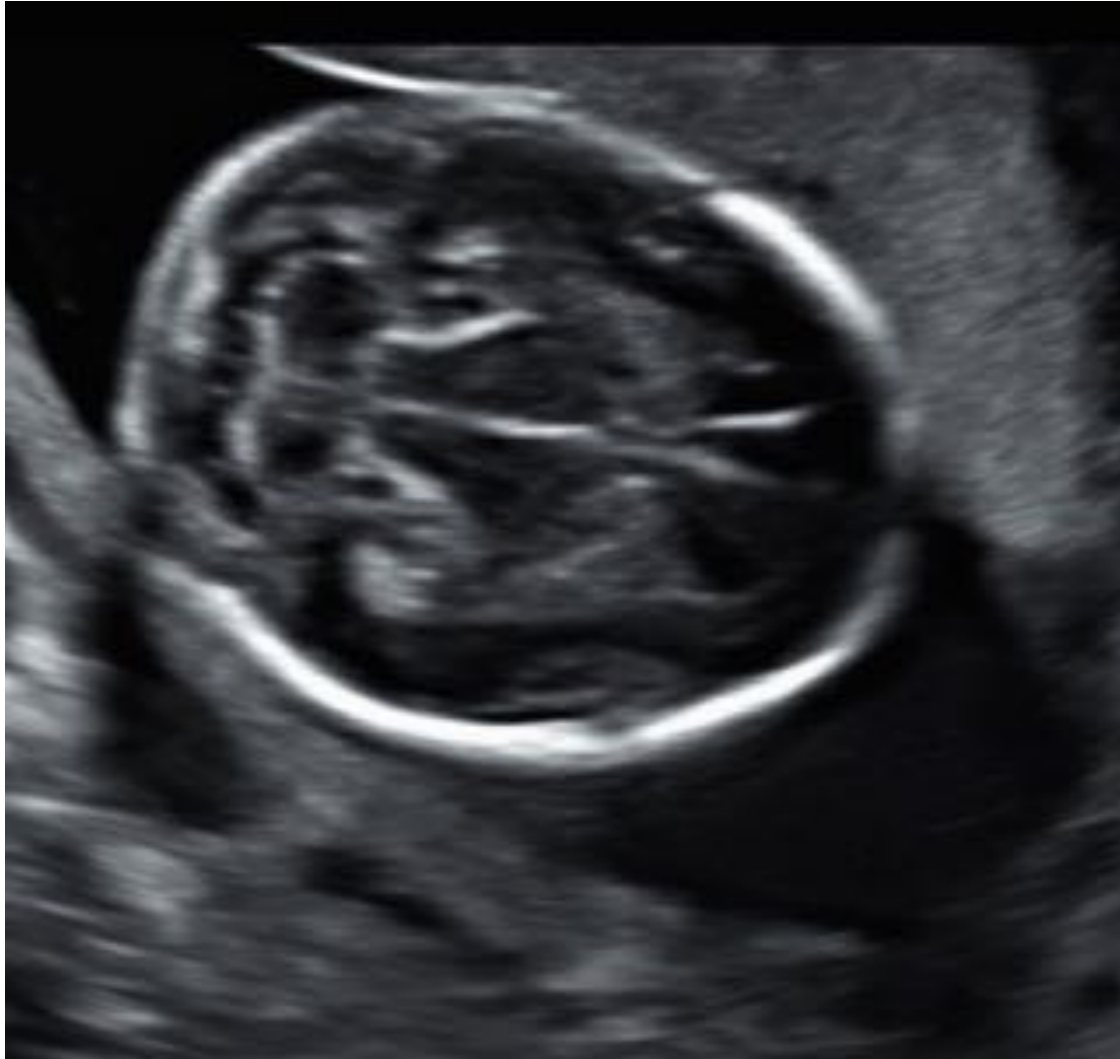

Cerebellar vermis



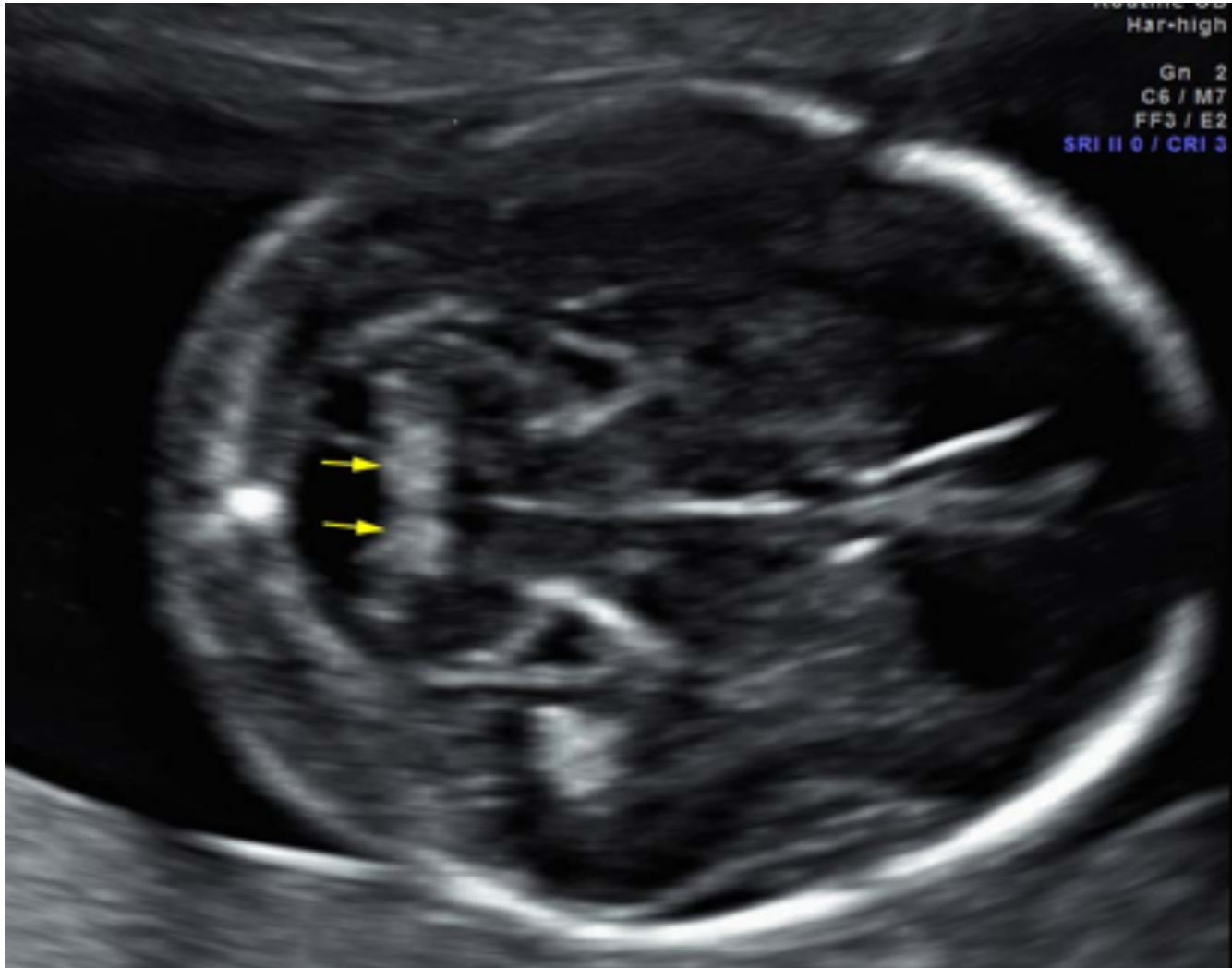

Another example cerebellar vermis

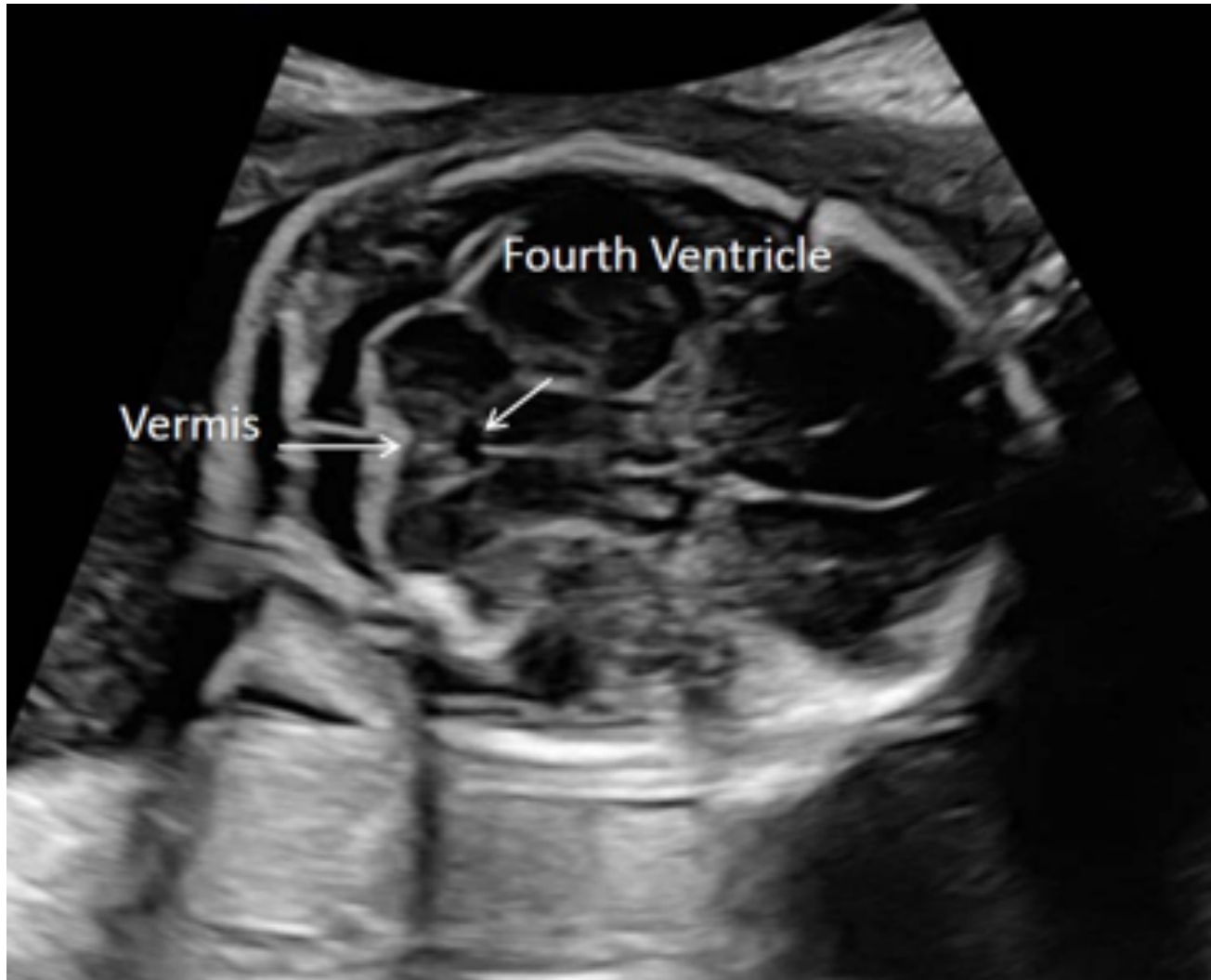

4th ventricle/Cerebellar vermis



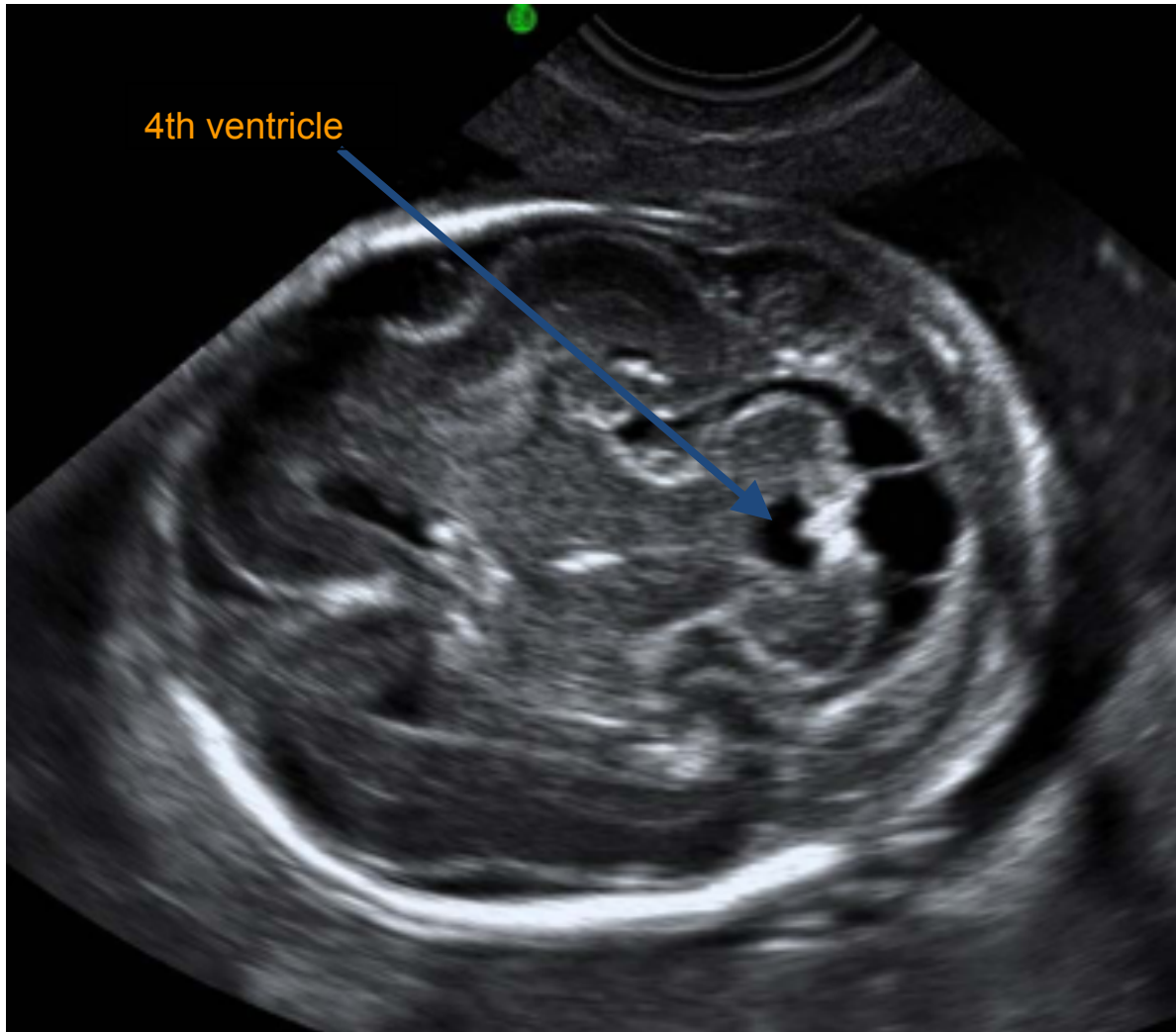

Integrity and shape of cranial vault

multiple examples



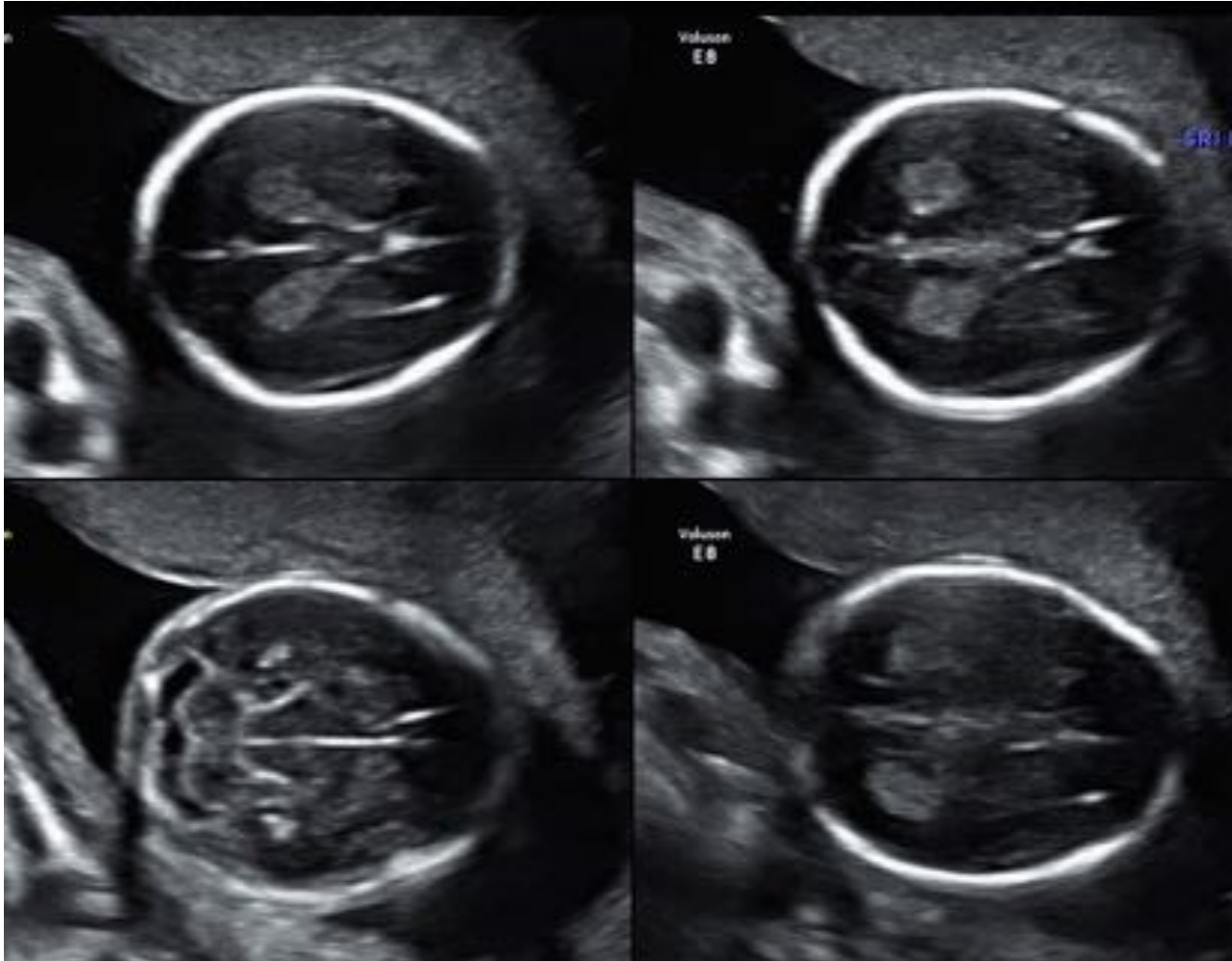

Integrity and shape of cranial vault

continued examples



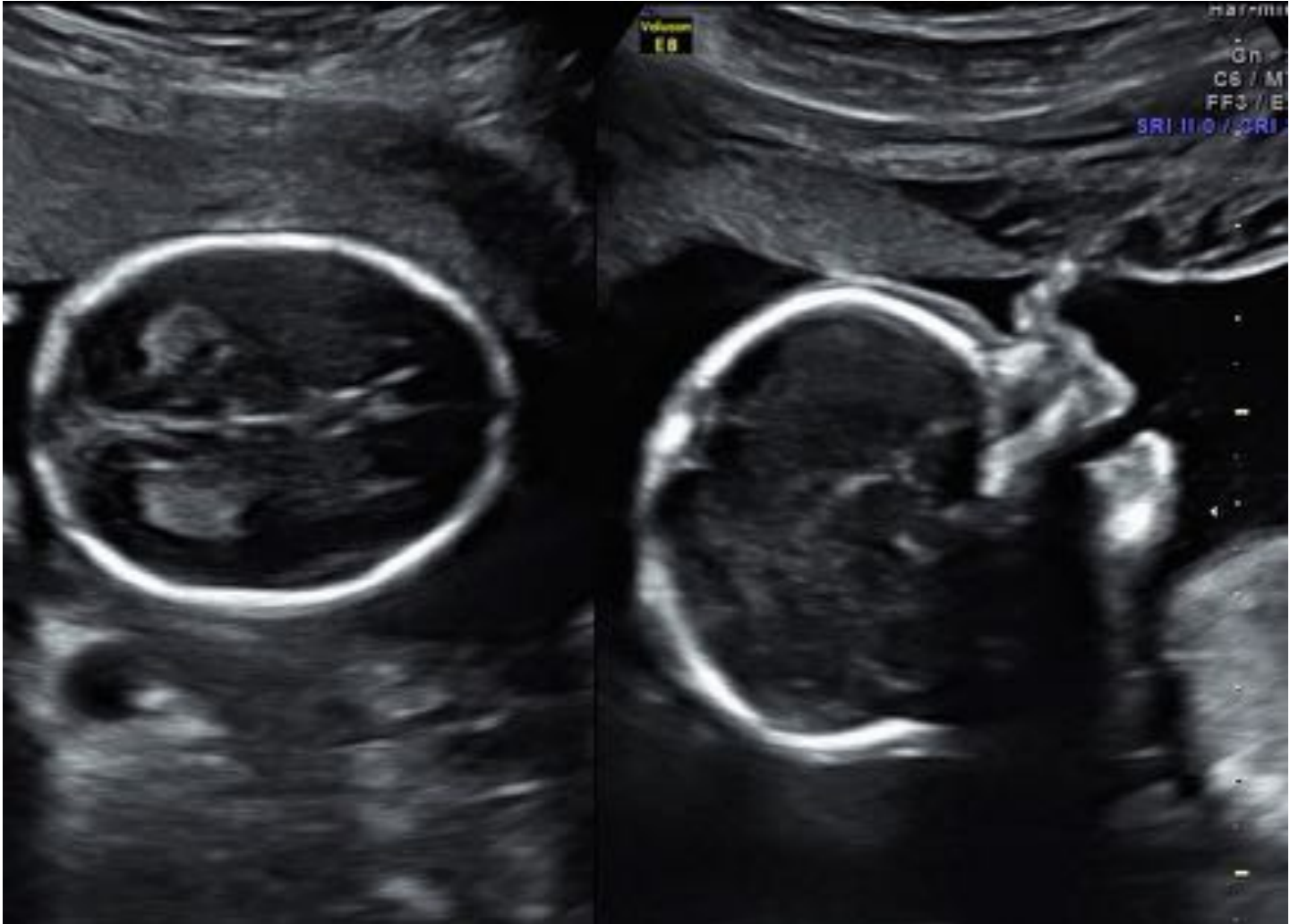

Profile



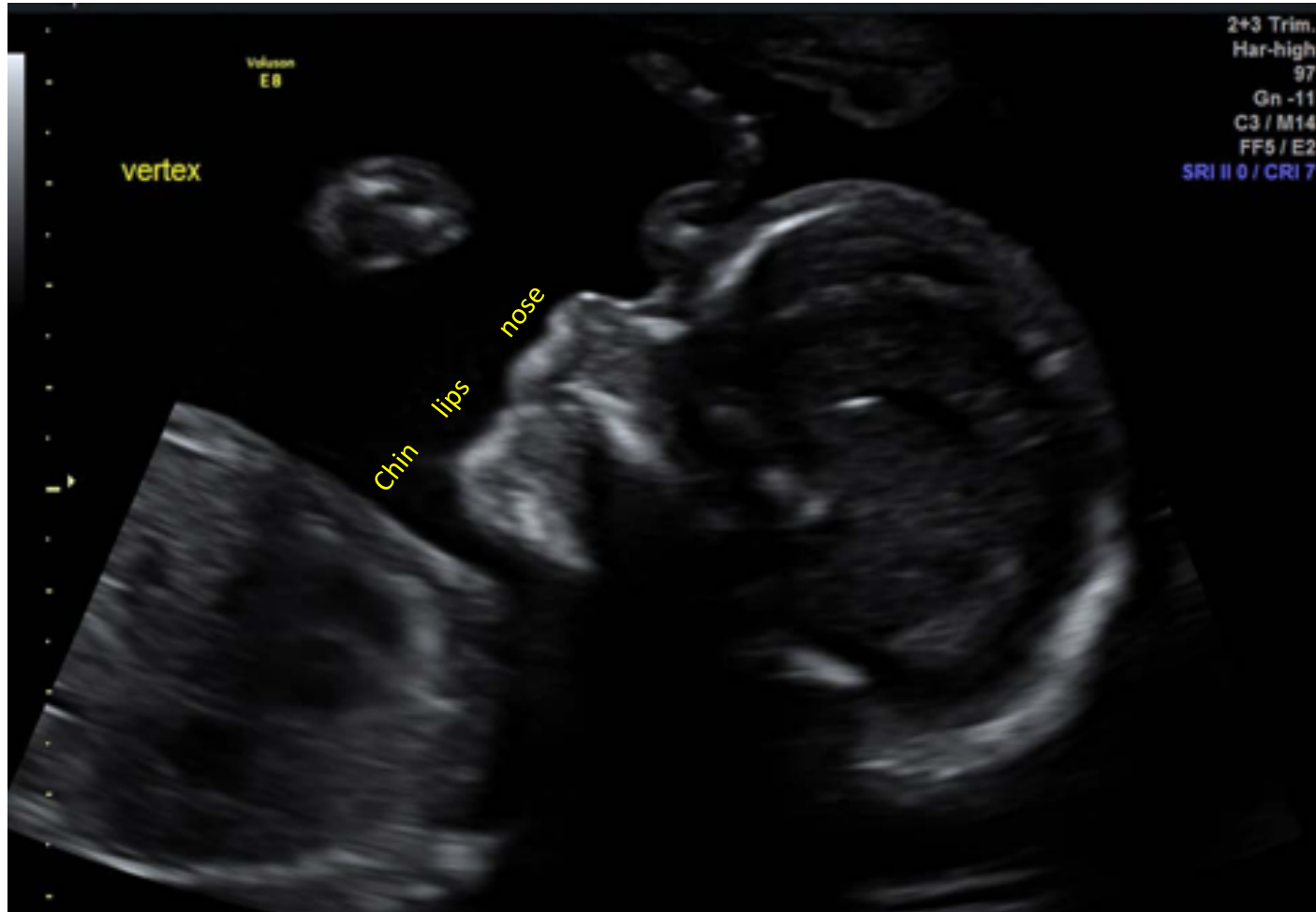

3rd ventricle



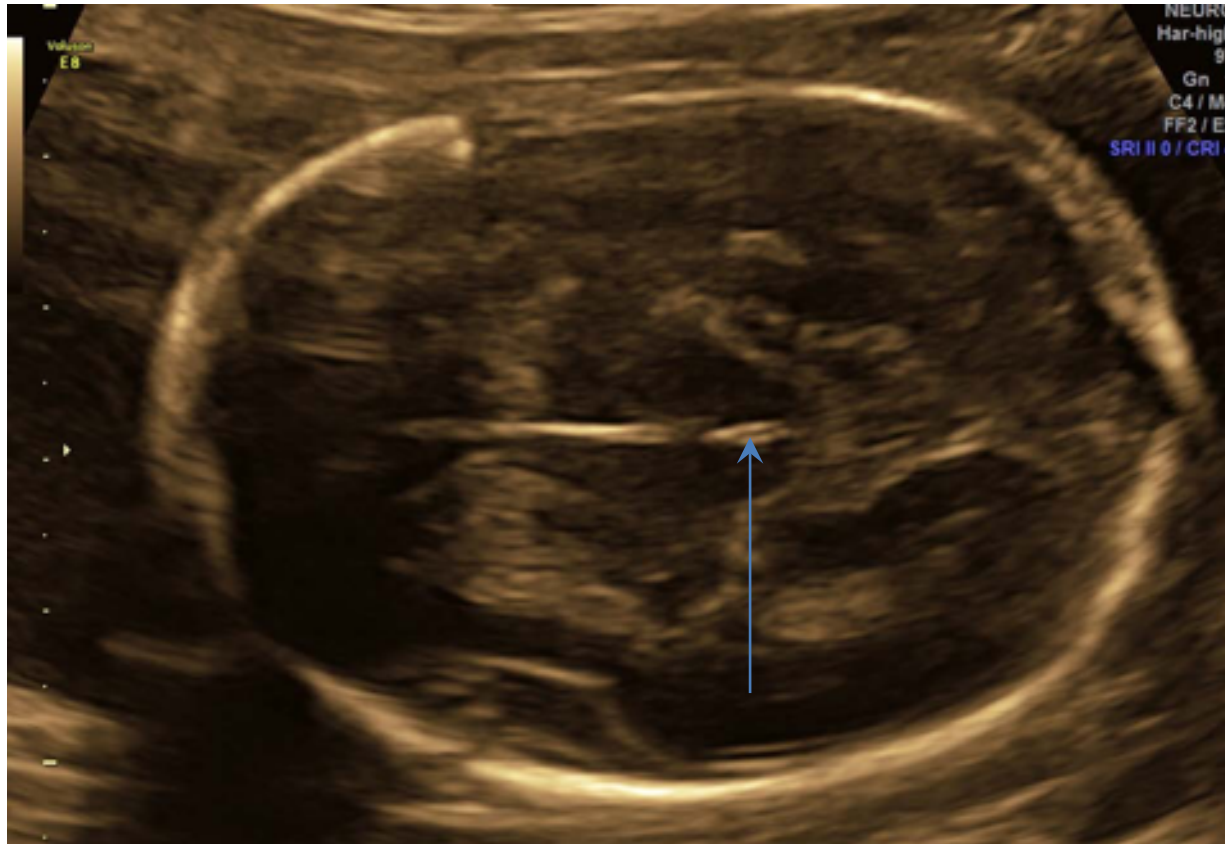

Upper lip/nose



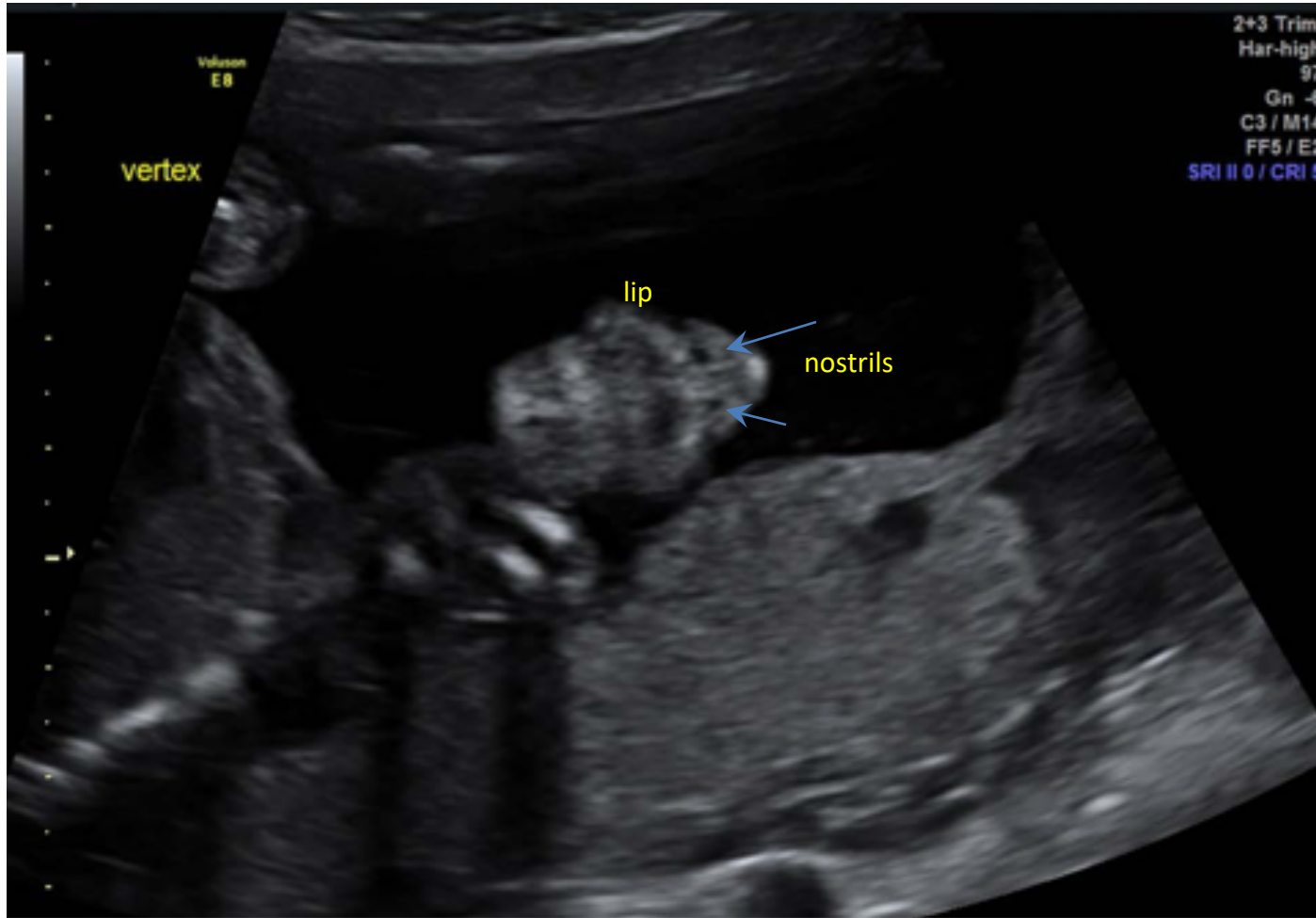

Lenses



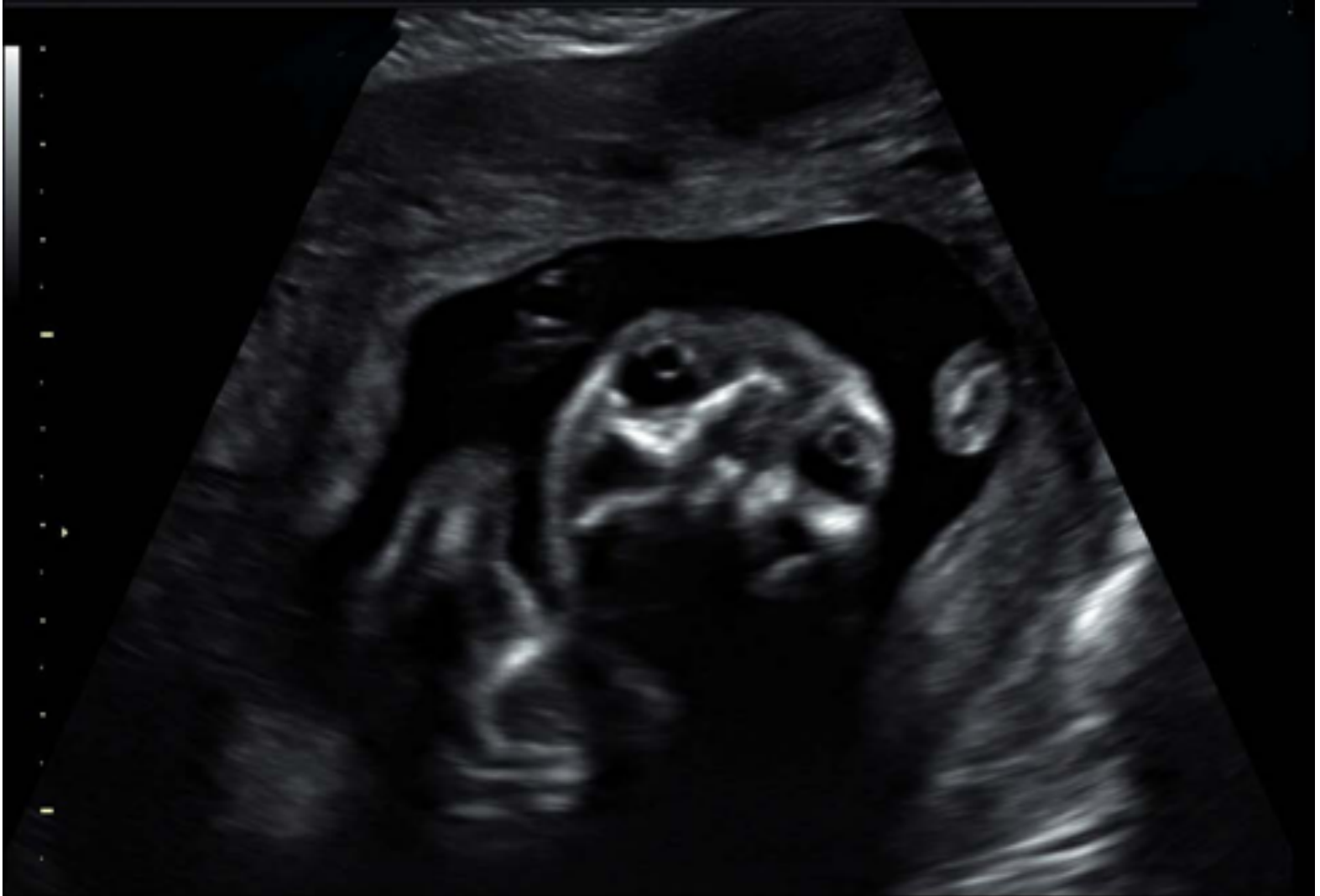

Orbits/Lenses



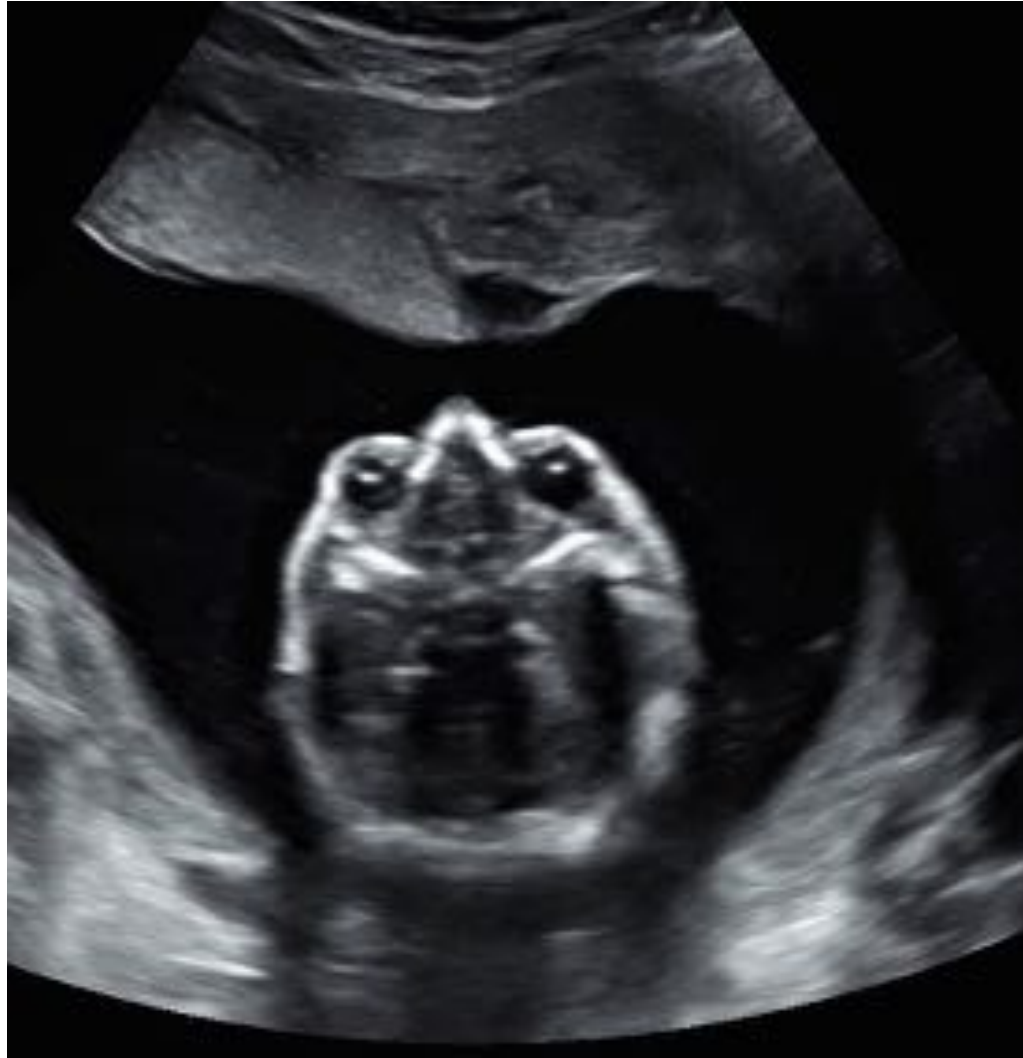

Profile (w/ NB, CC, CBL, Vermis)



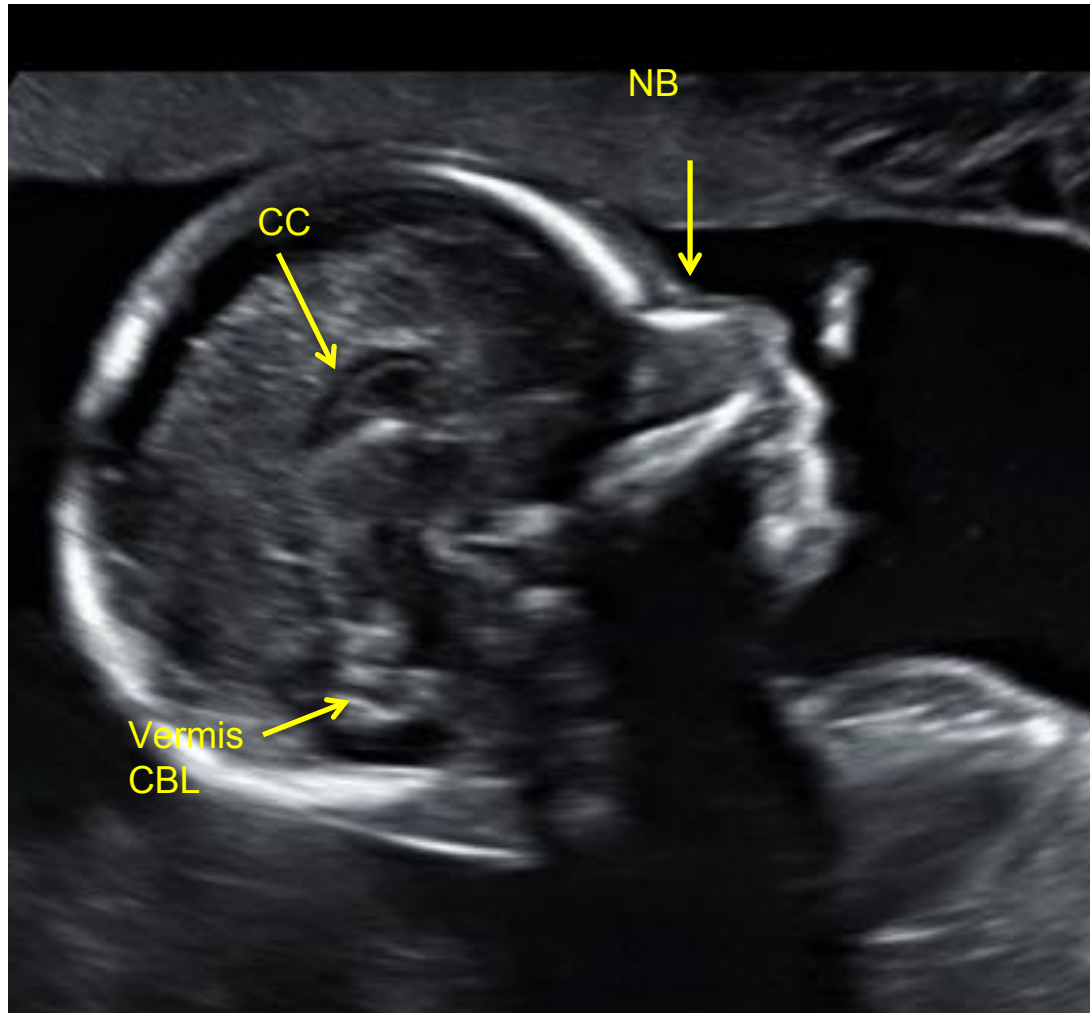

Nasal Bone Measurement



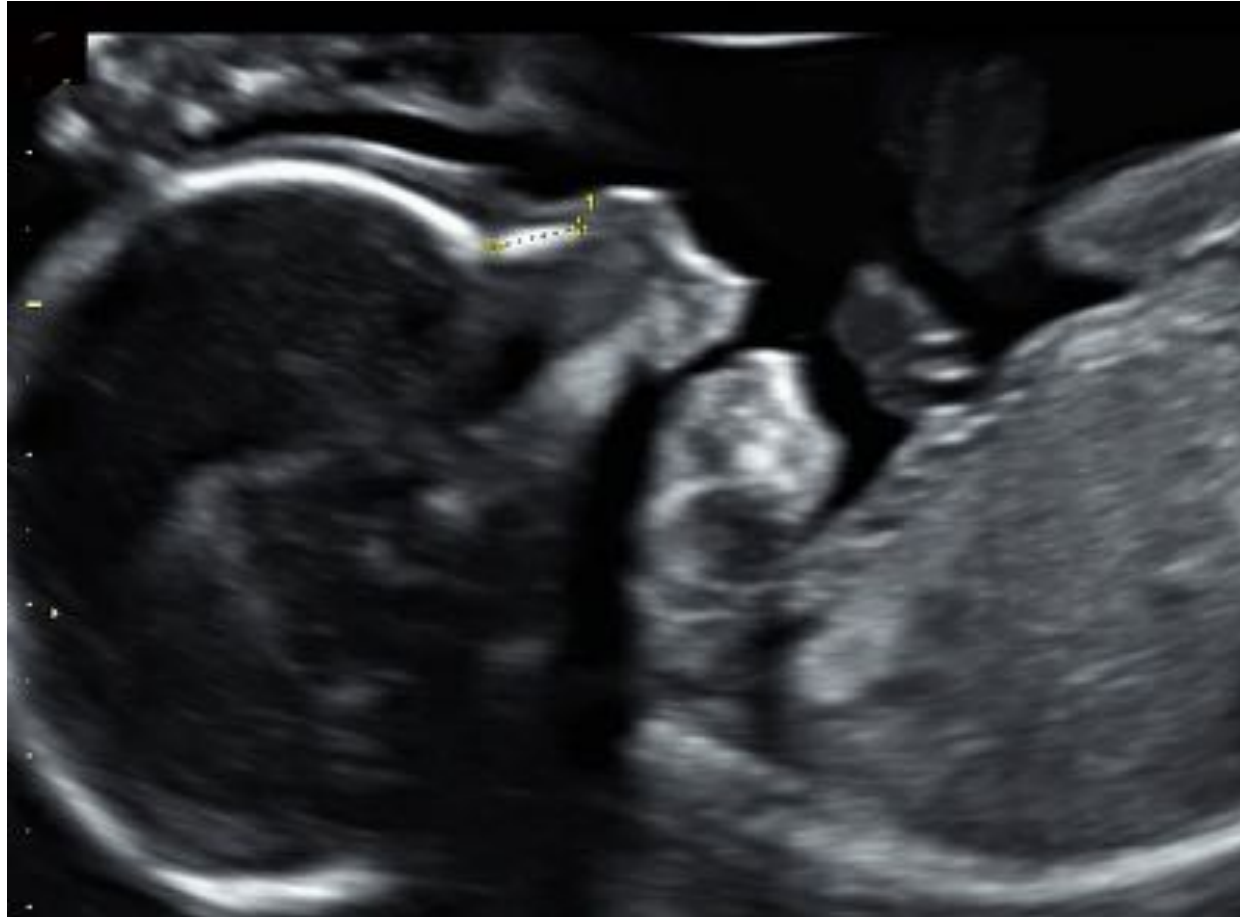

Profile and Mandible



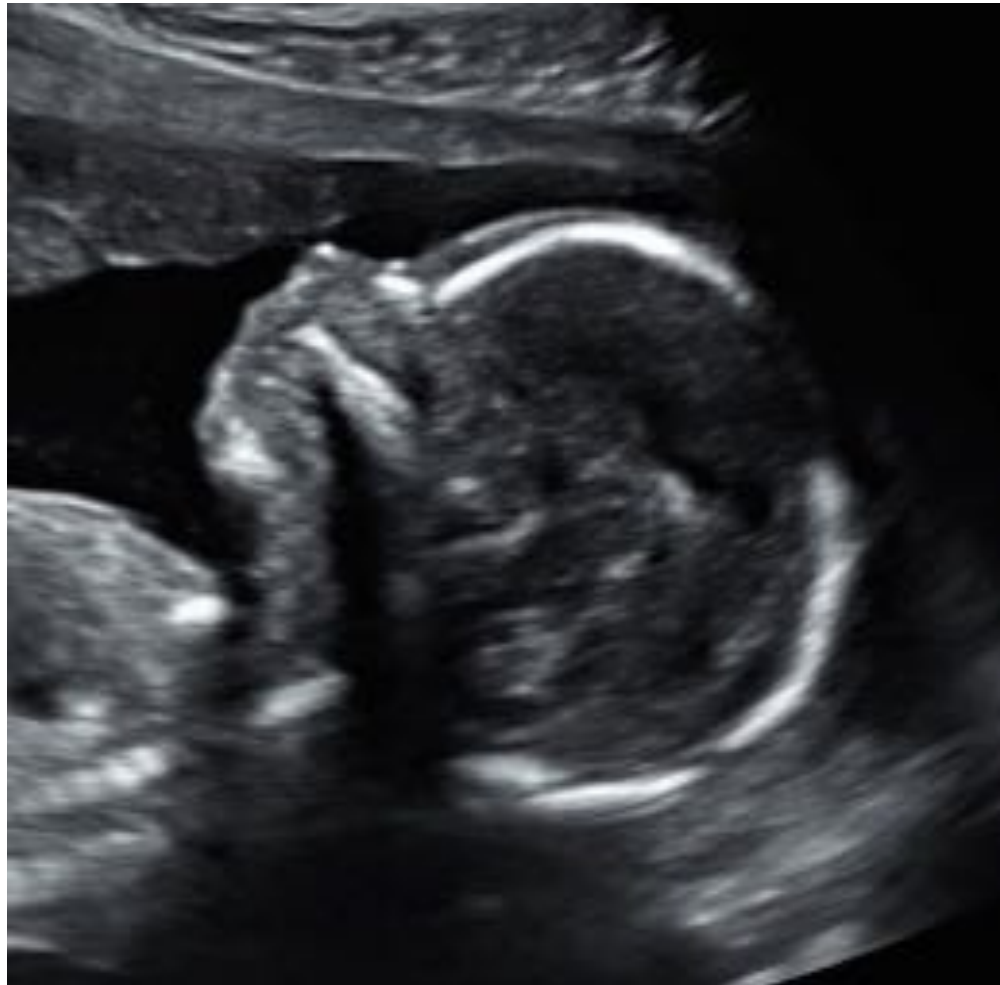

Mandible



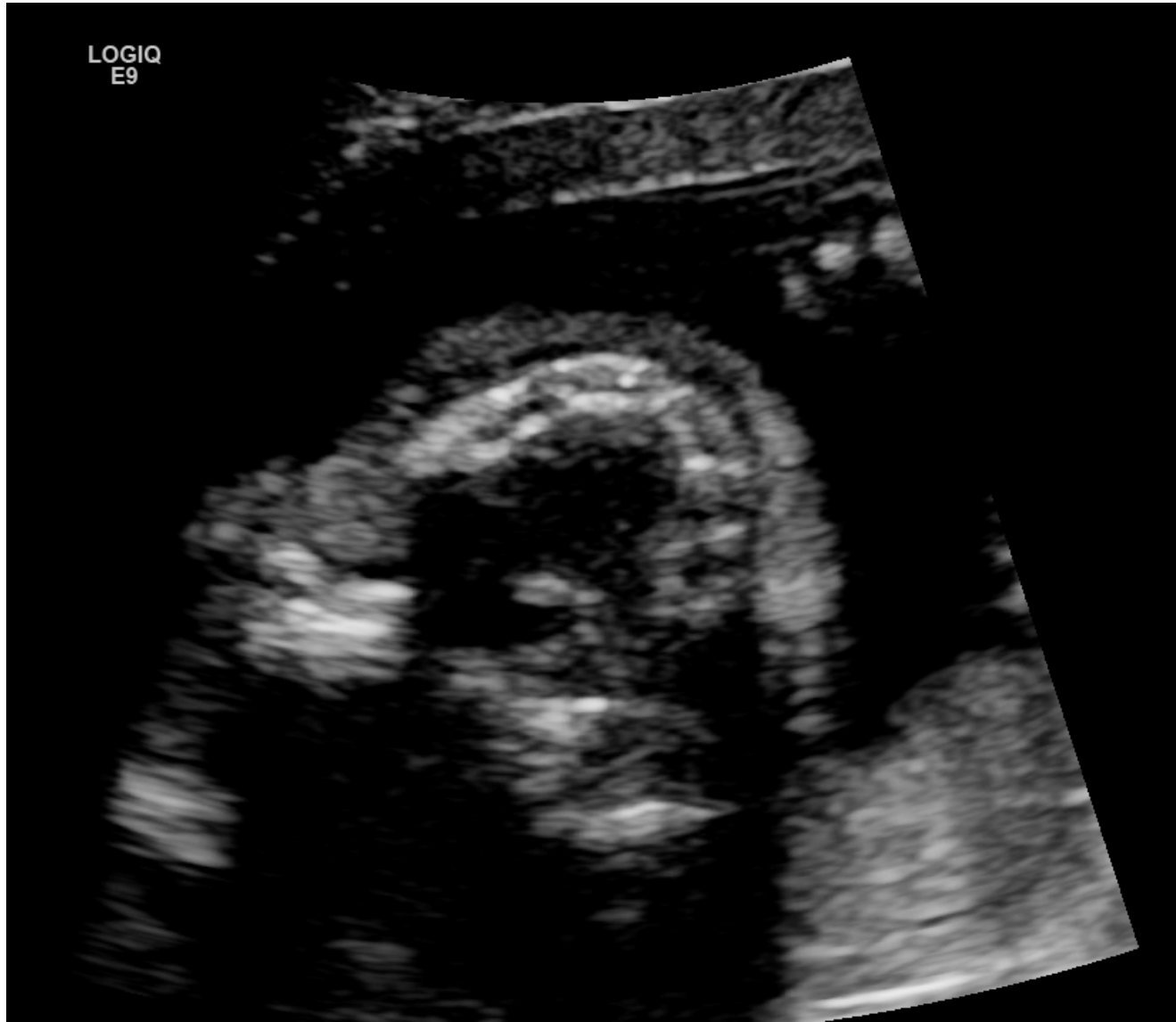

Maxilla/palate



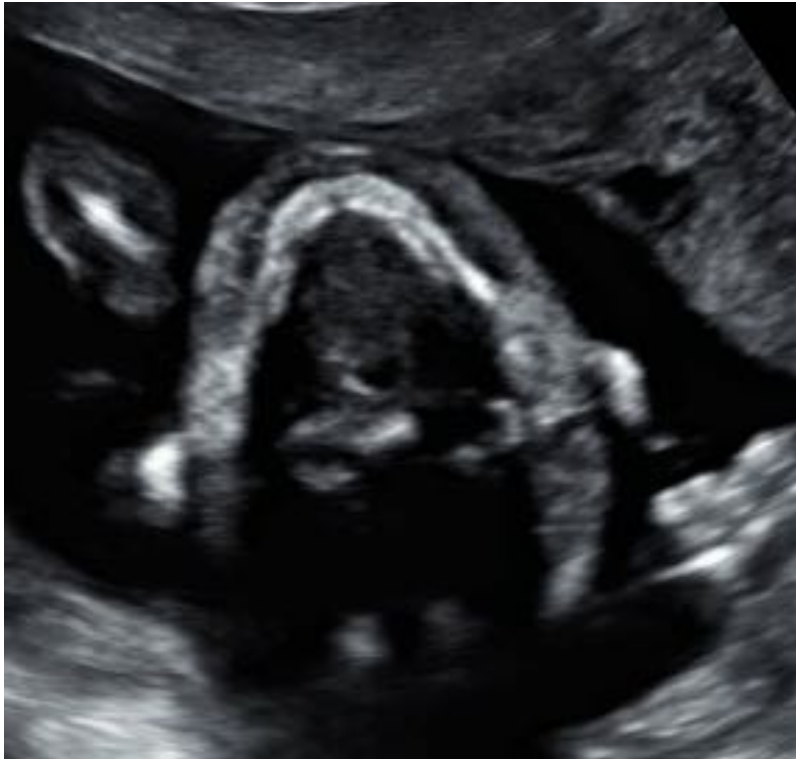

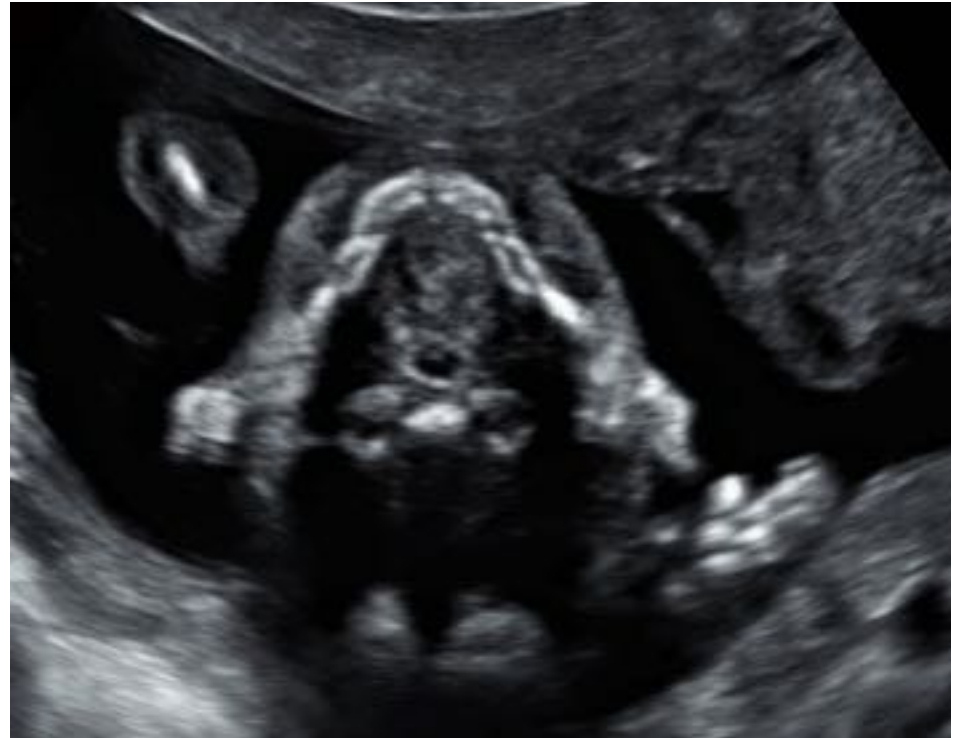

Maxilla/palate continued examples



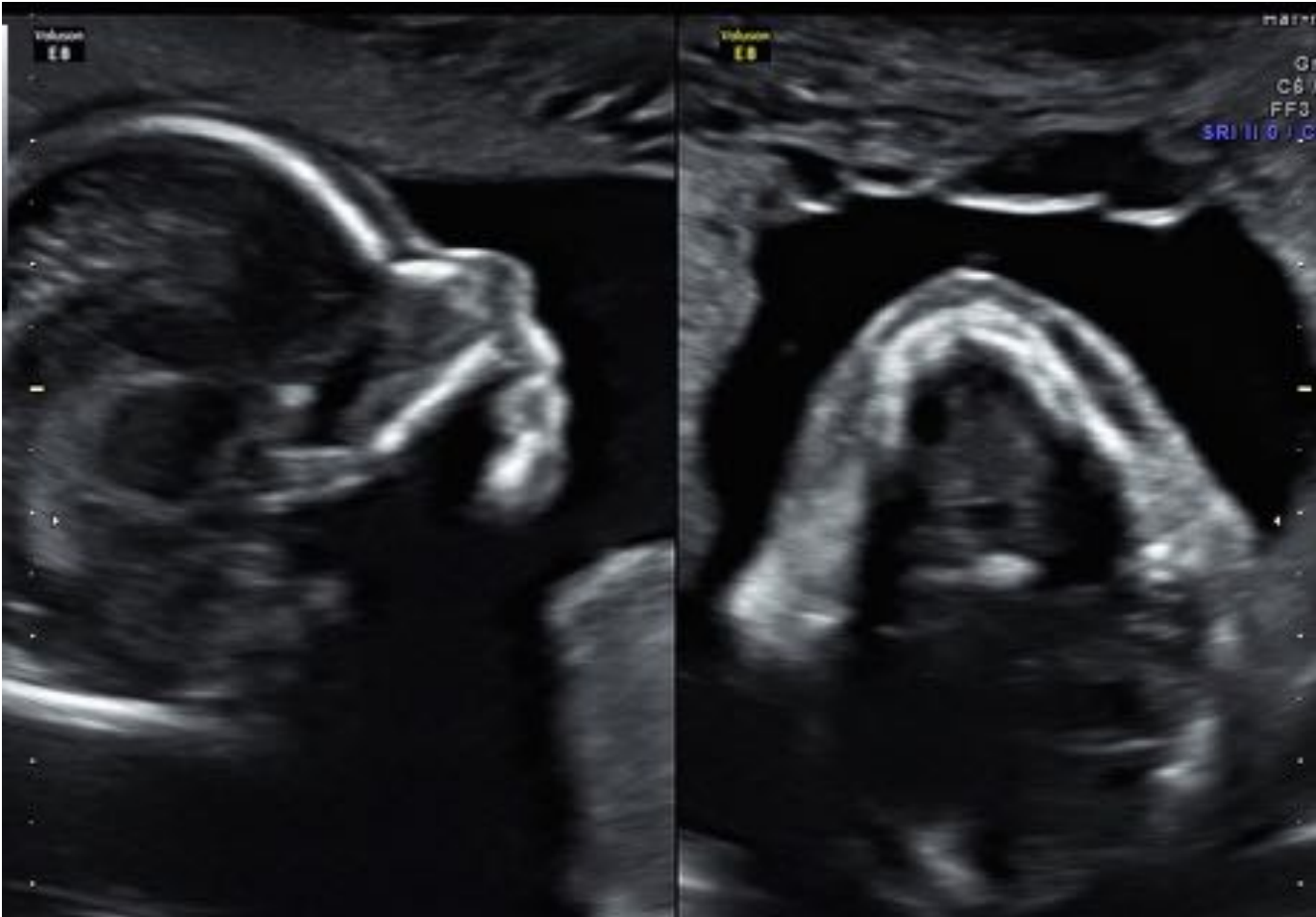

Tongue



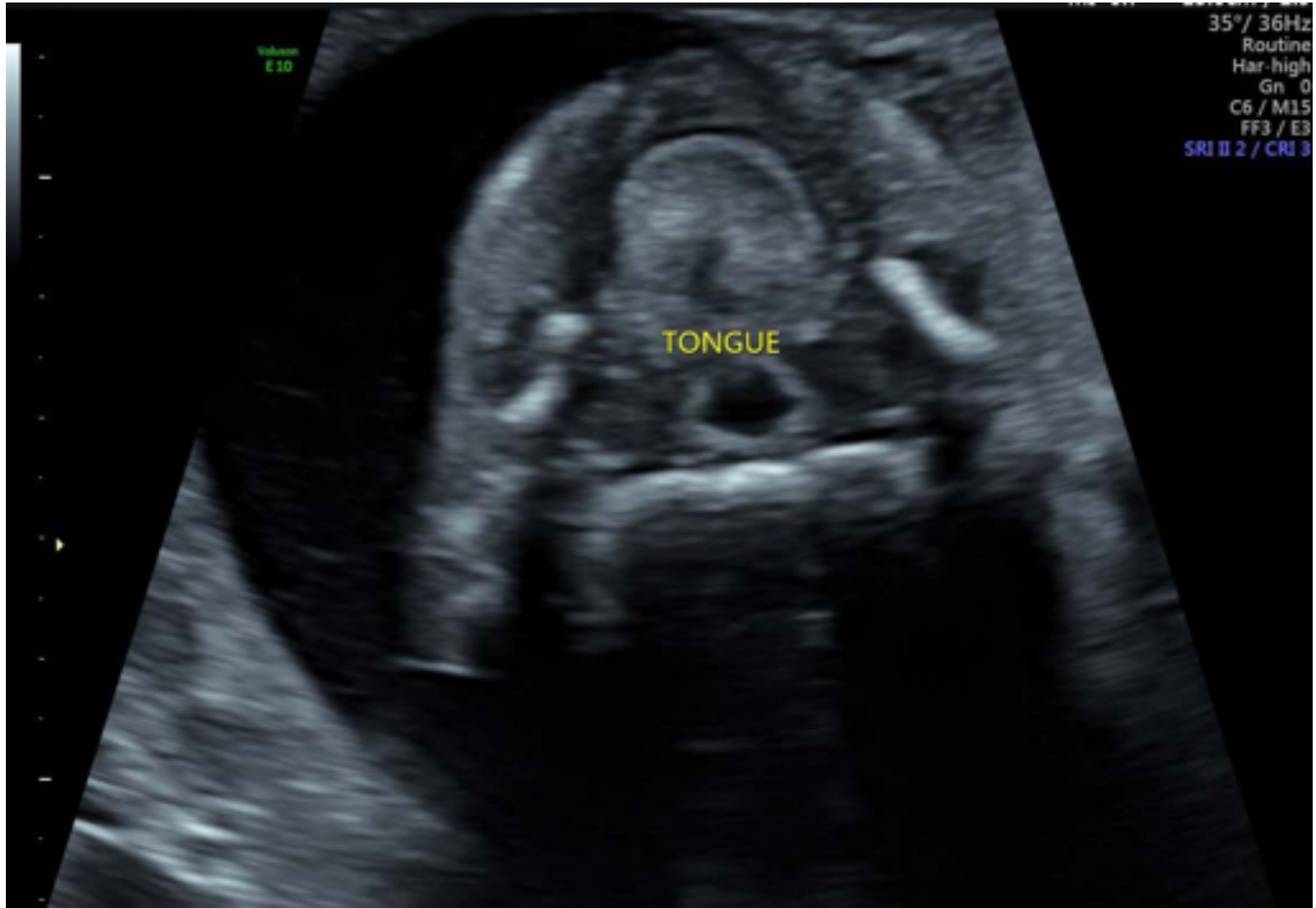

Neck



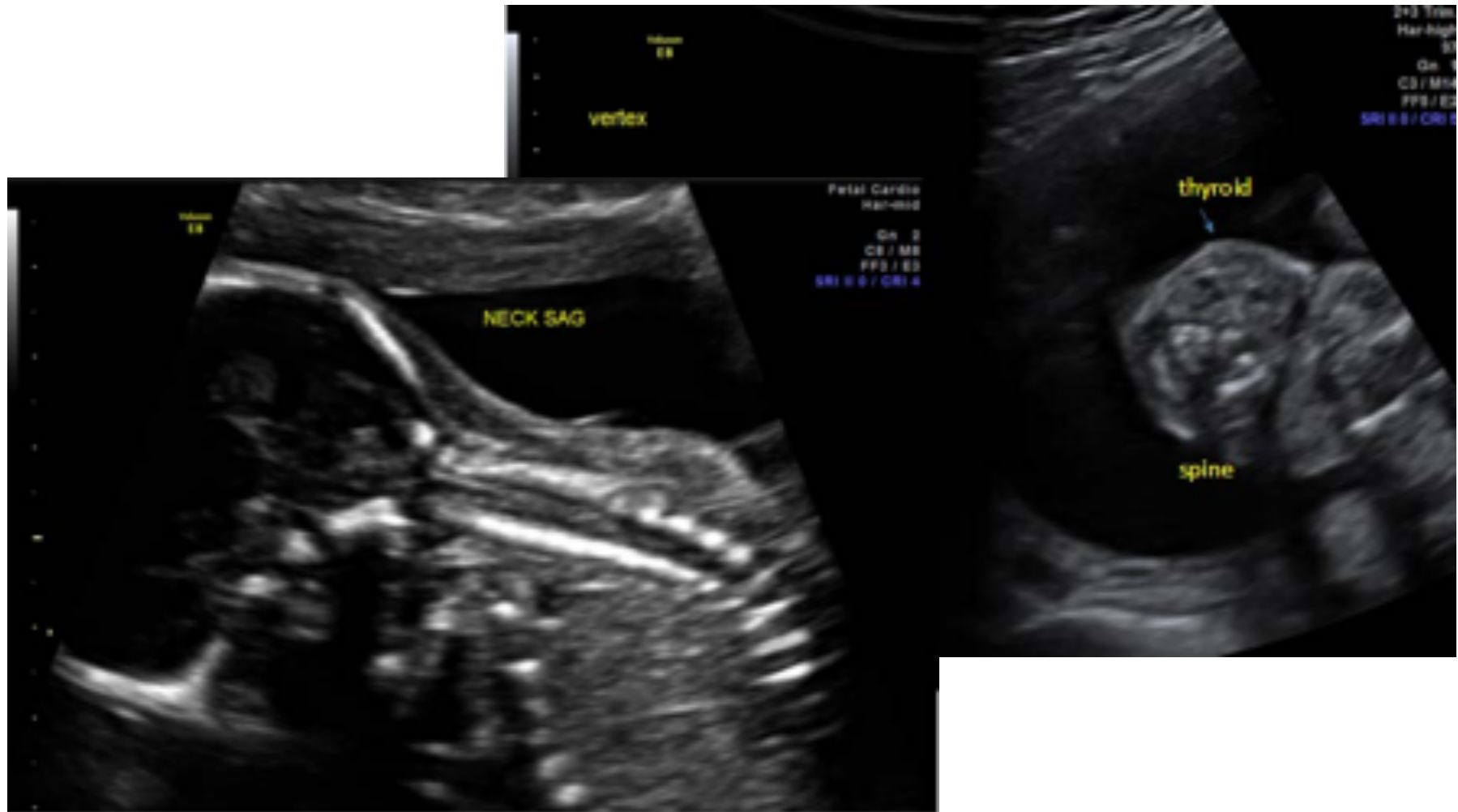

Neck continued examples



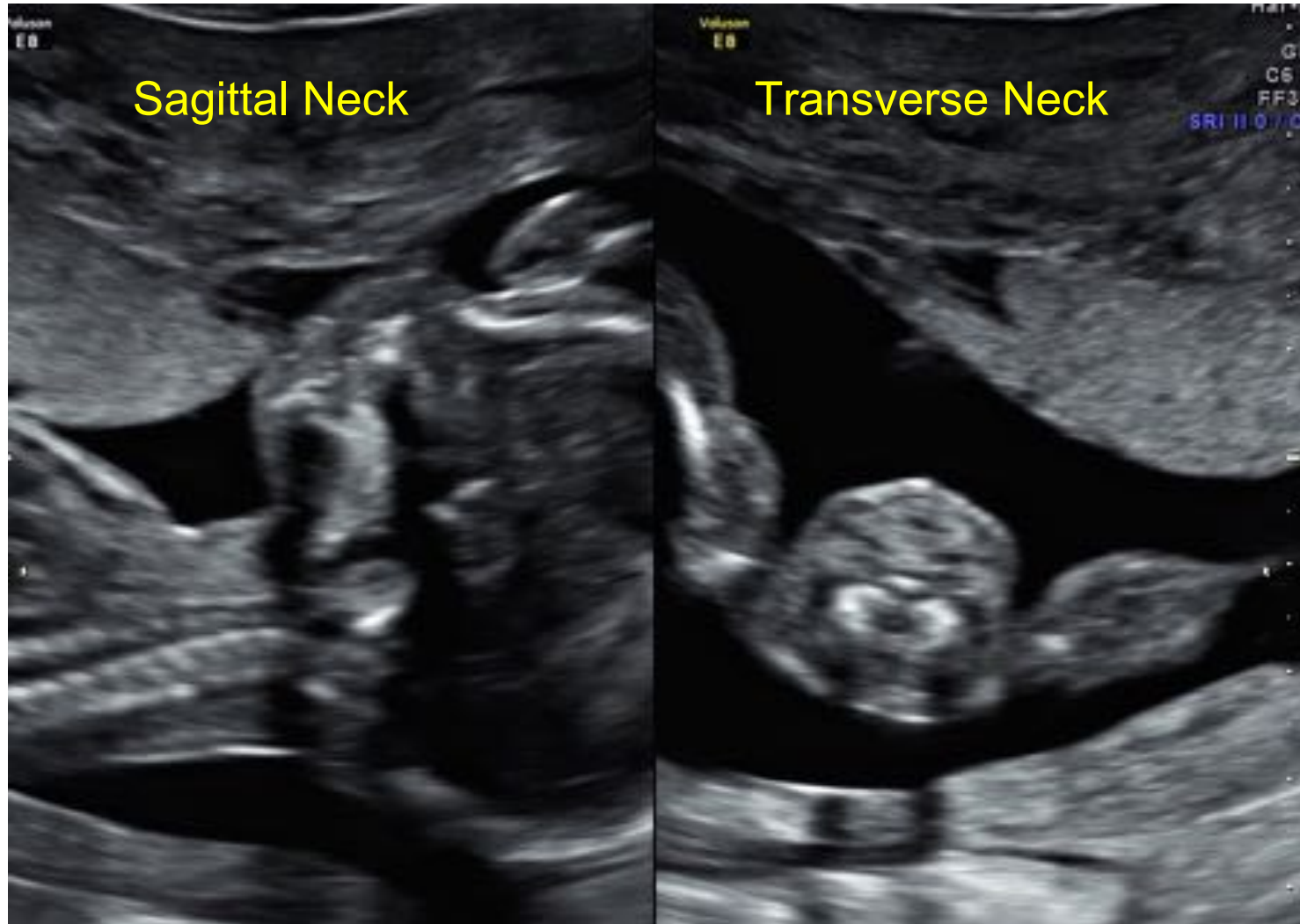

Biometry of orbits- outer to outer



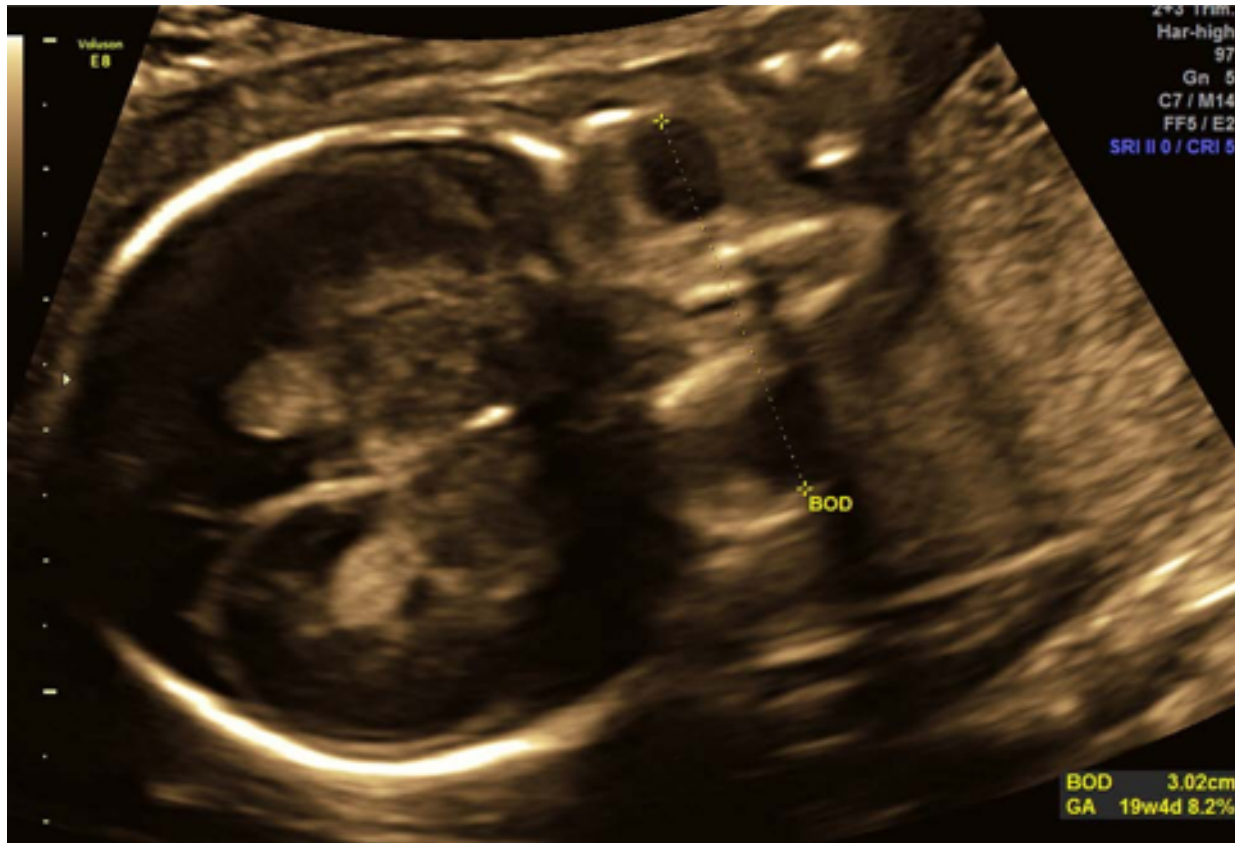

Biometry of orbits- inner to inner



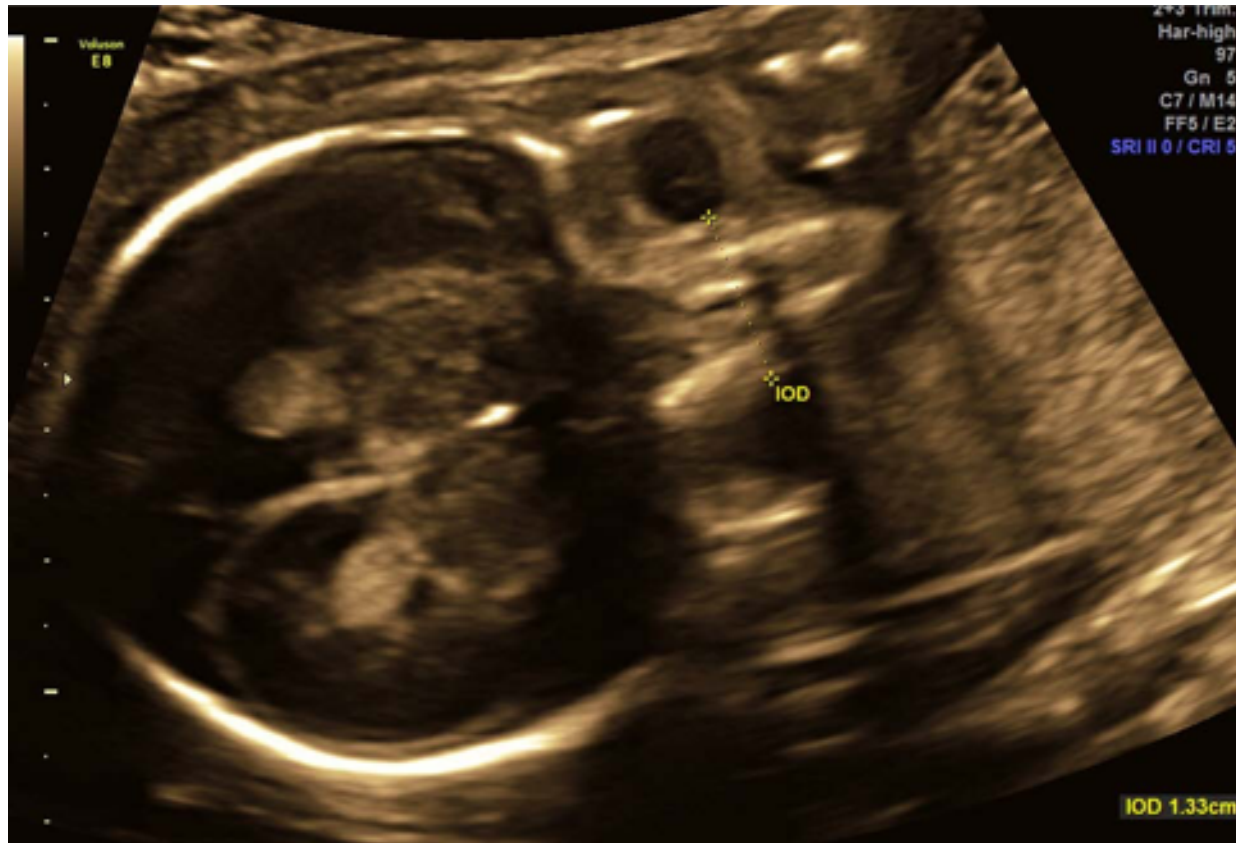

Lungs



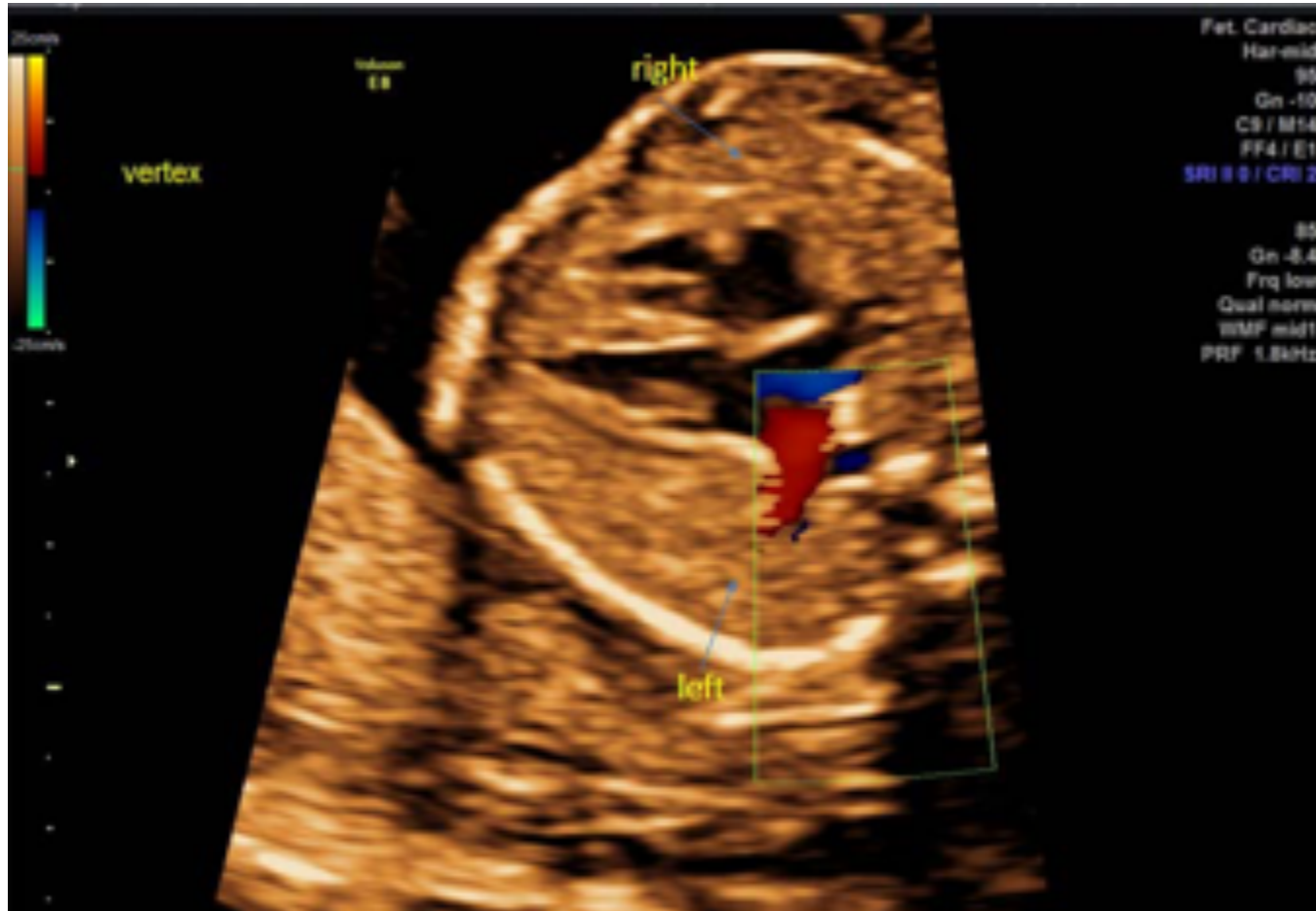

Diaphragm



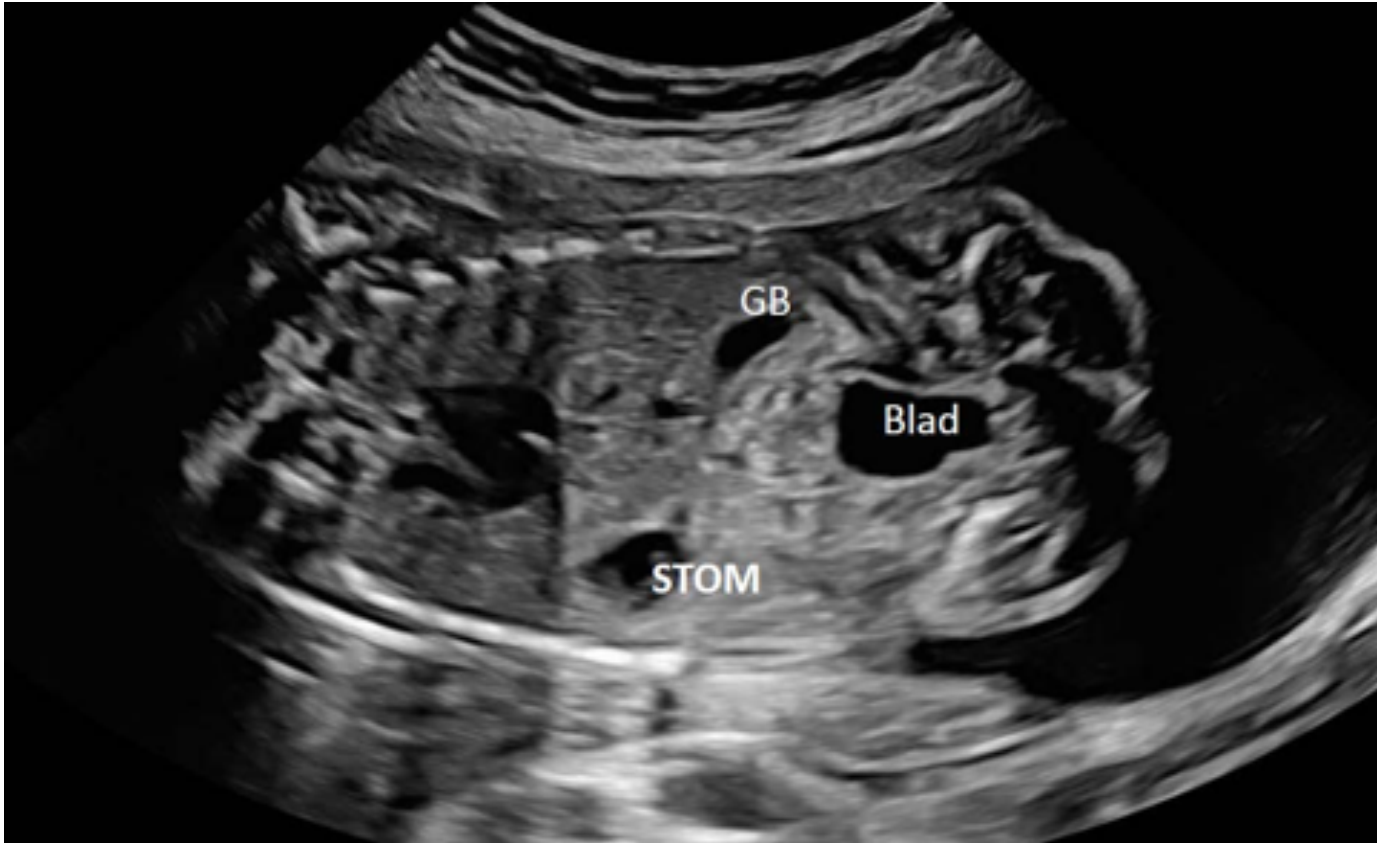

Another Diaphragm example



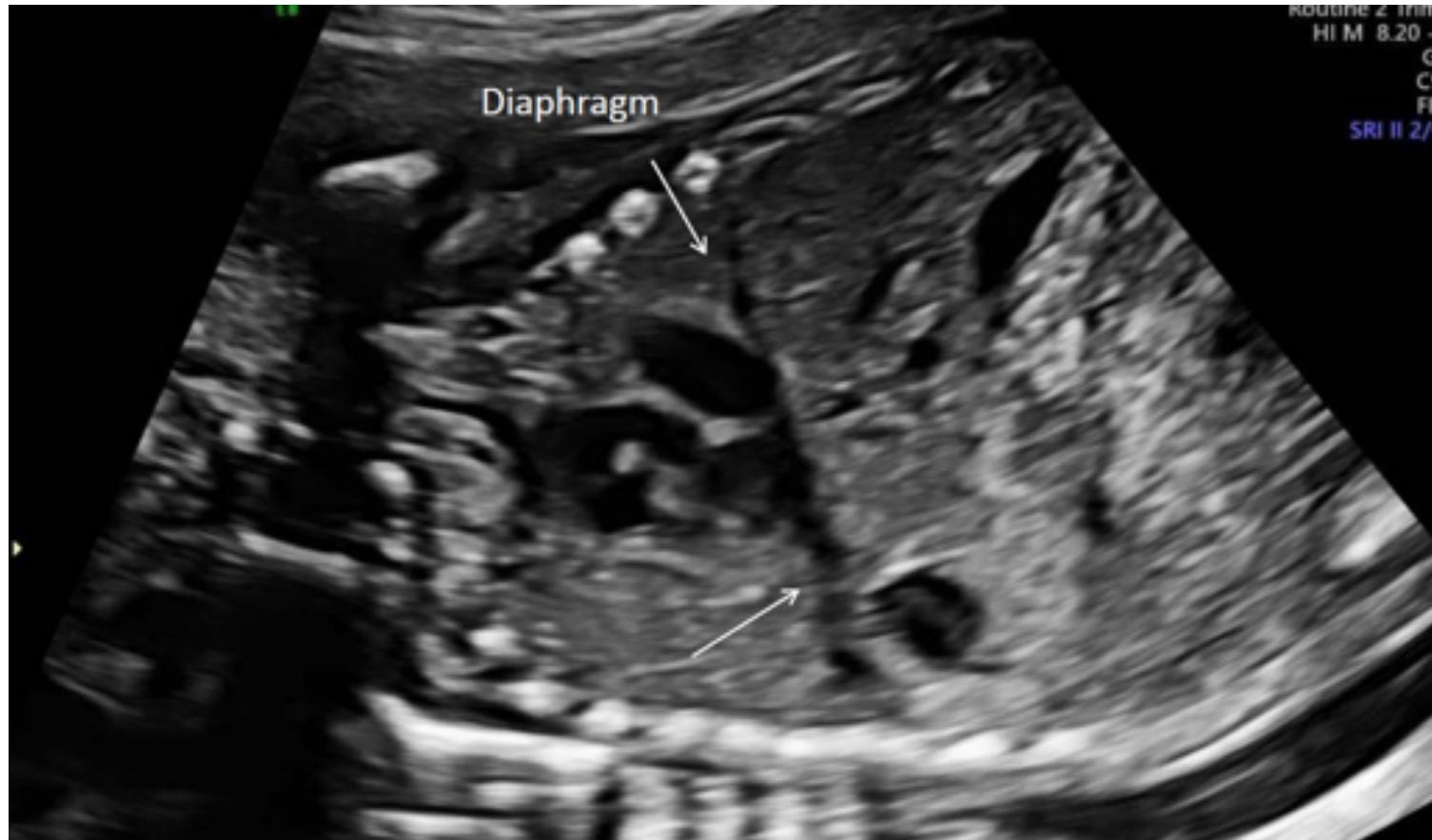

Kidneys



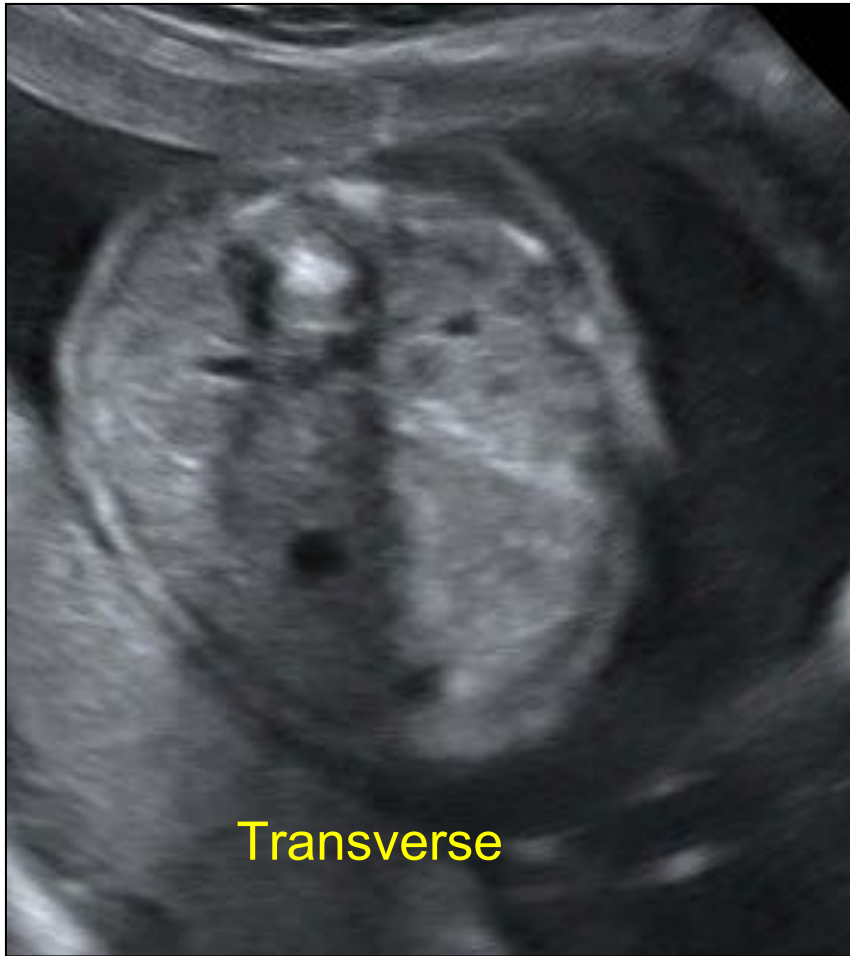

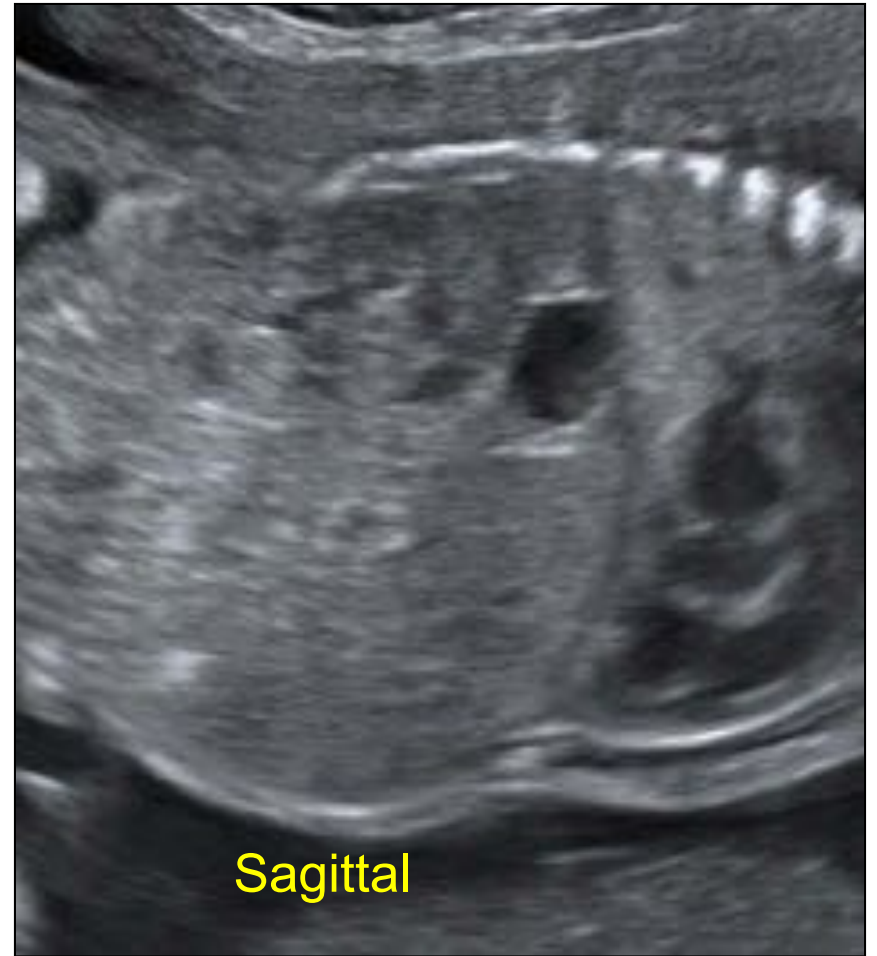

Kidneys continued examples



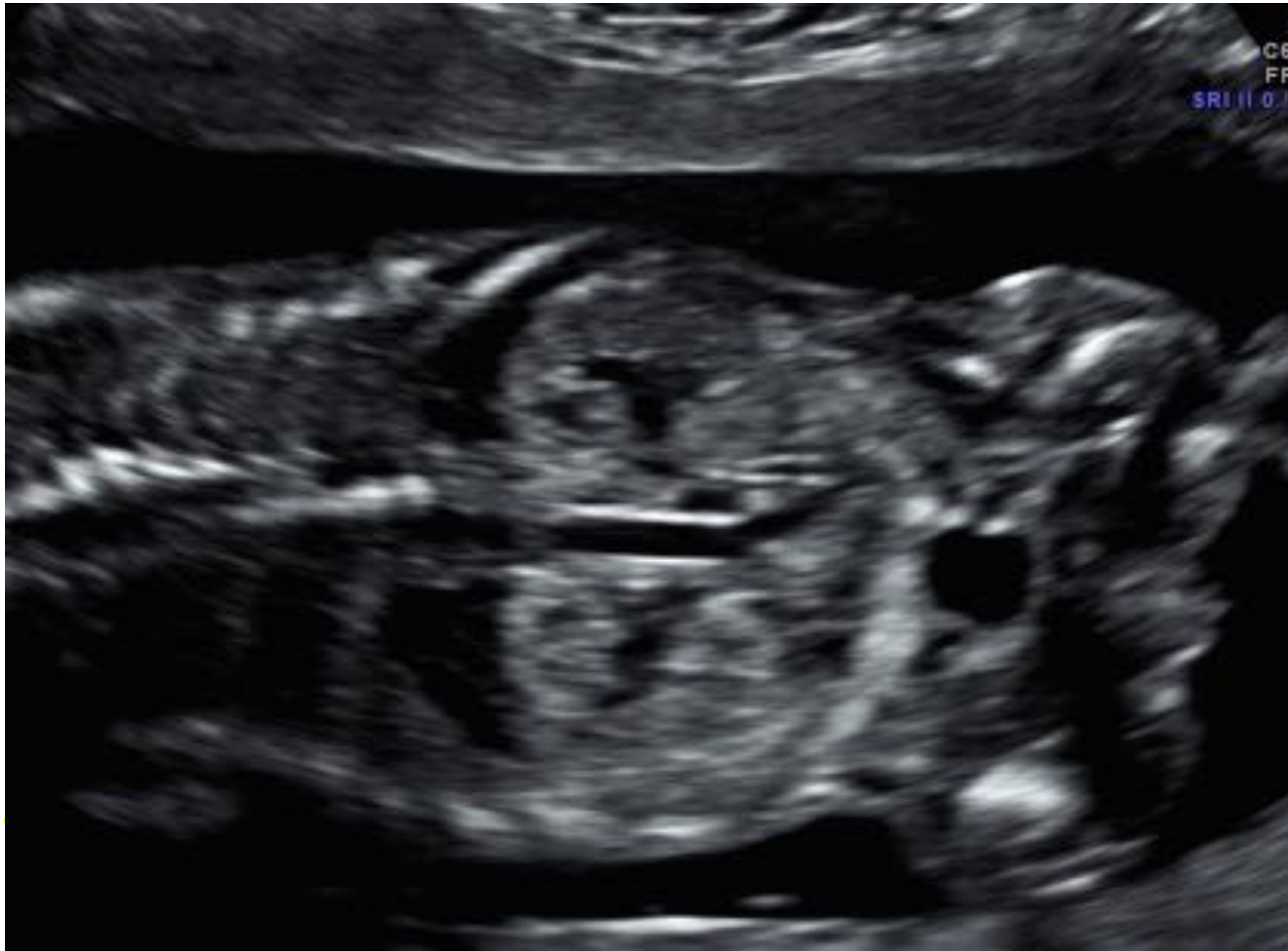

Kidneys- with renal arteries



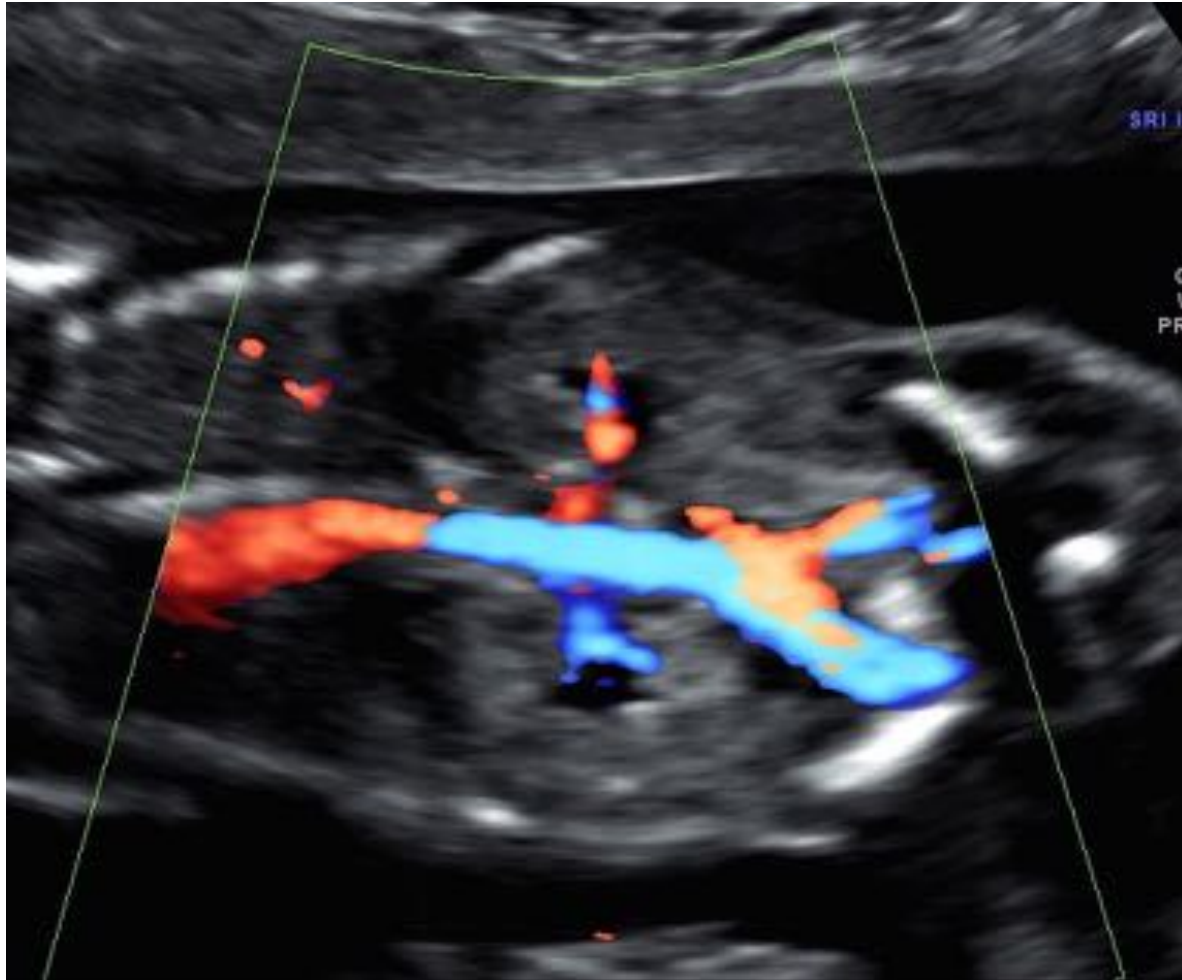

Adrenals



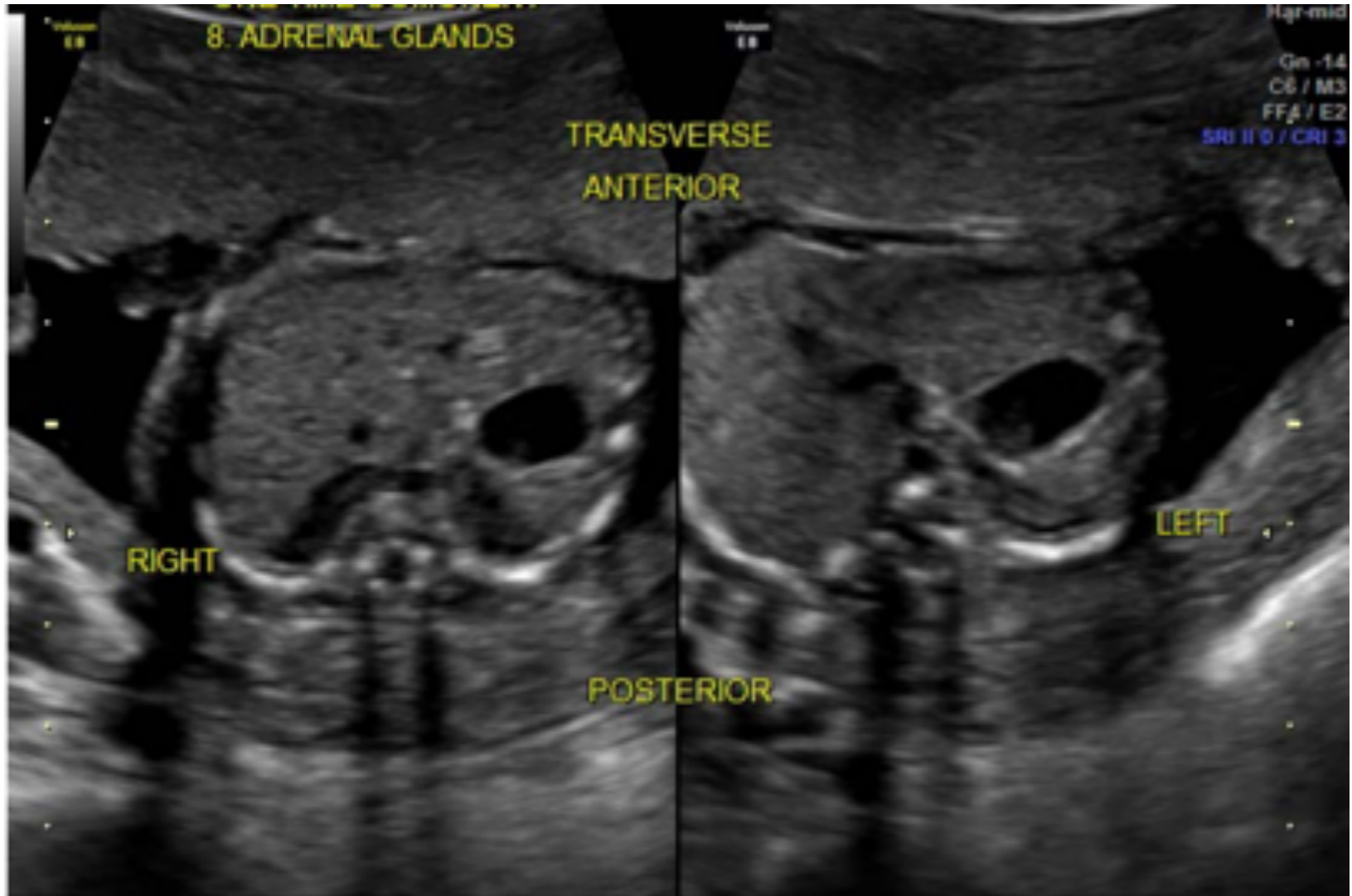

Adrenal continued example



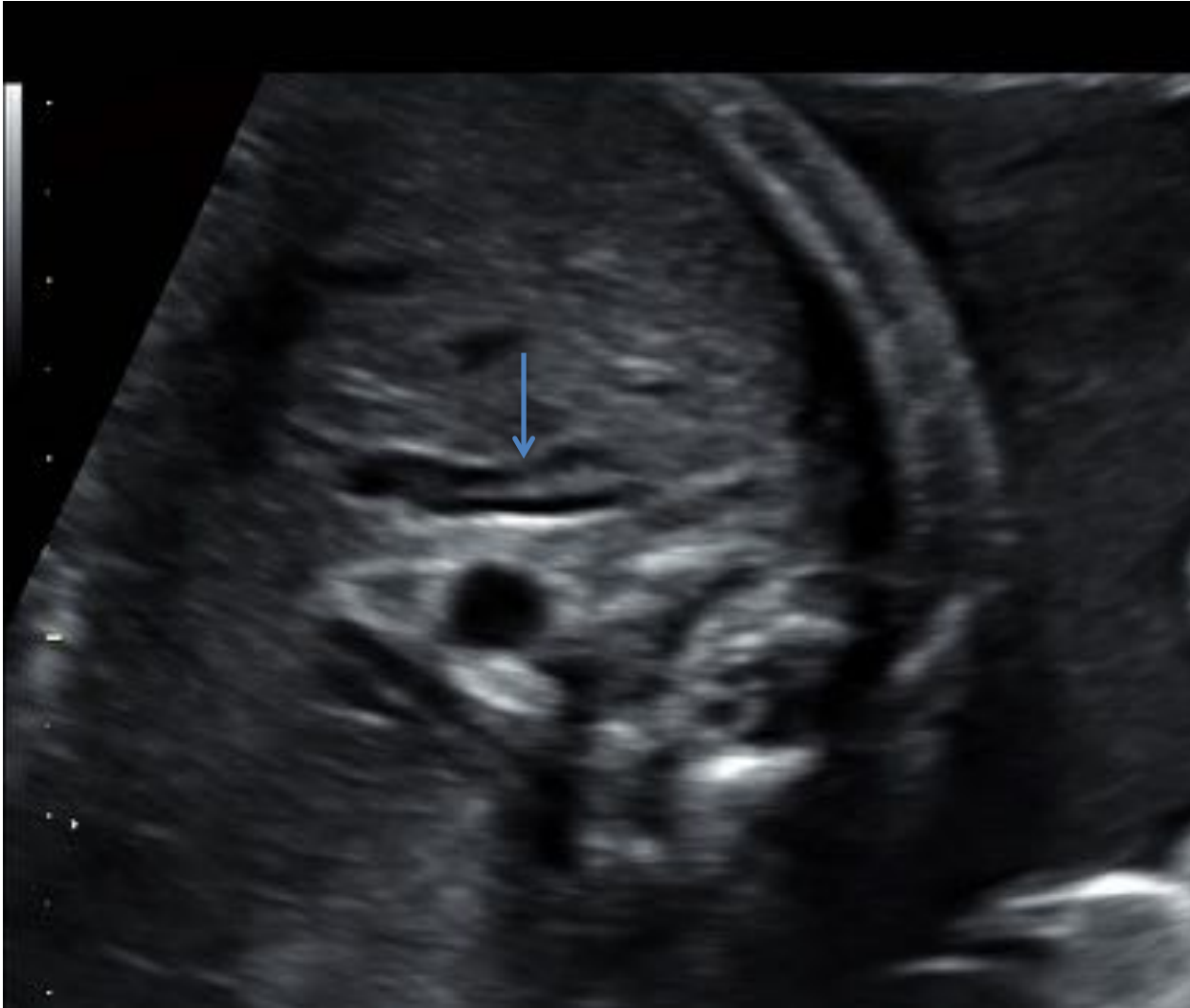

Spleen



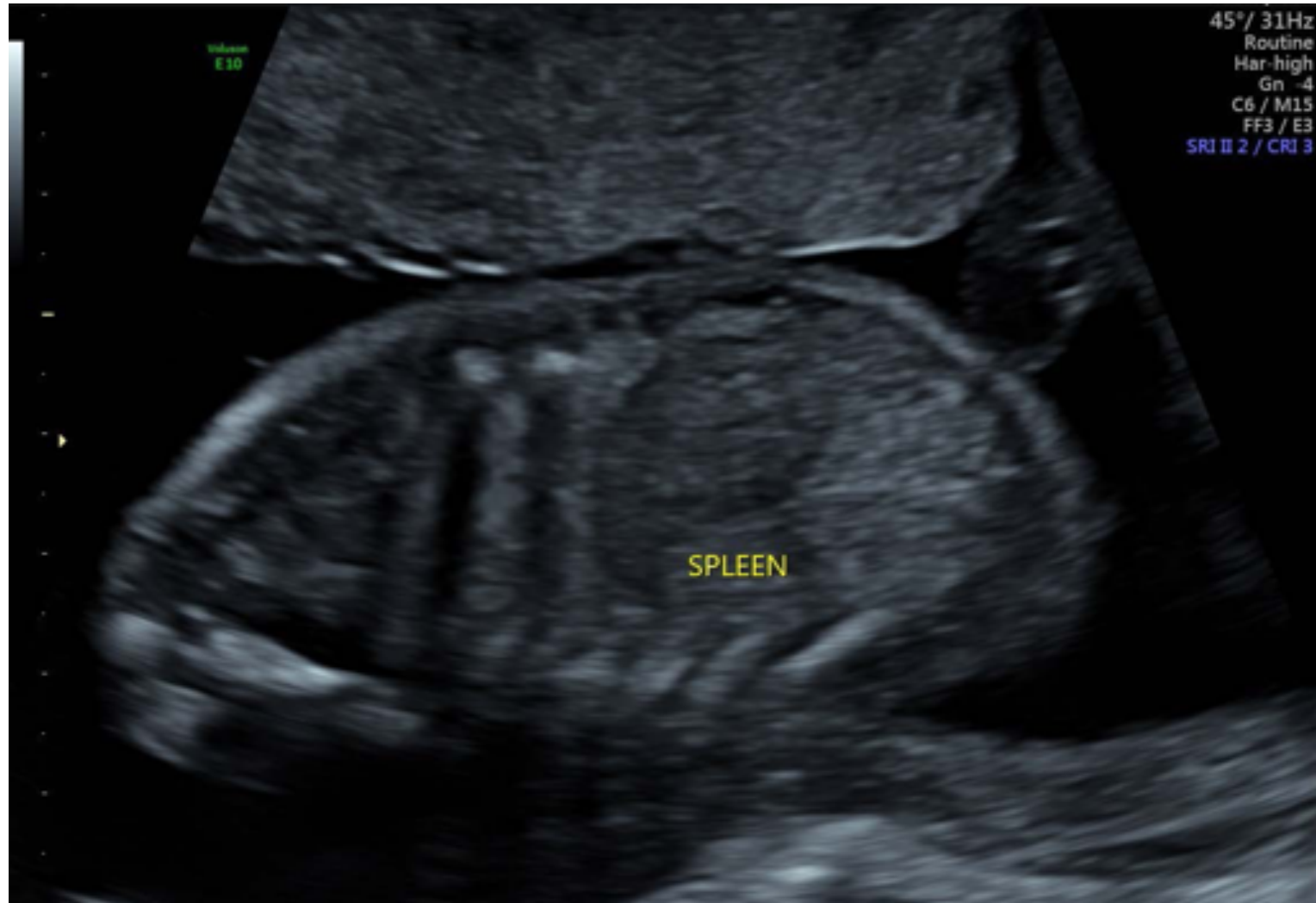

Liver



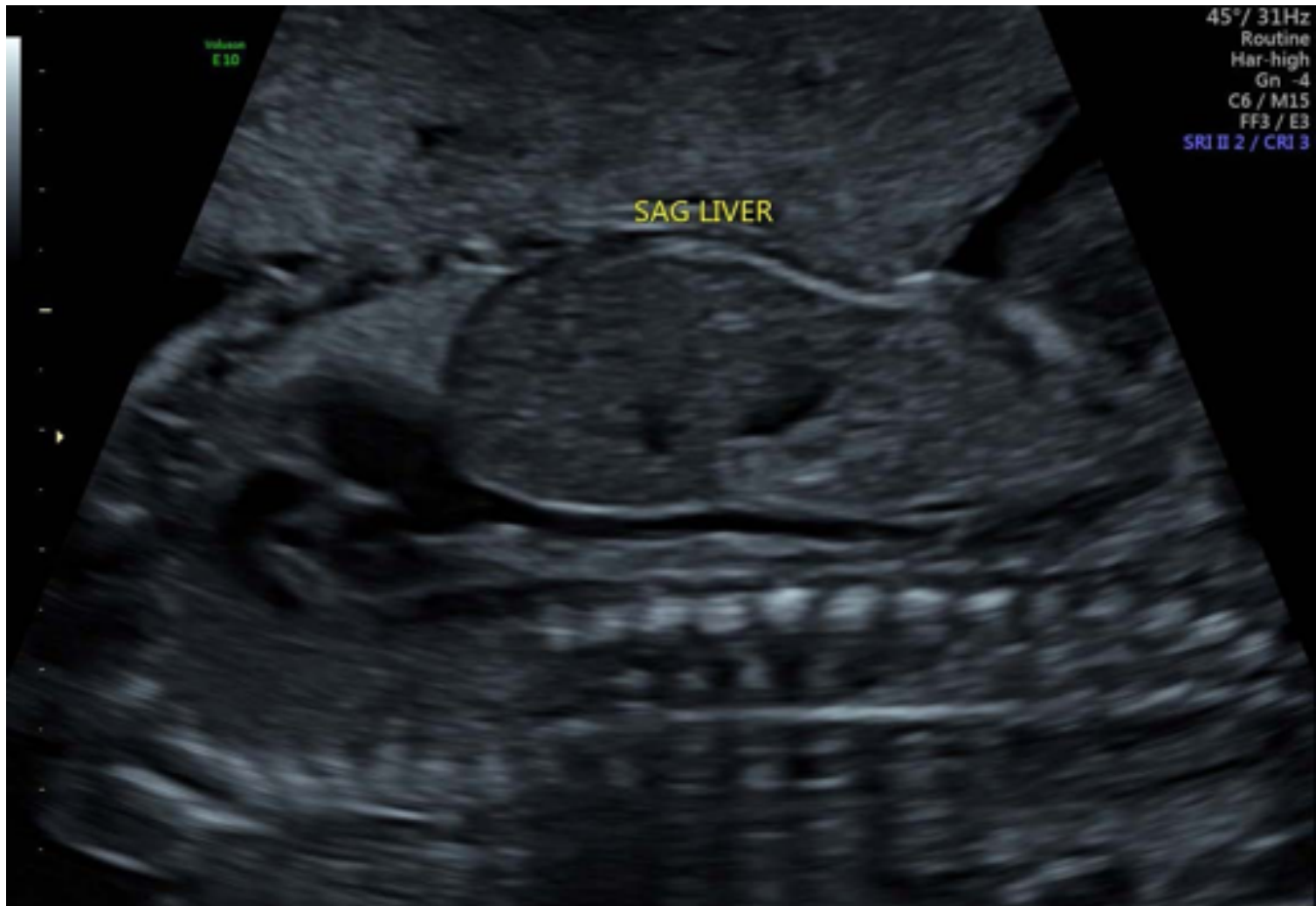

Liver, Umbilical Vein and Stomach



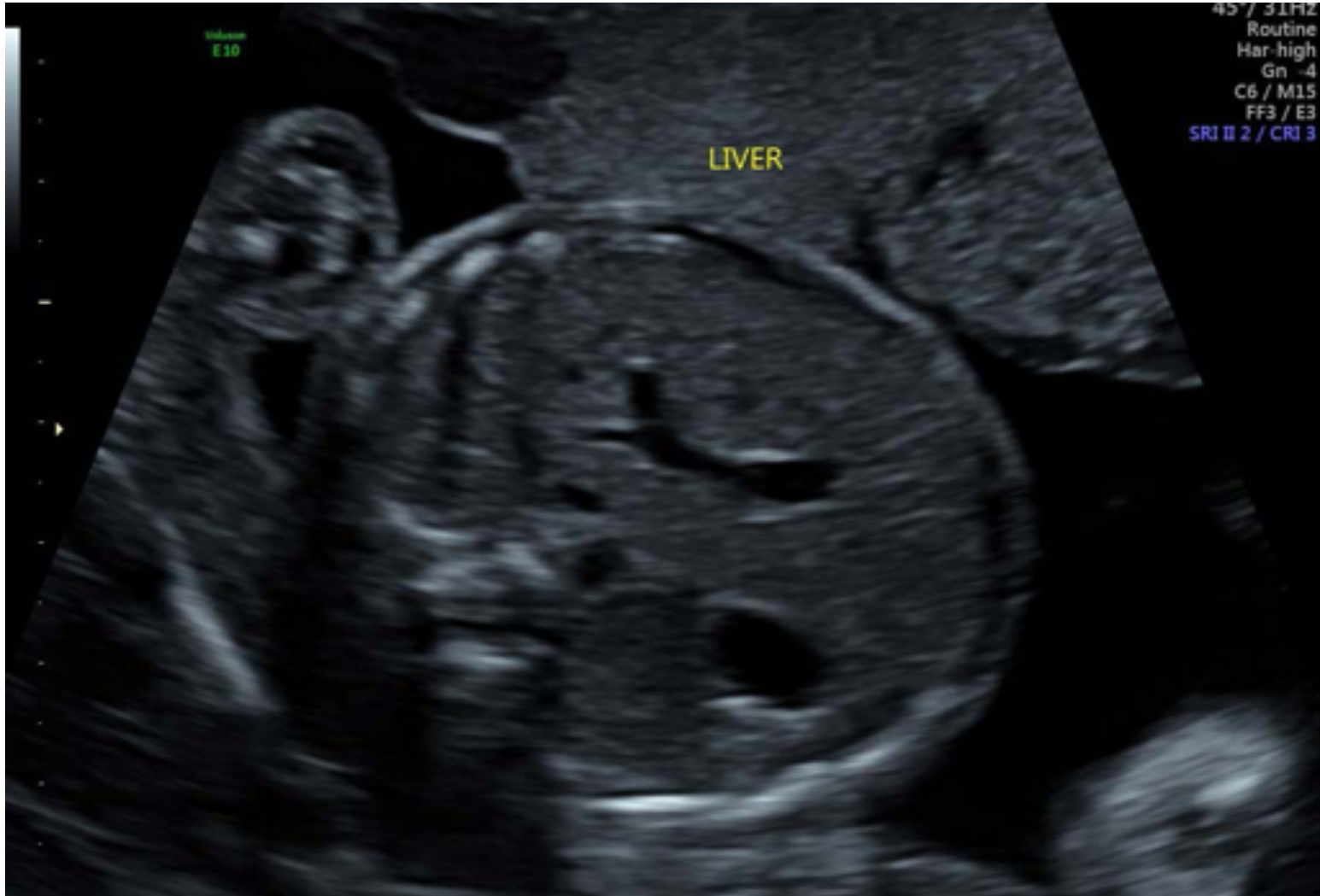

Bladder, 3VC



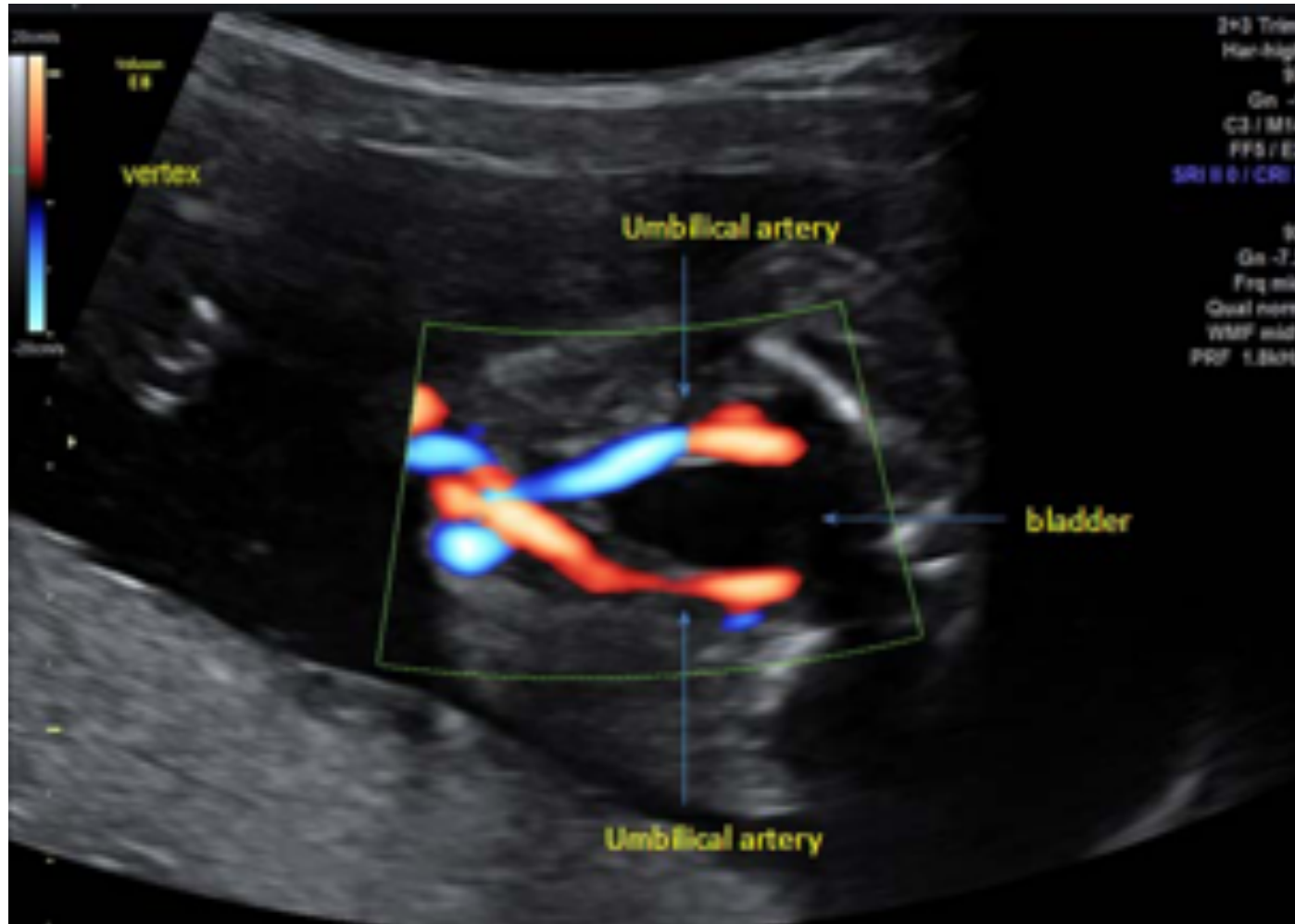

Abdominal Cord Insertion



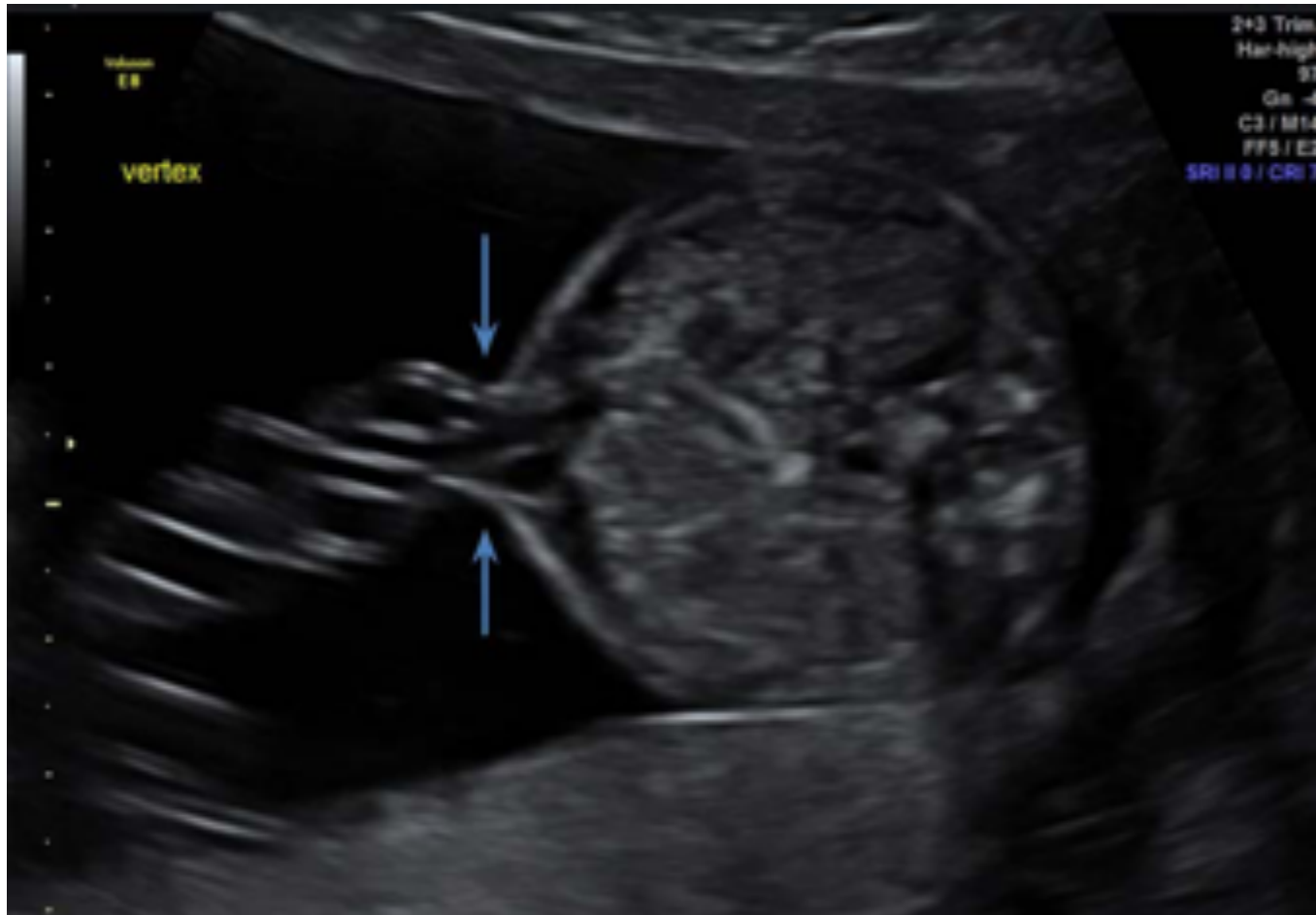

FHR M-mode



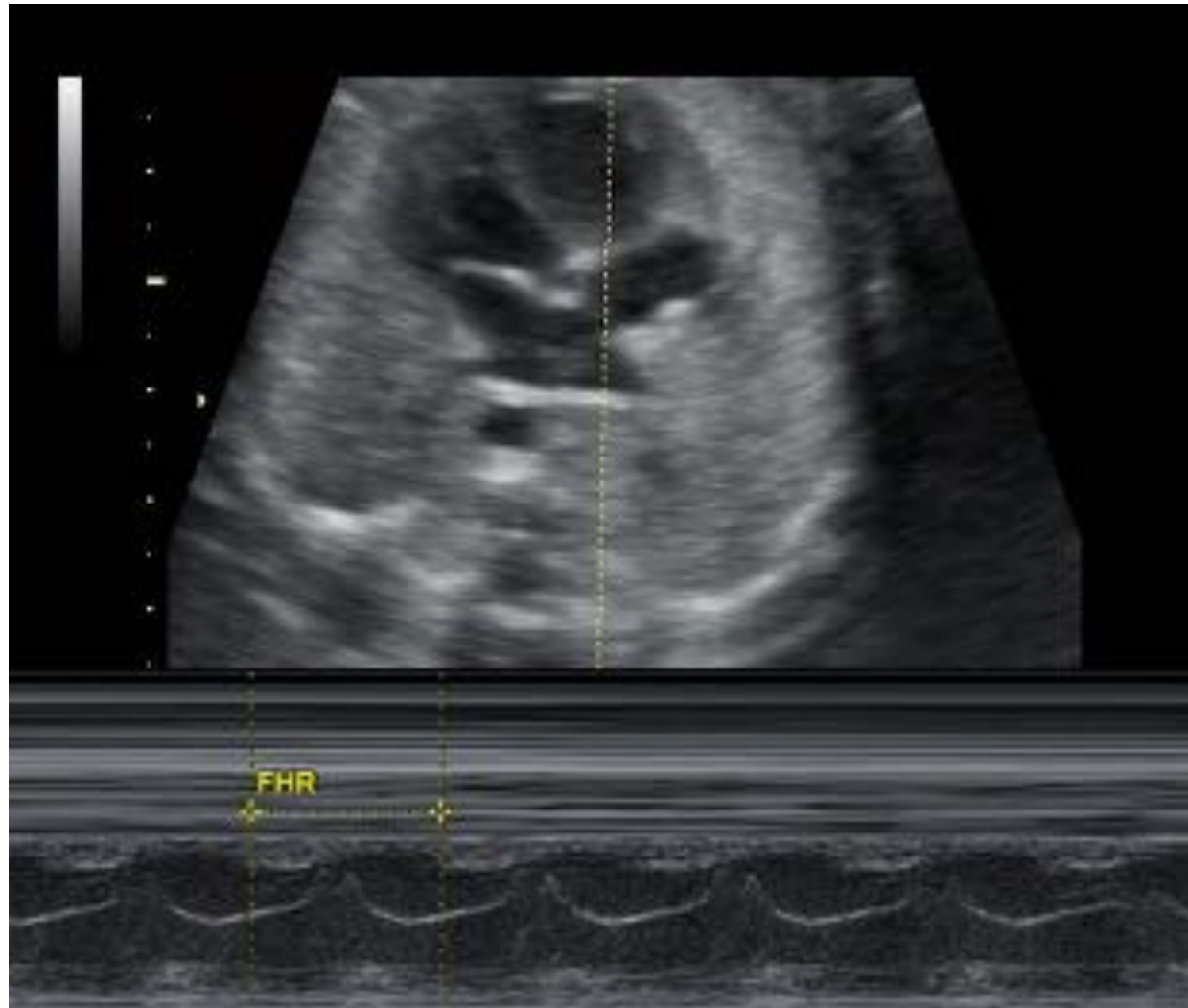

4 Chamber heart



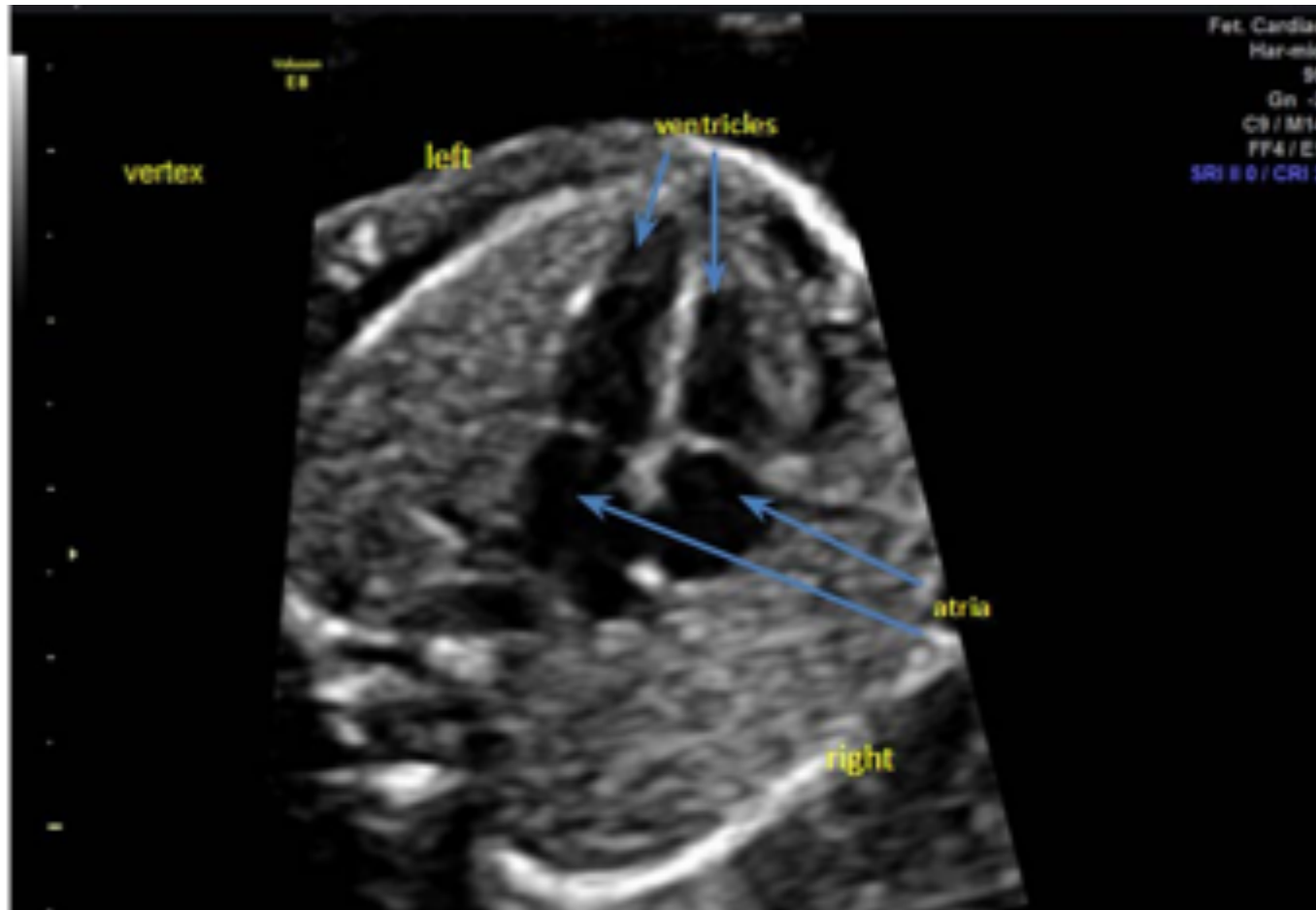

4 Chamber heart



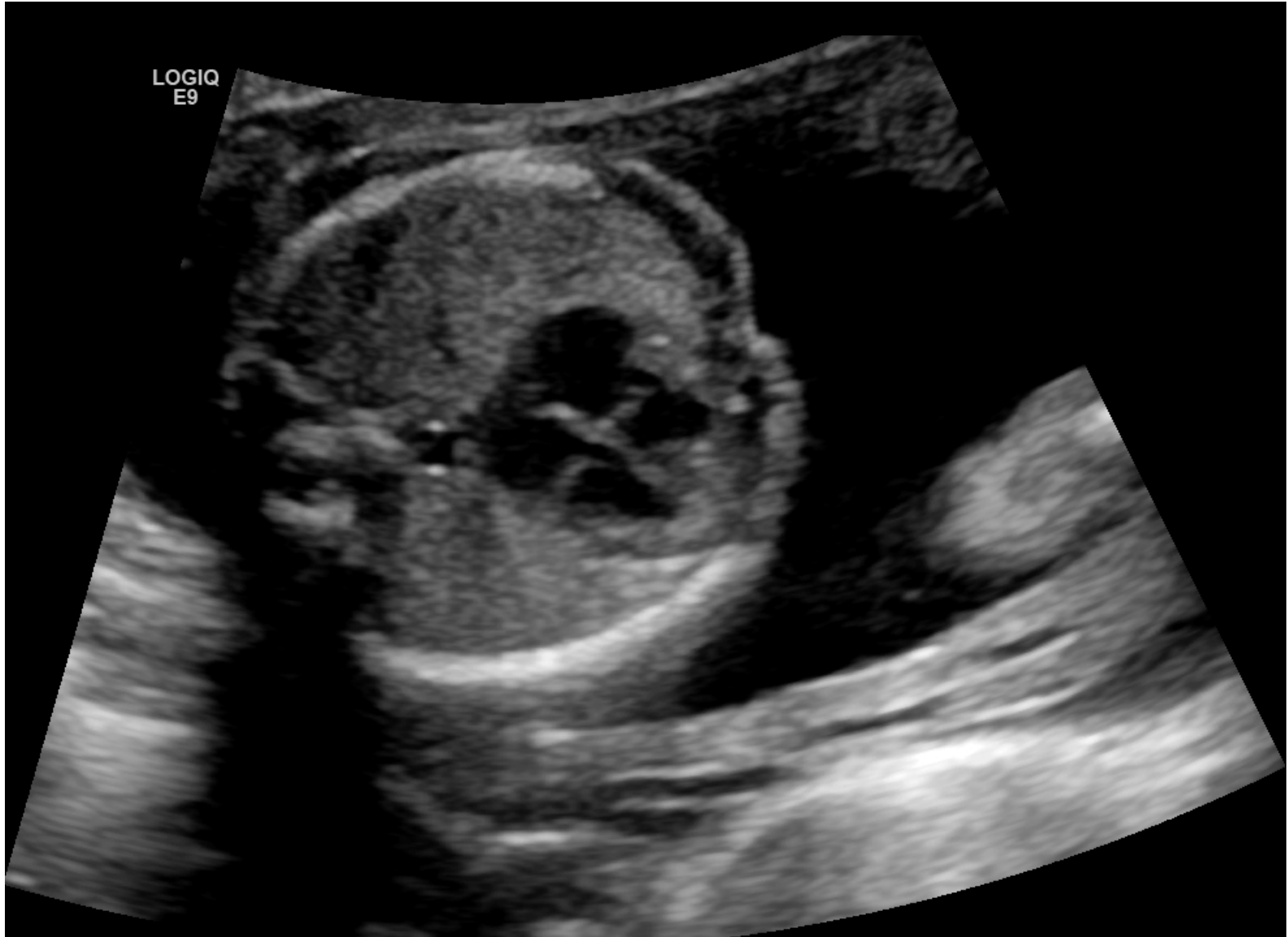

Ductal Arch View



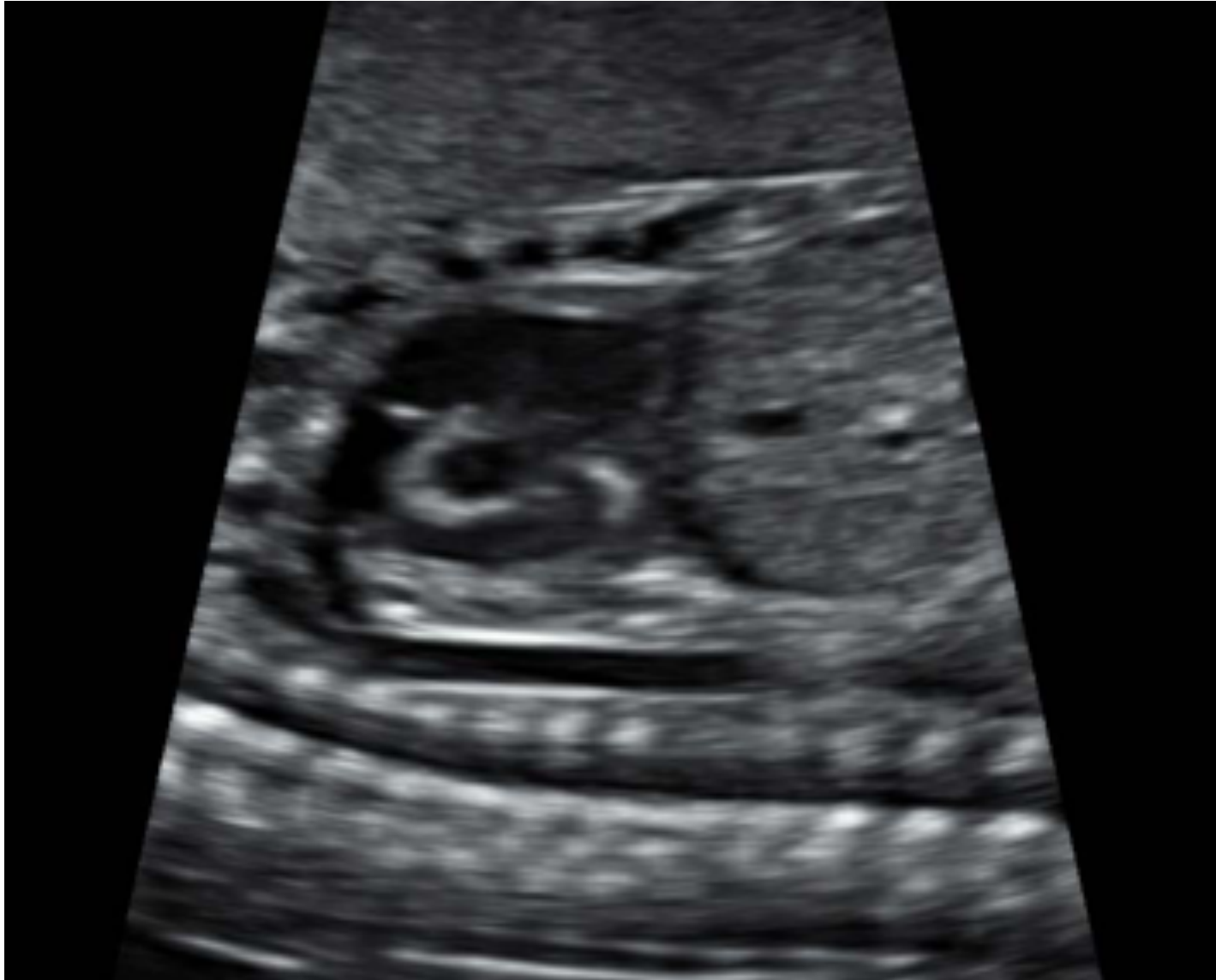

RVOT short axis



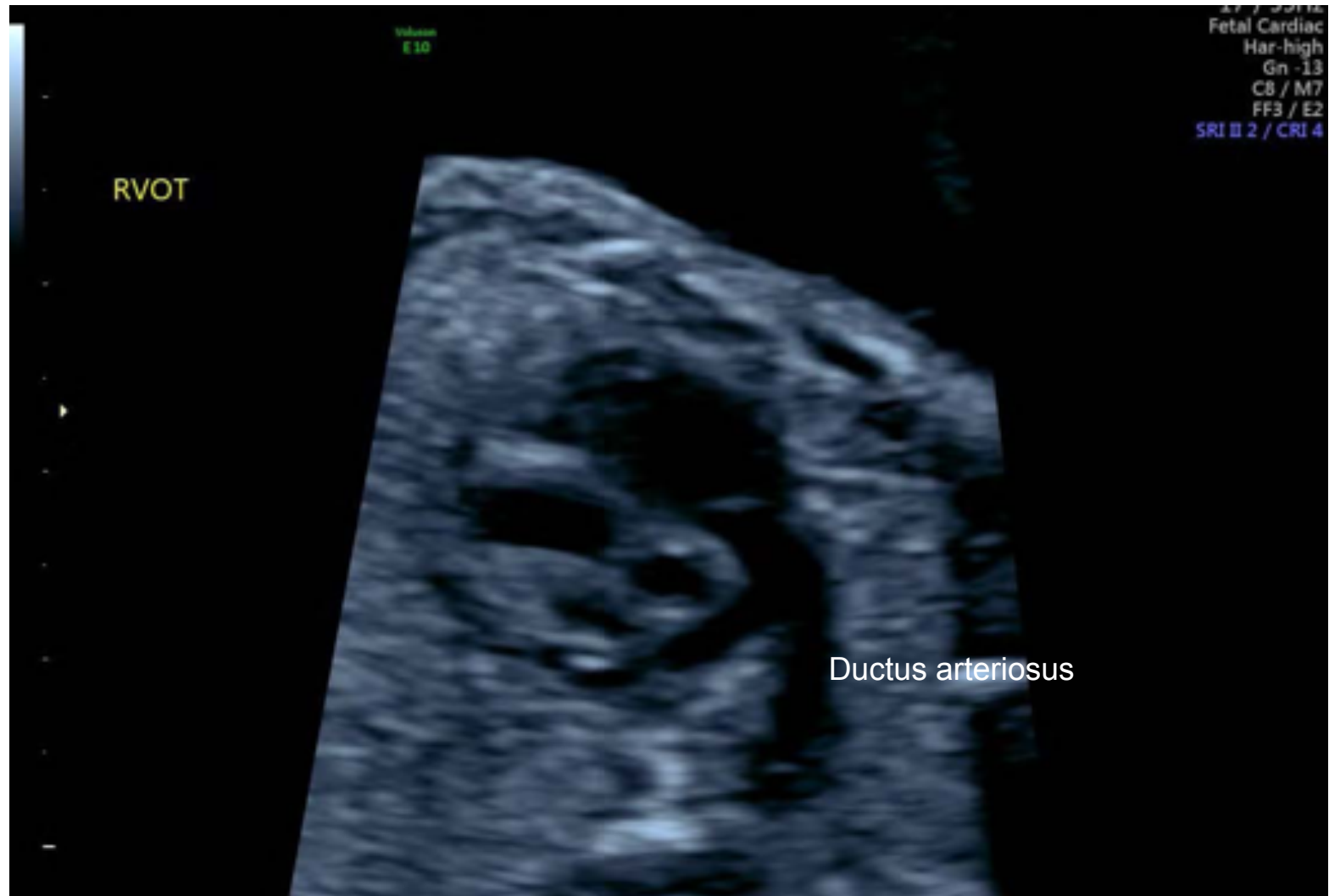

LVOT



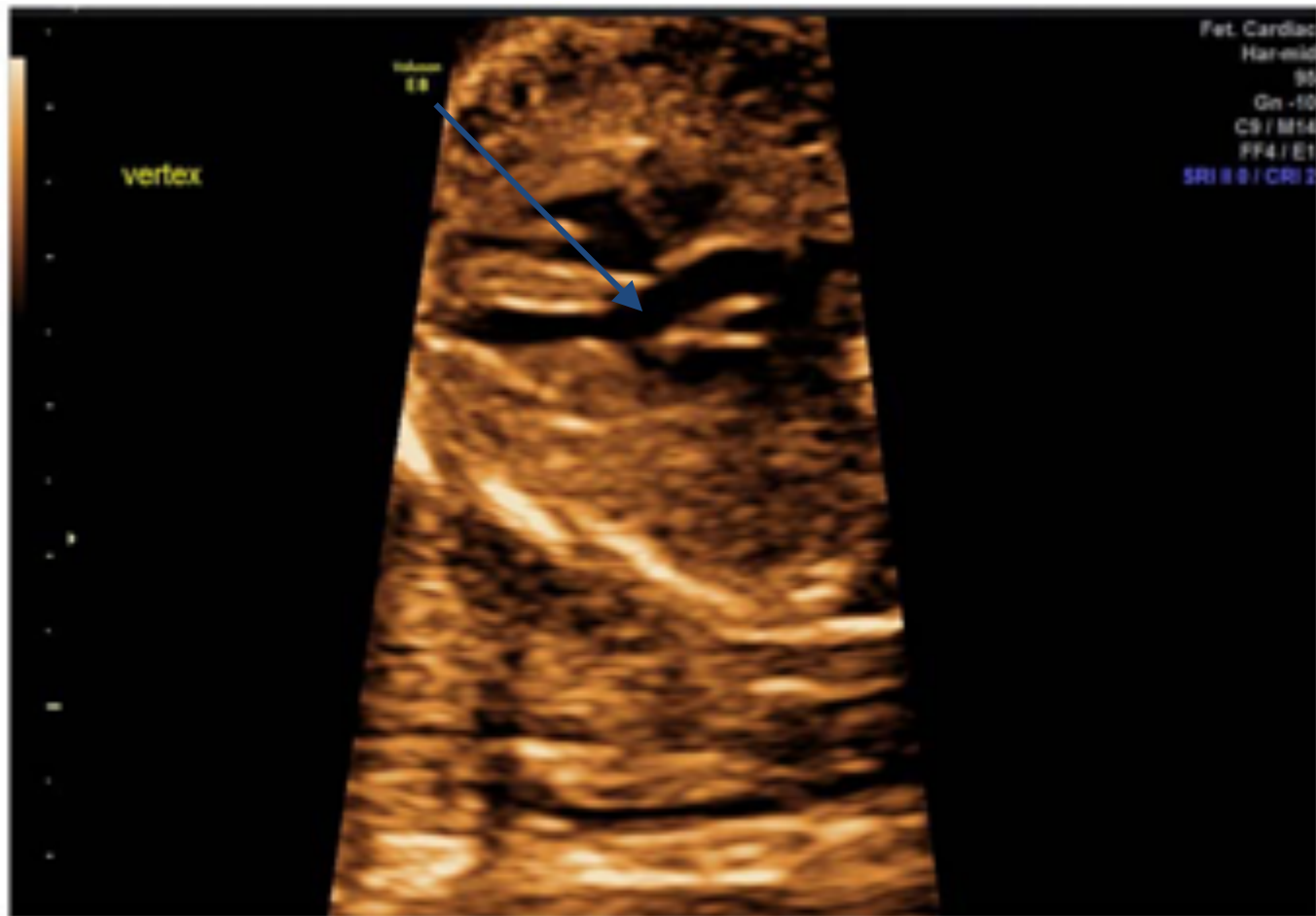

Aortic arch



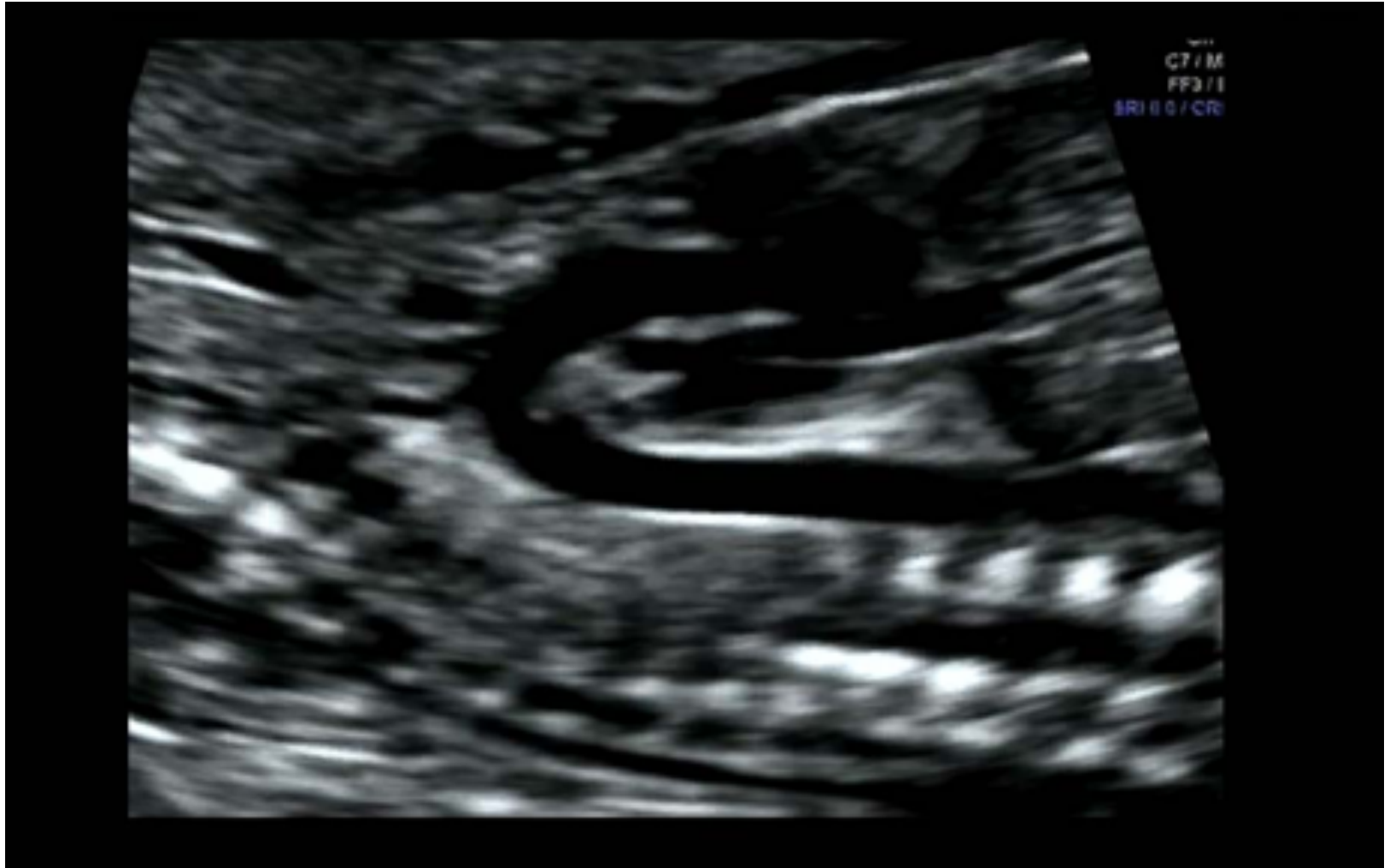

IVC/SVC



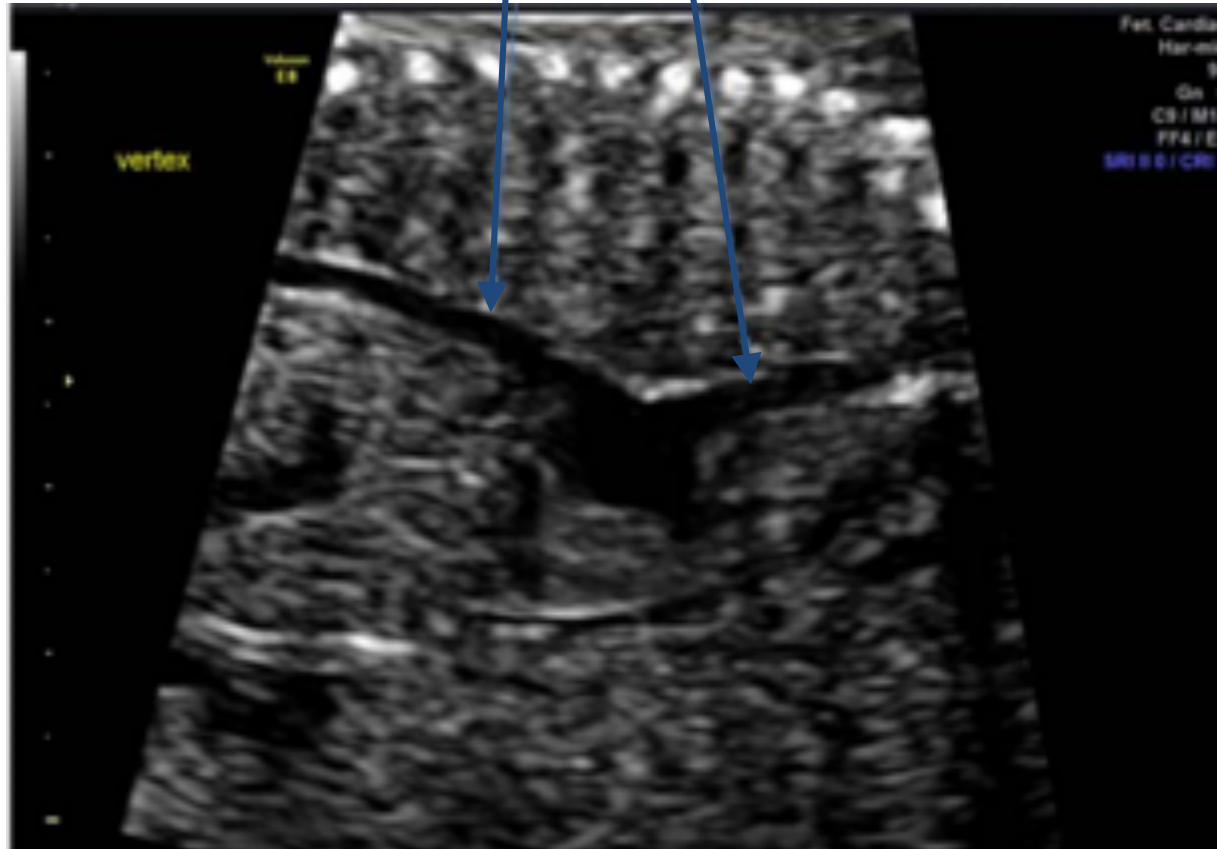

Another example IVC/SVC



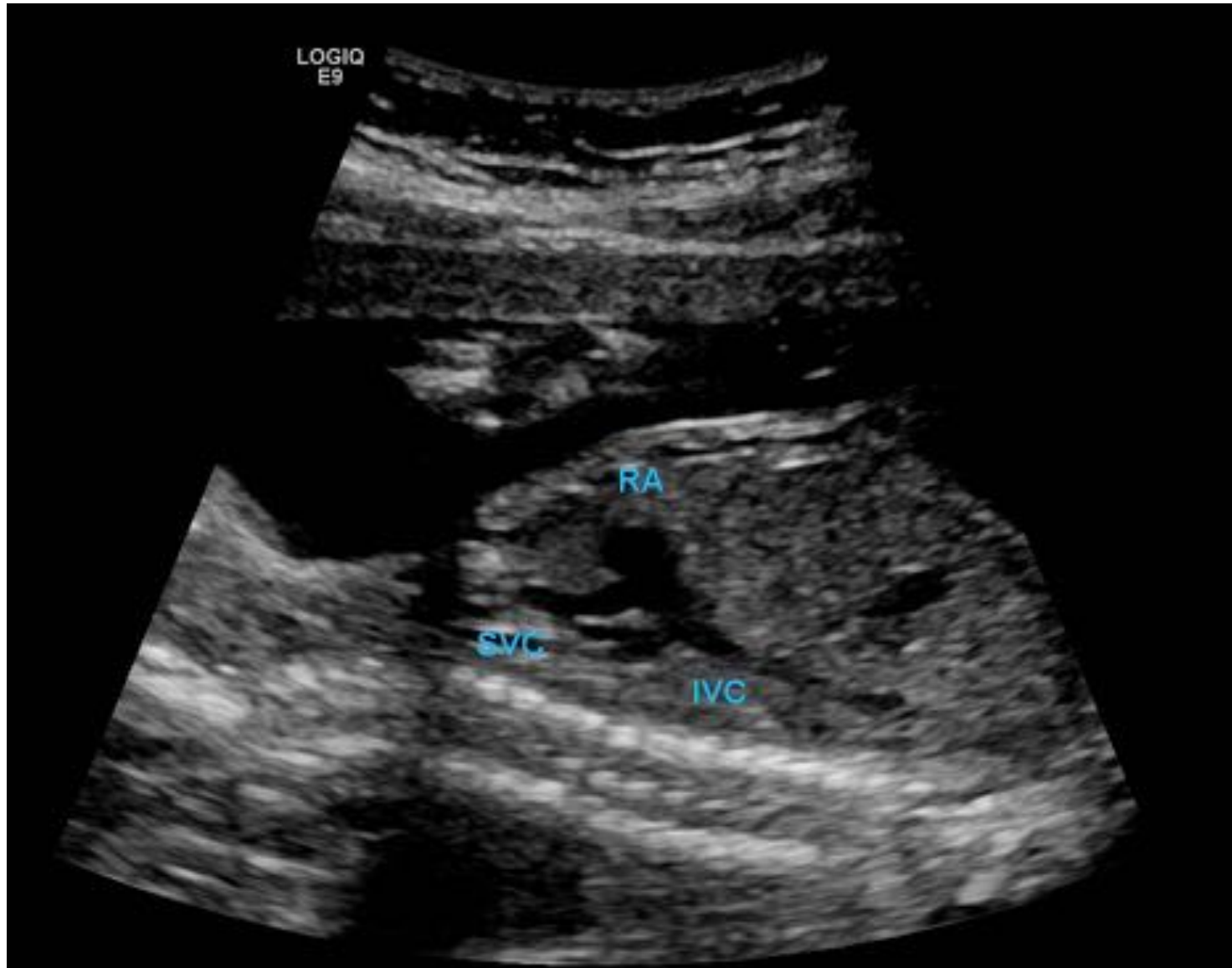

3VV



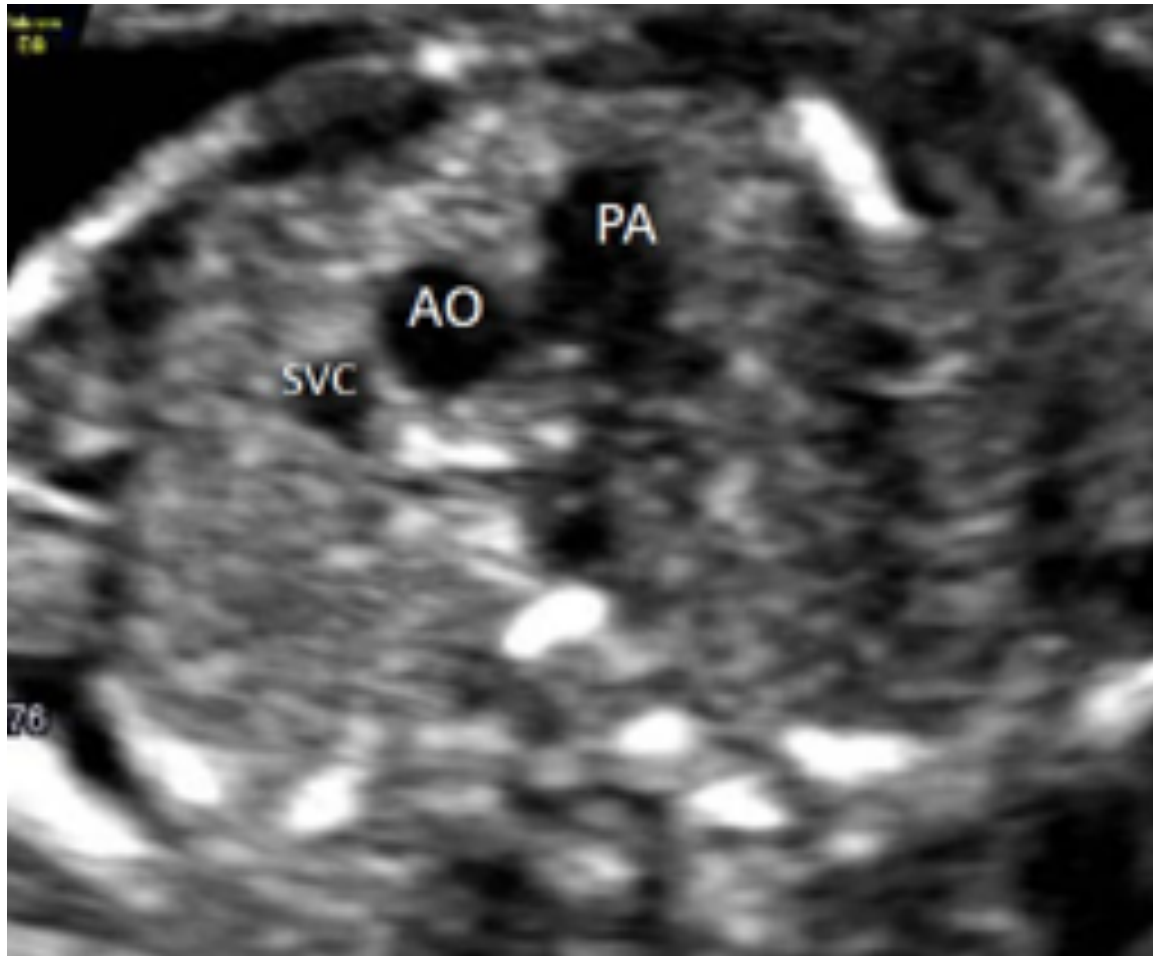

Another example 3VV



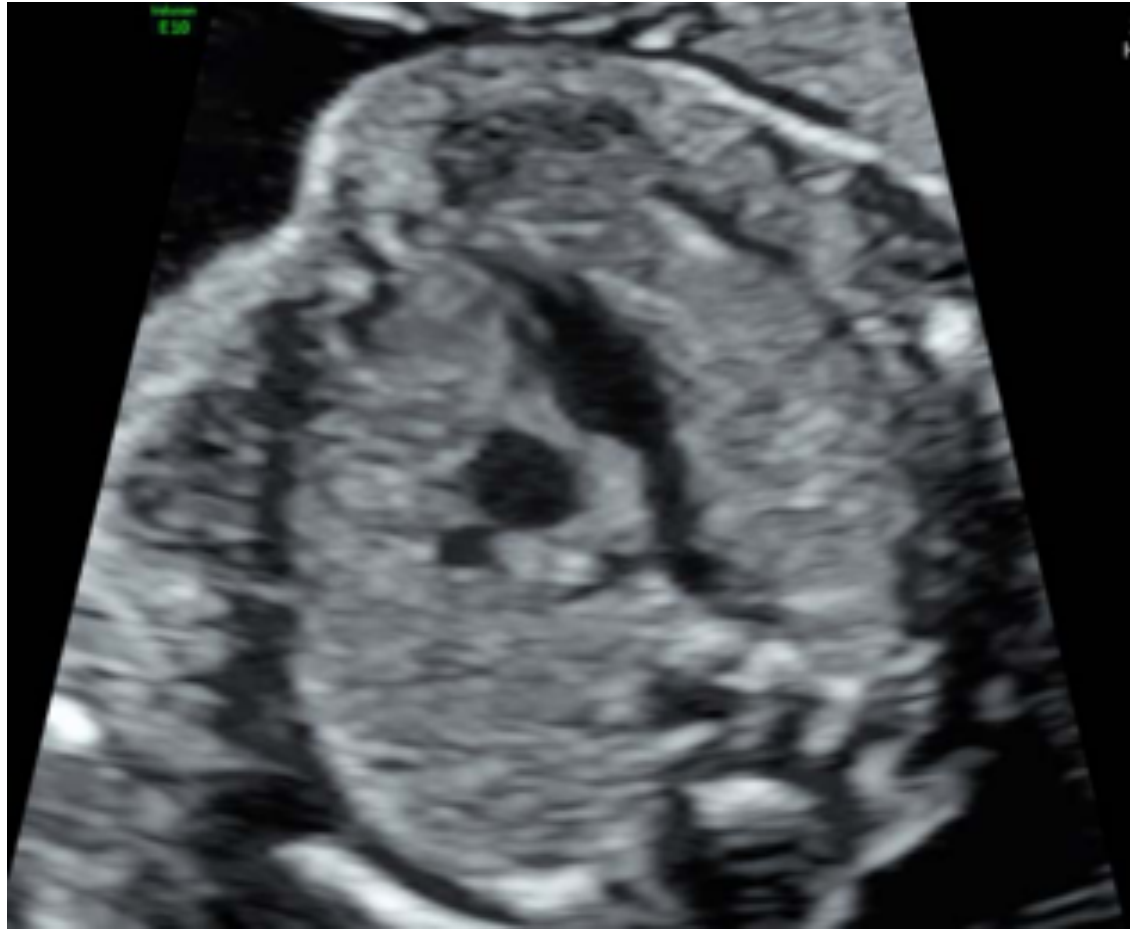

3V trachea view



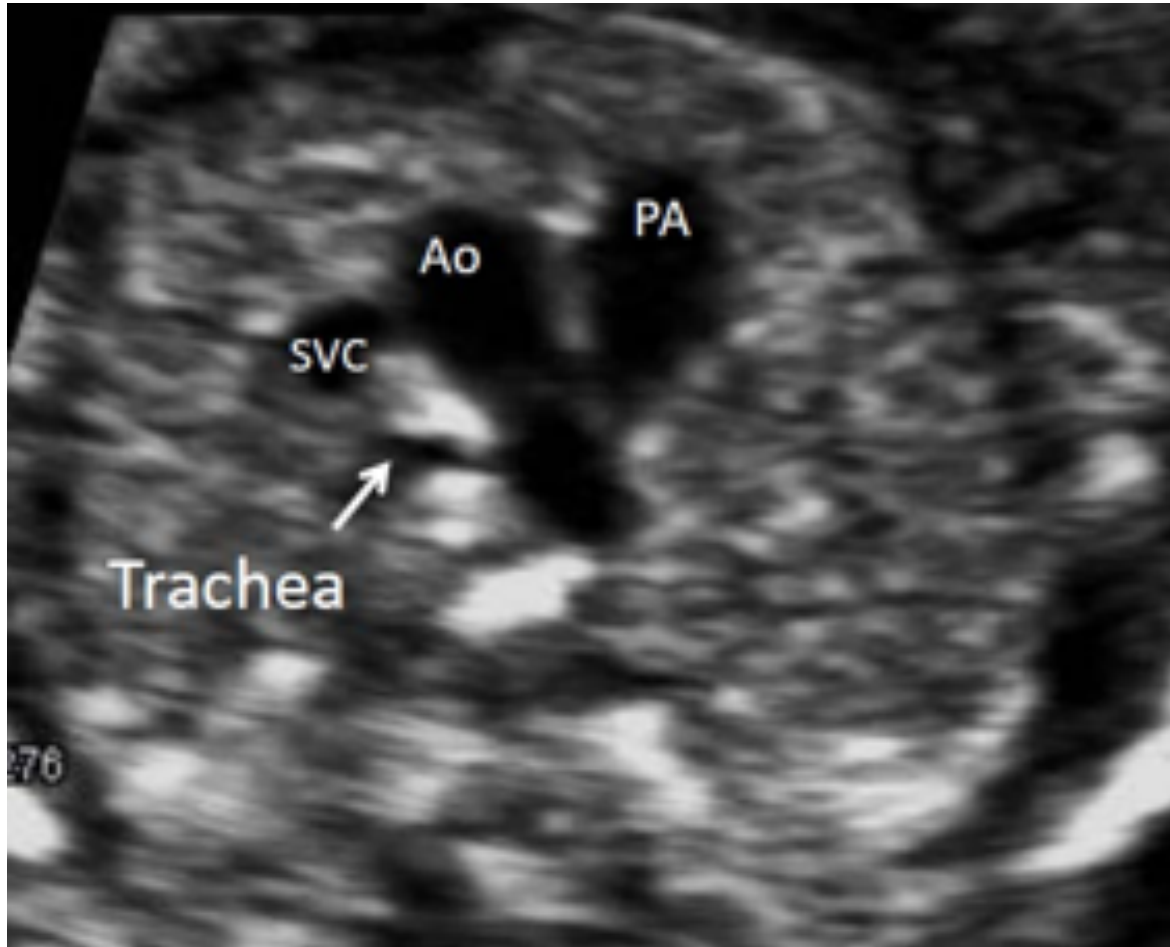

Another example 3V trachea view



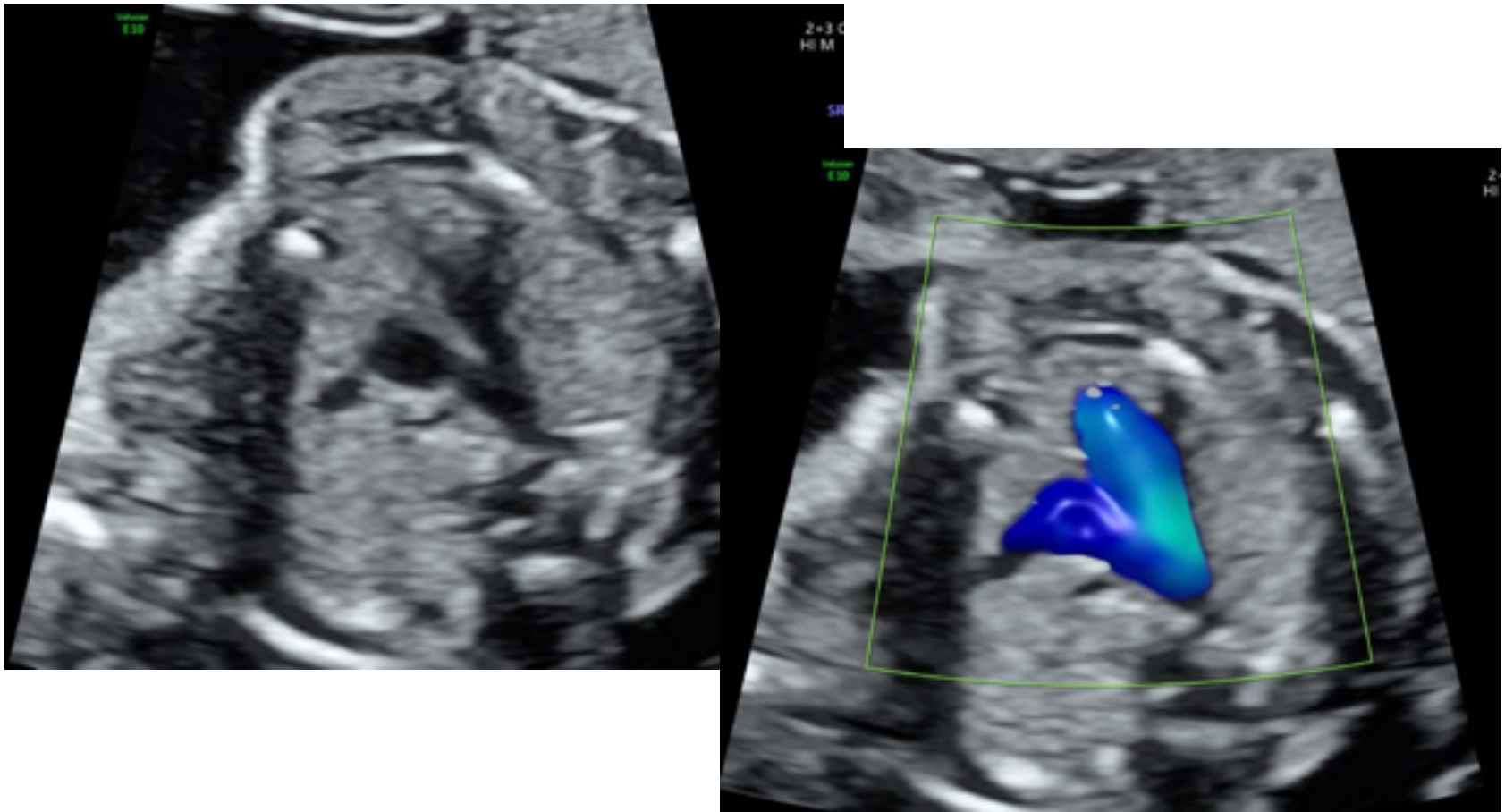

Transverse spine



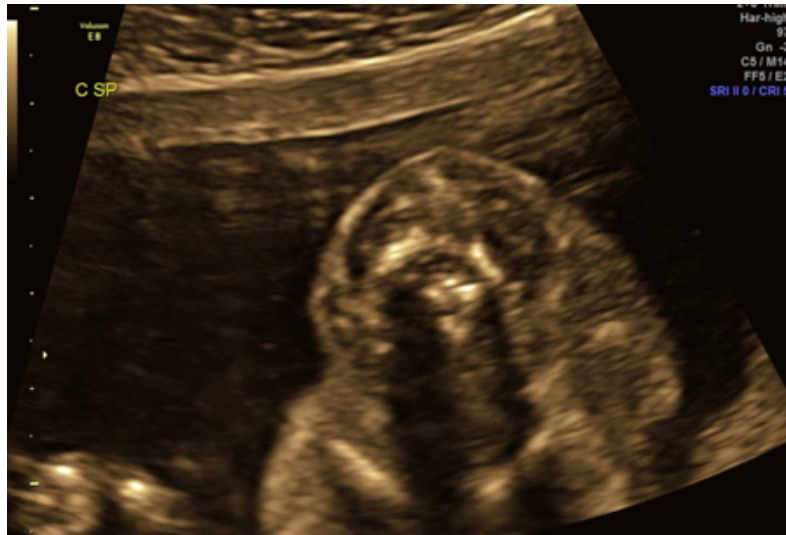

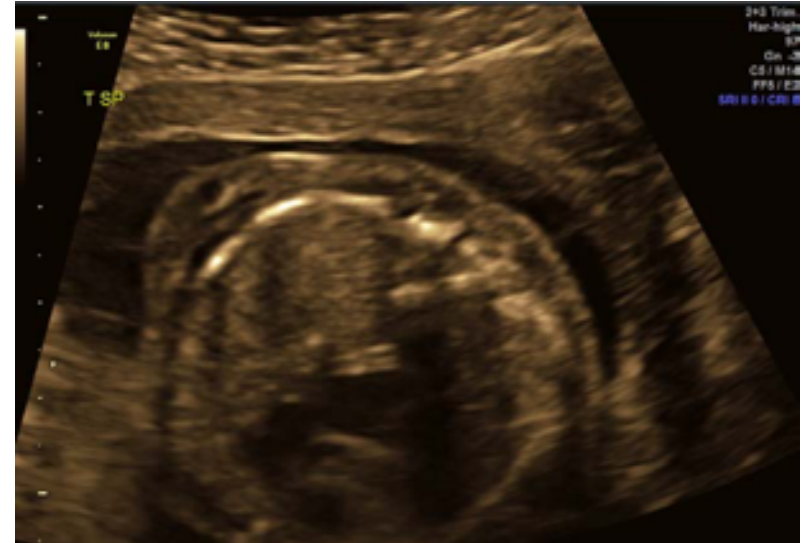

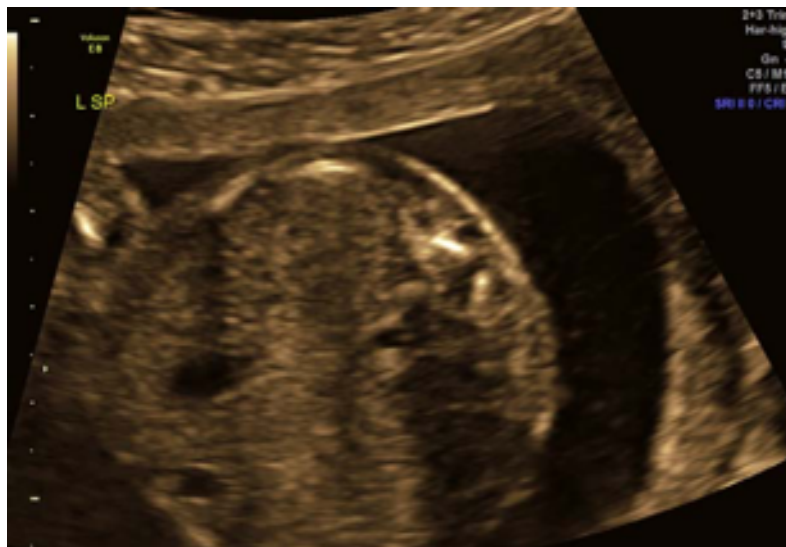

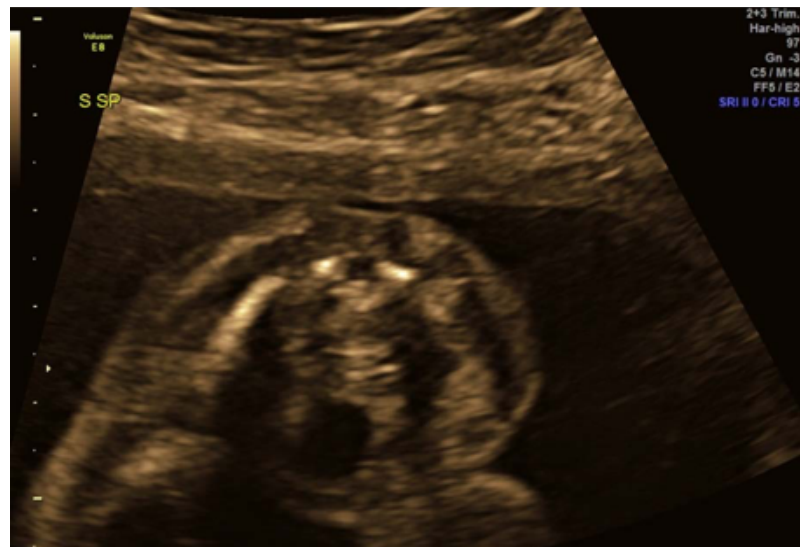

Long Spine



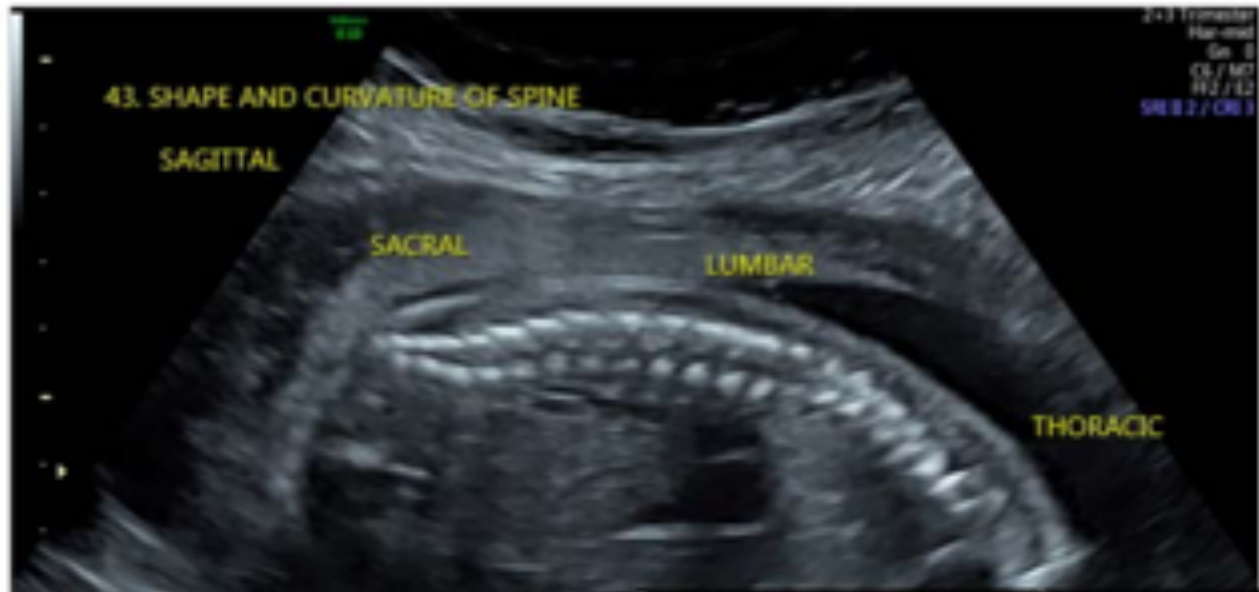

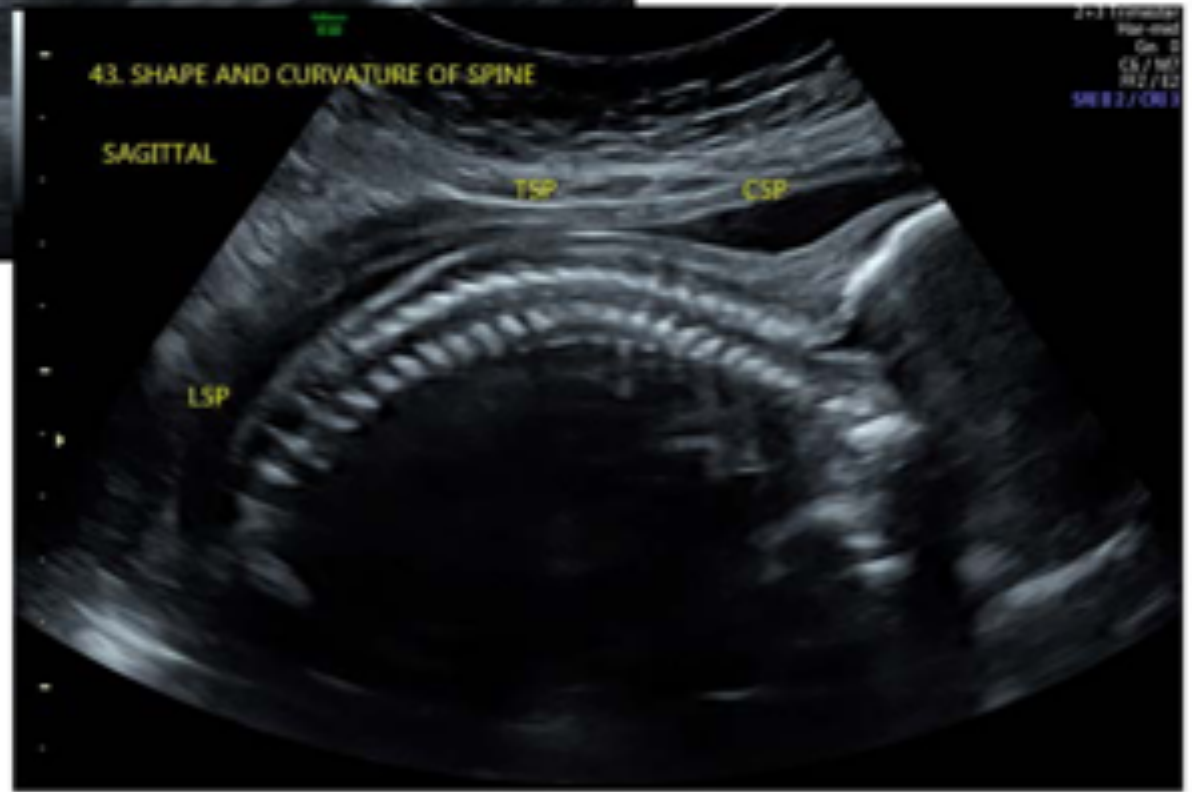

Example coronal lower spine



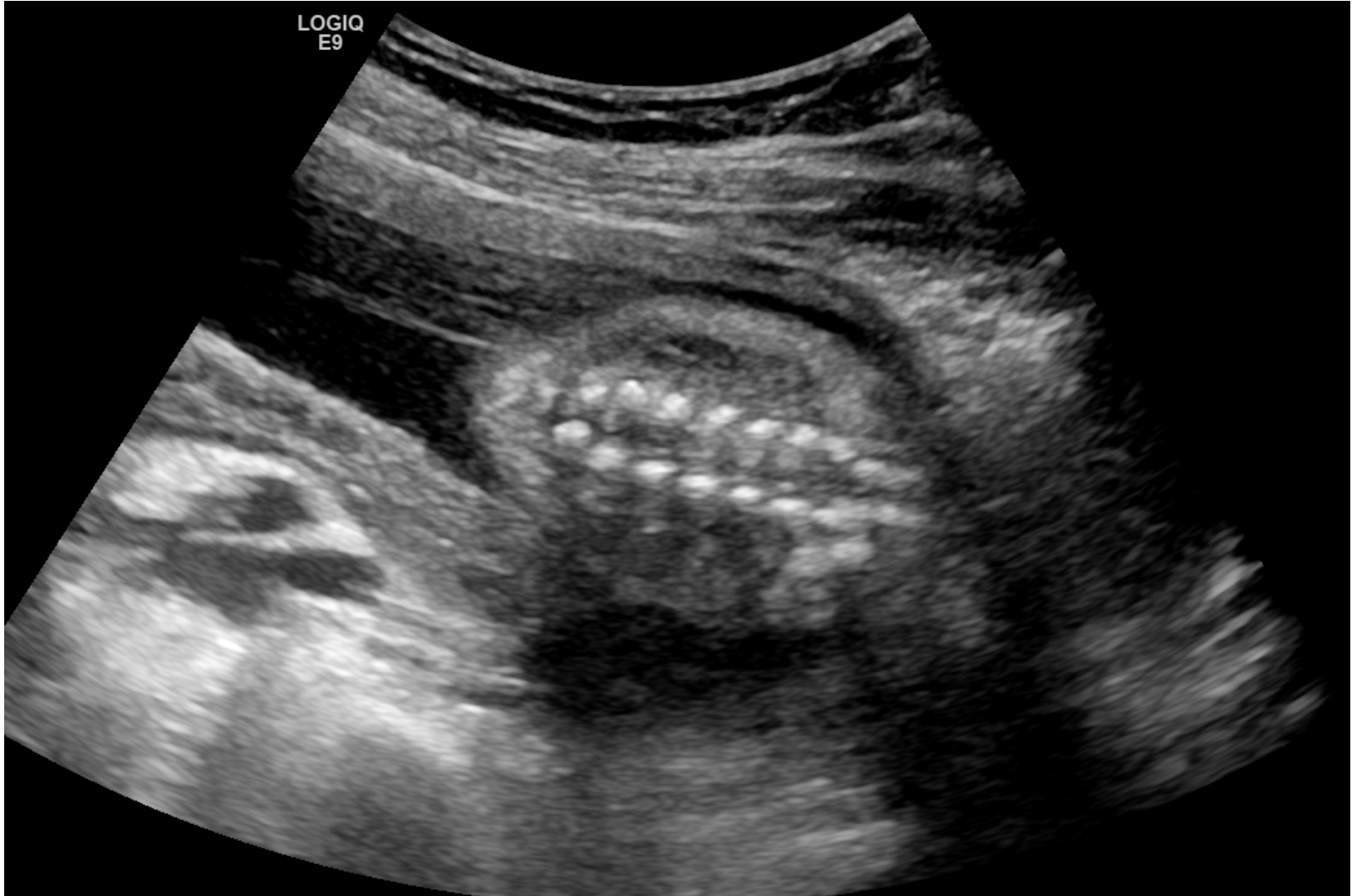

Humerus



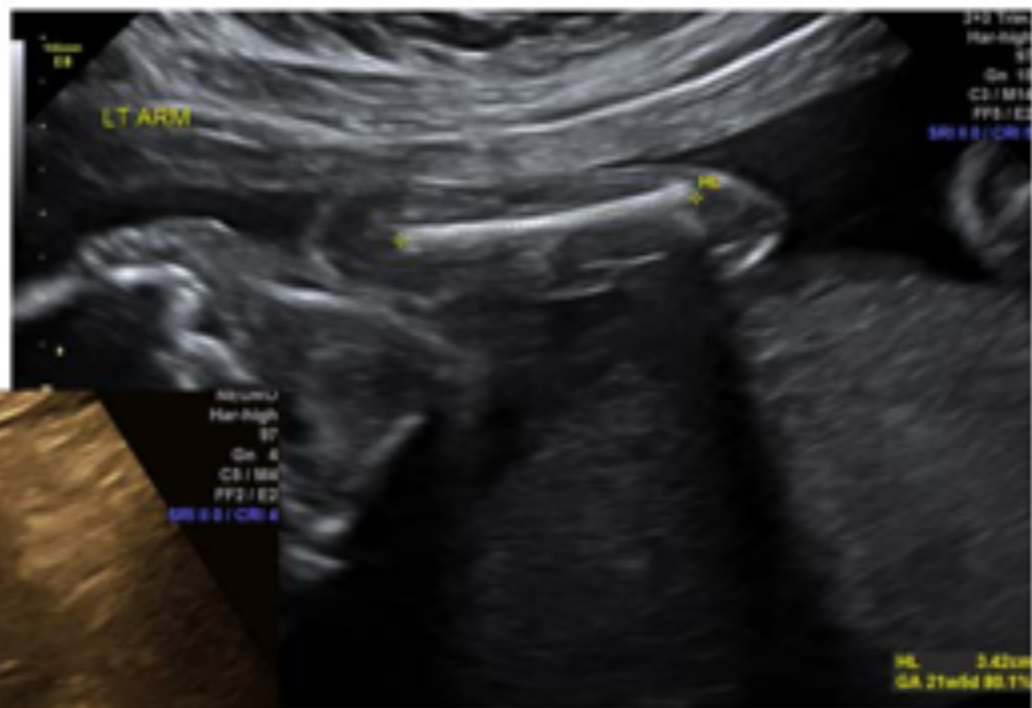

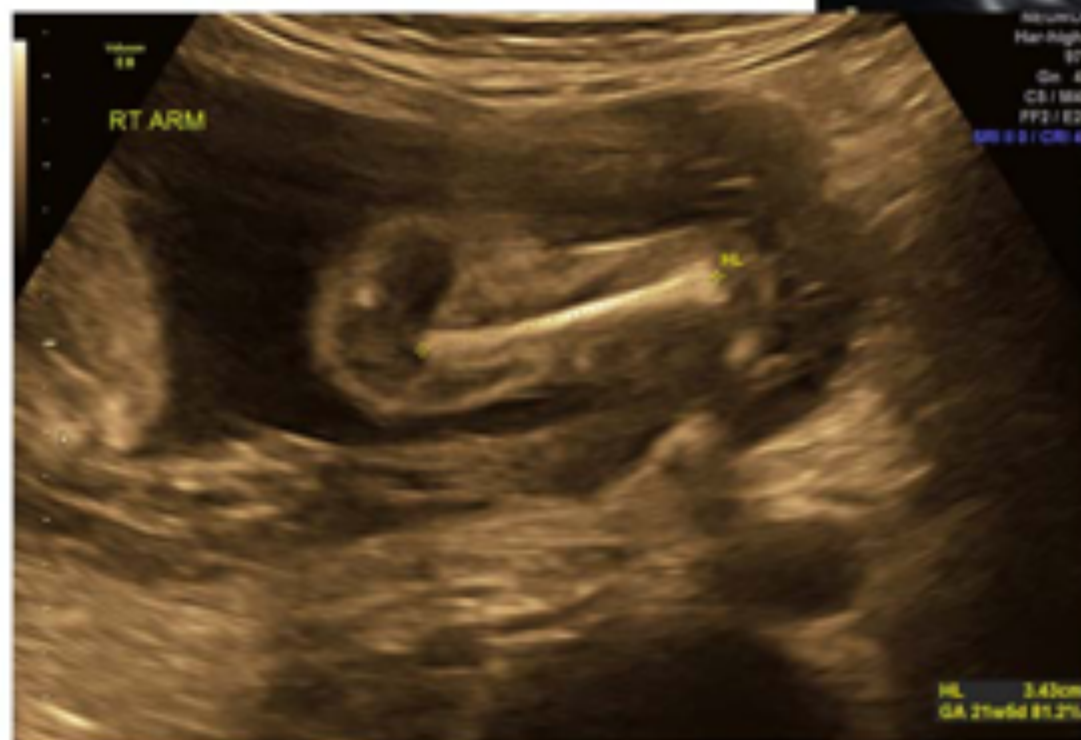

Radius/ulna



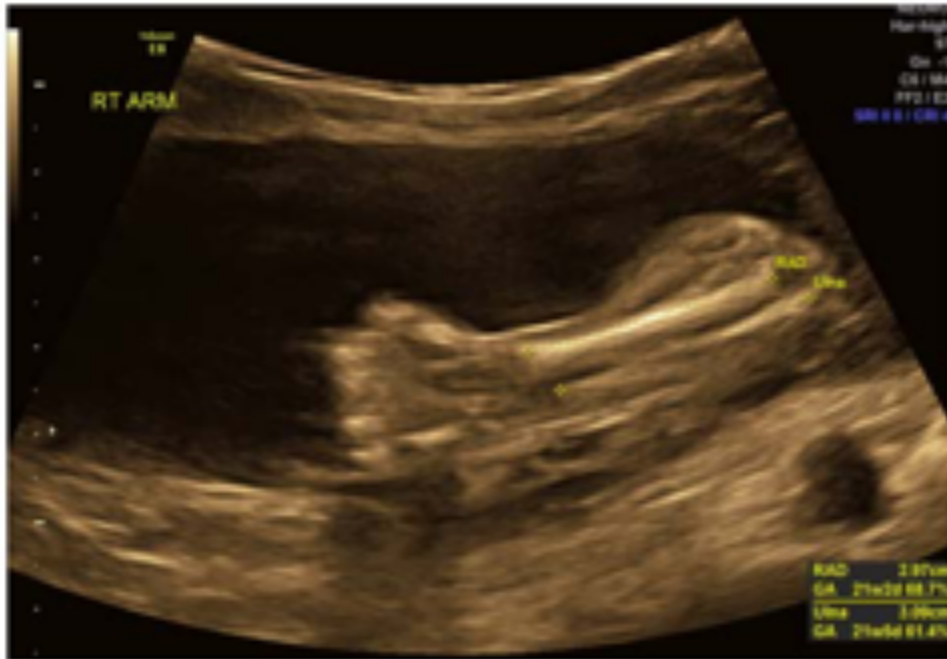

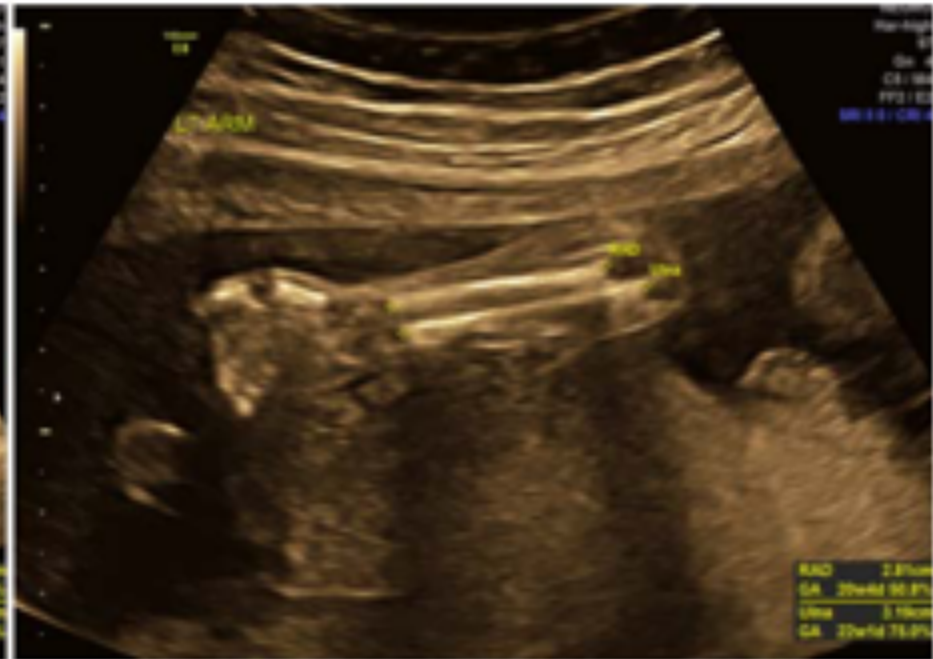

Hands/digits

numbering is not required

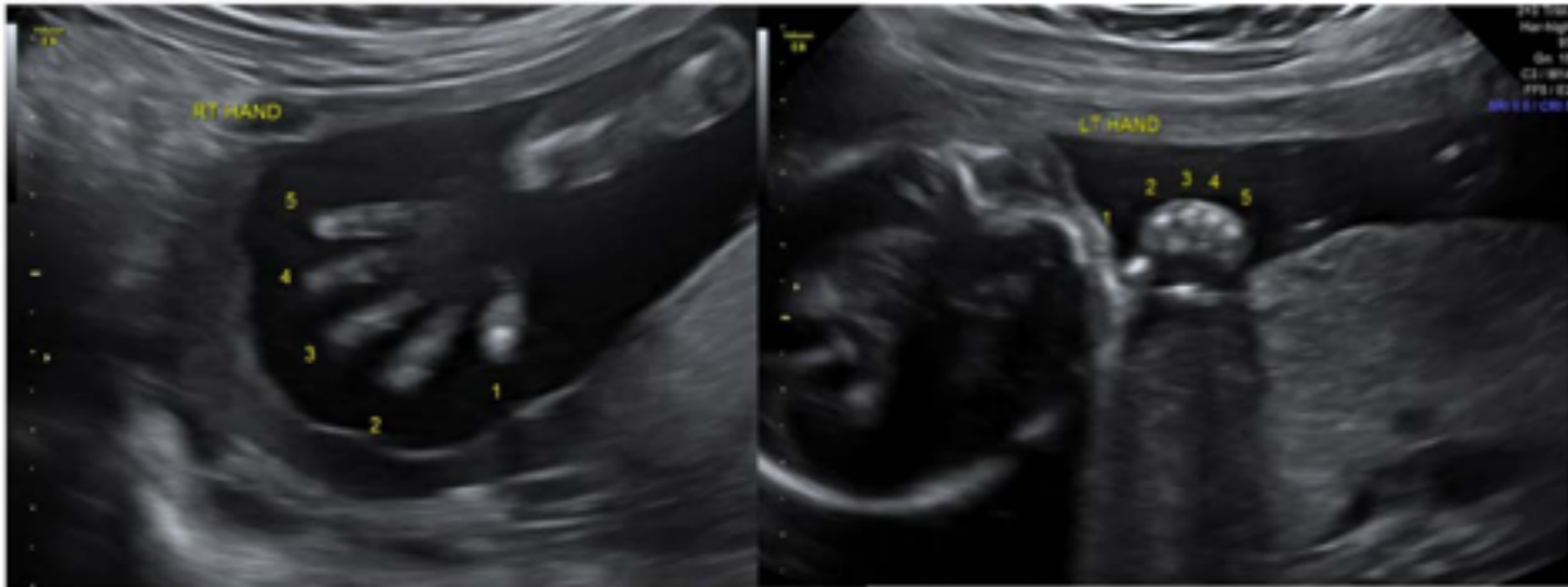

Lower extremity

Example of Architecture - foot to lower leg



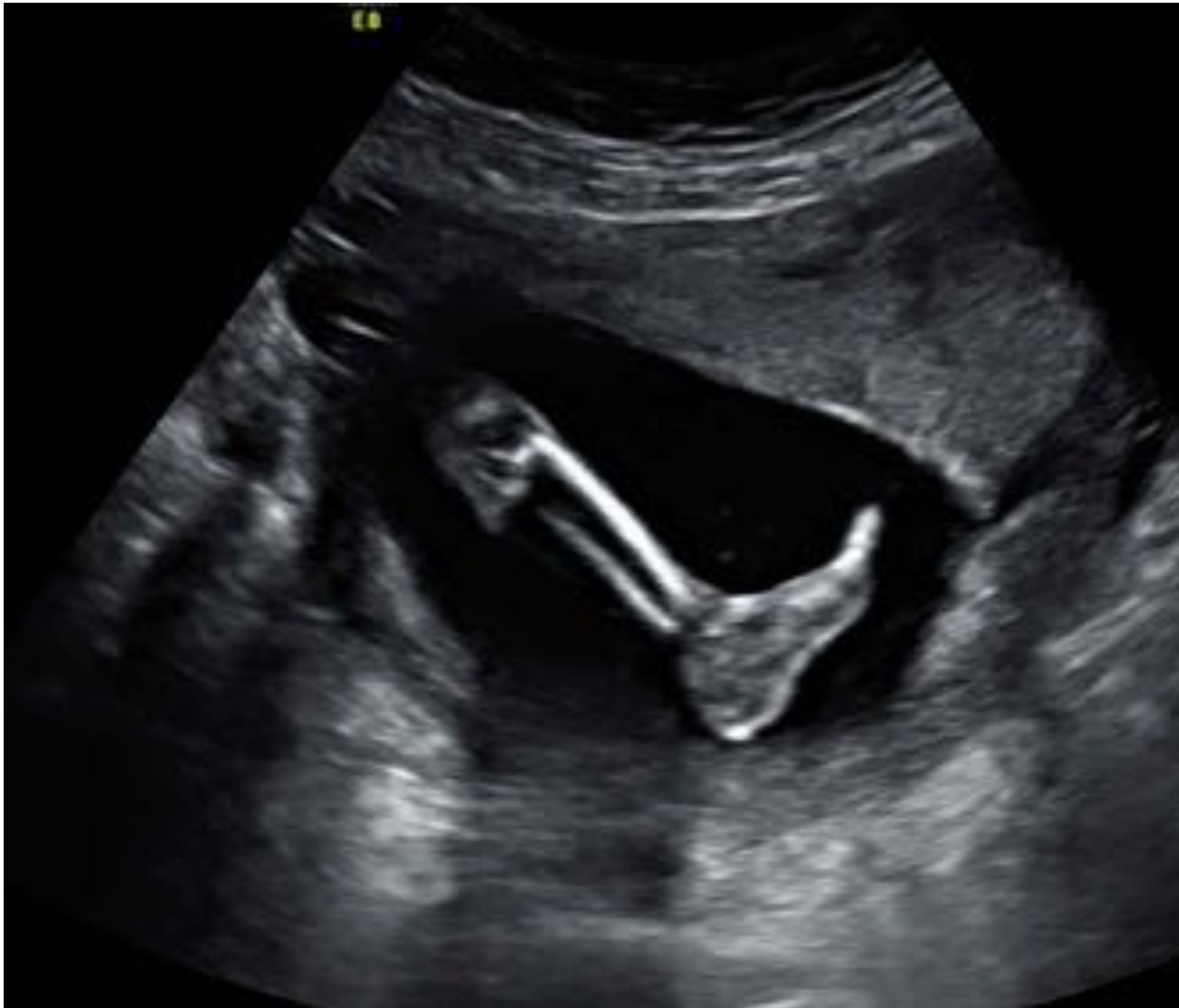

Tibia/fibula



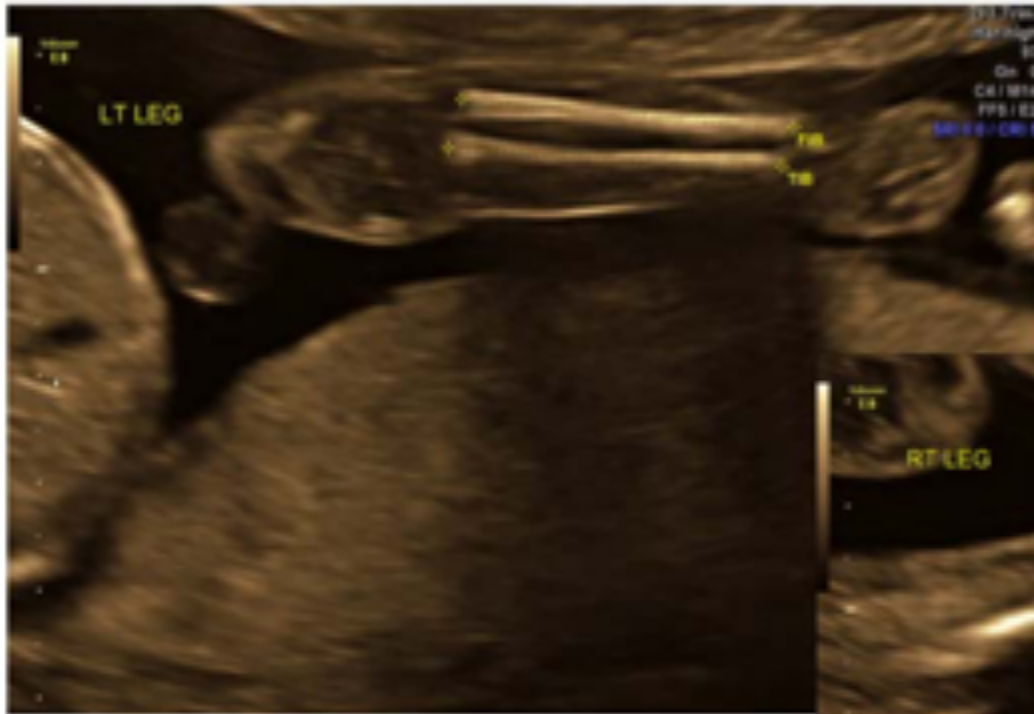

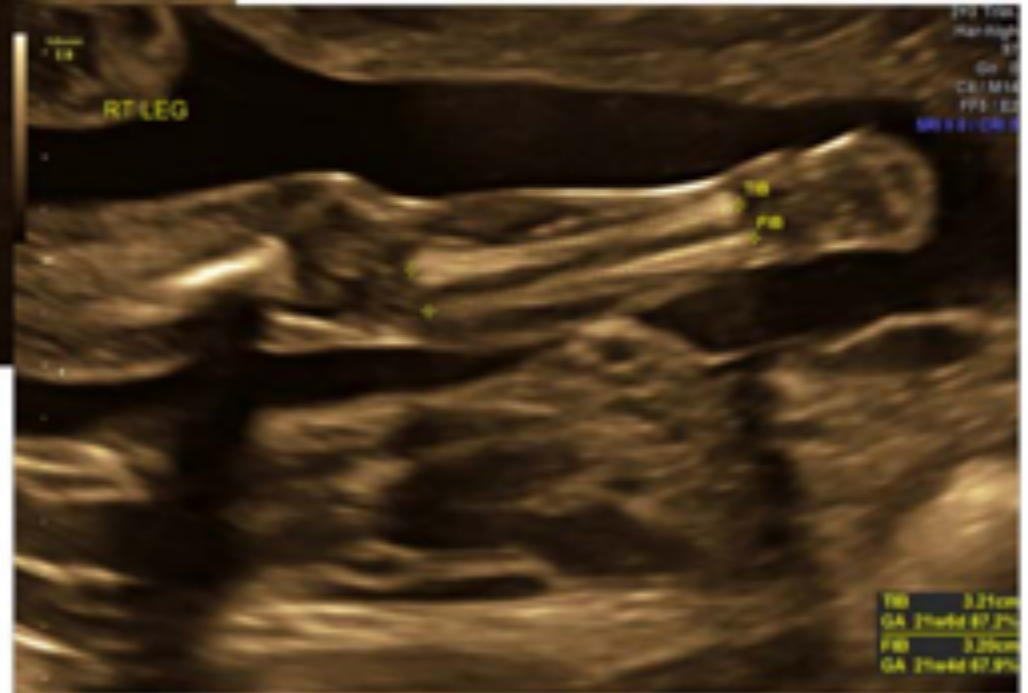

Feet/toes



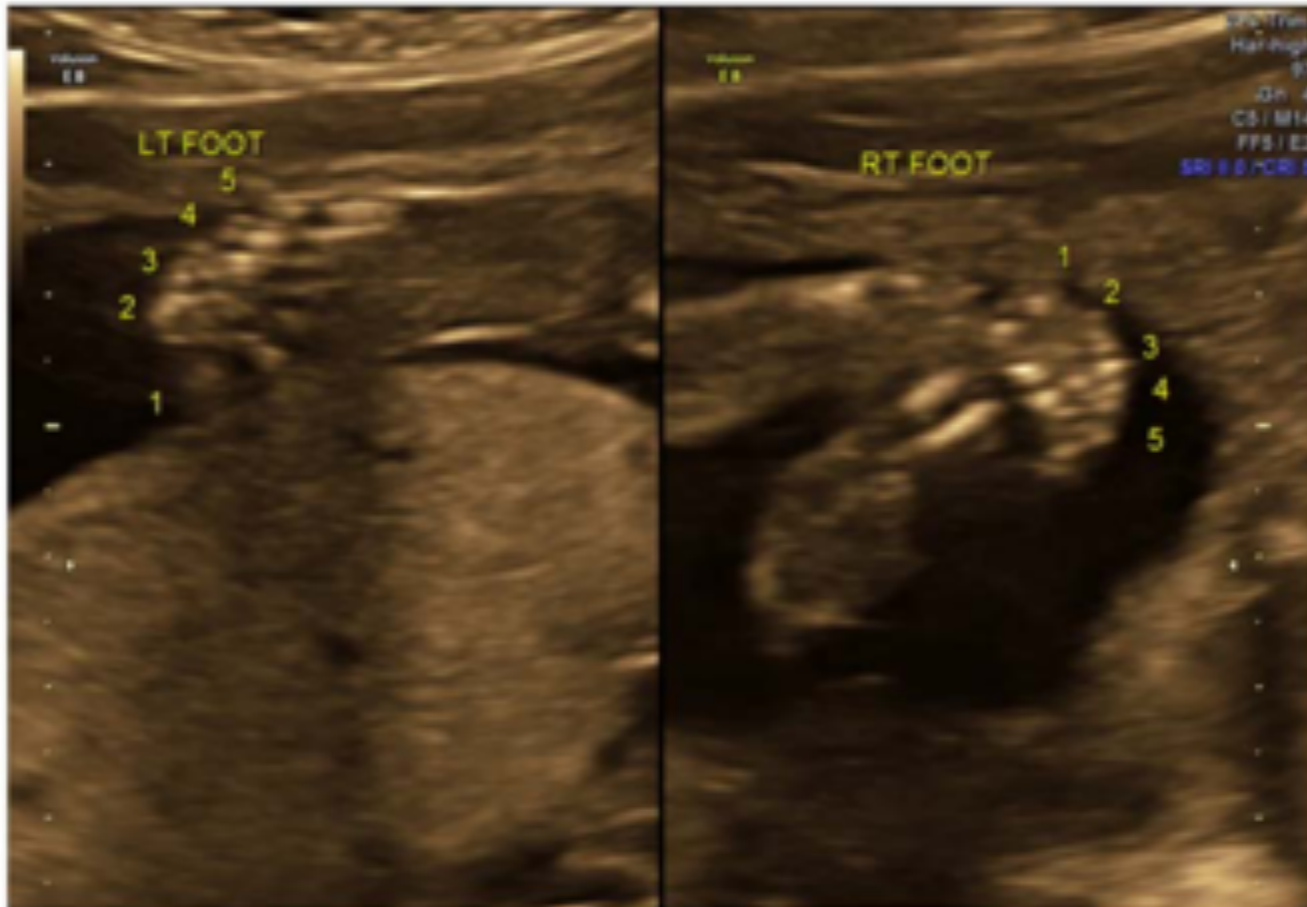

Feet/toes



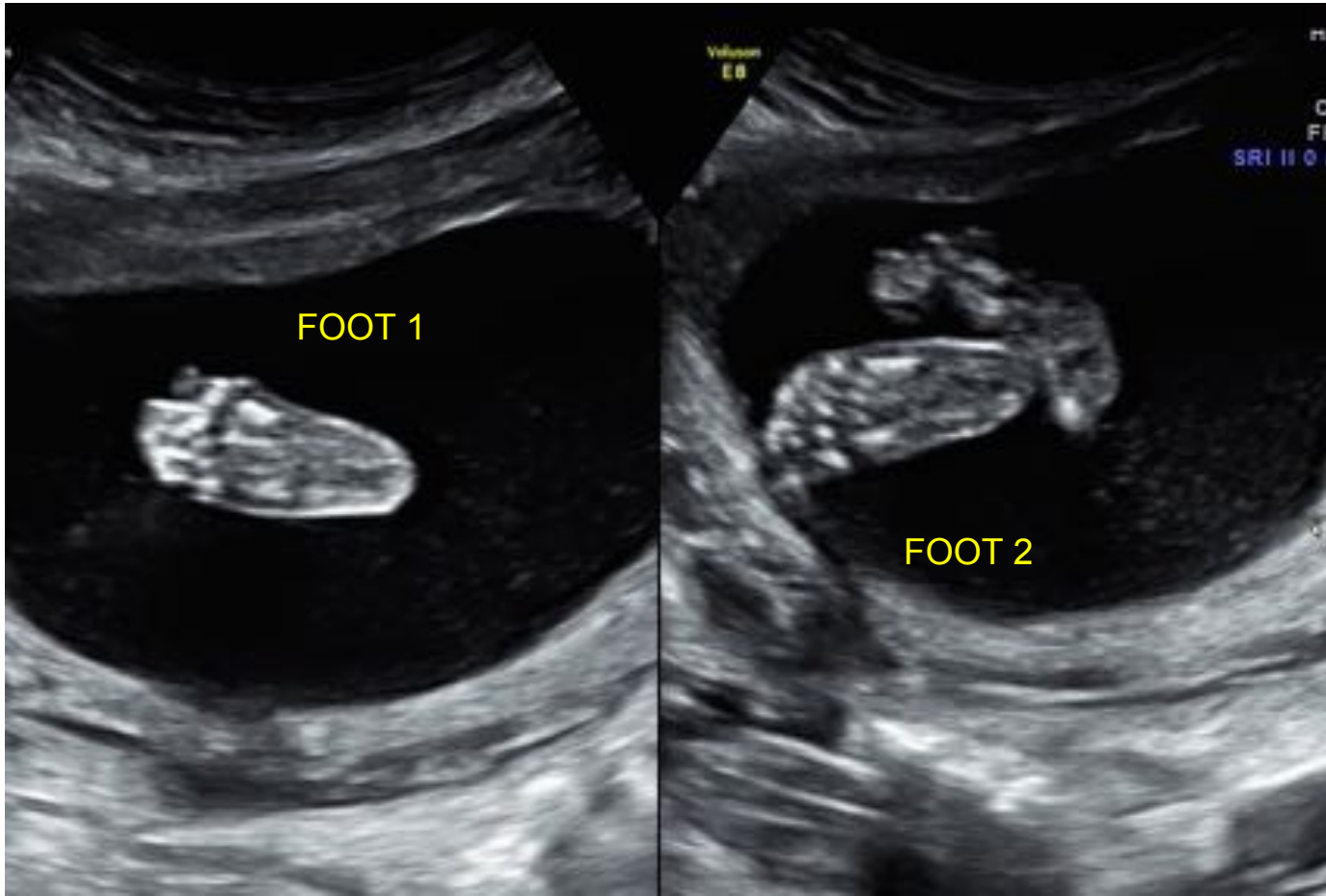

Gallbladder



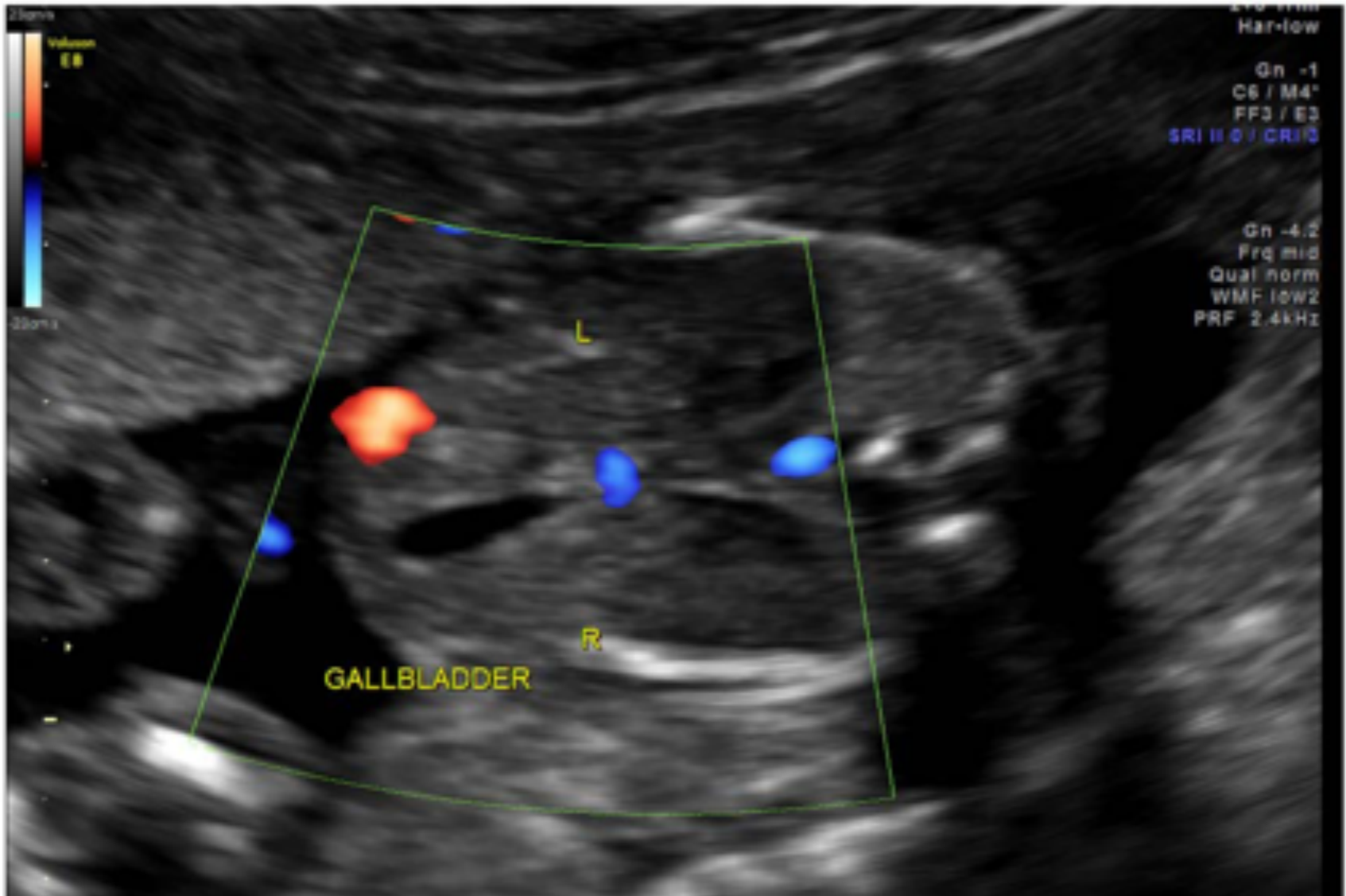

Gallbladder



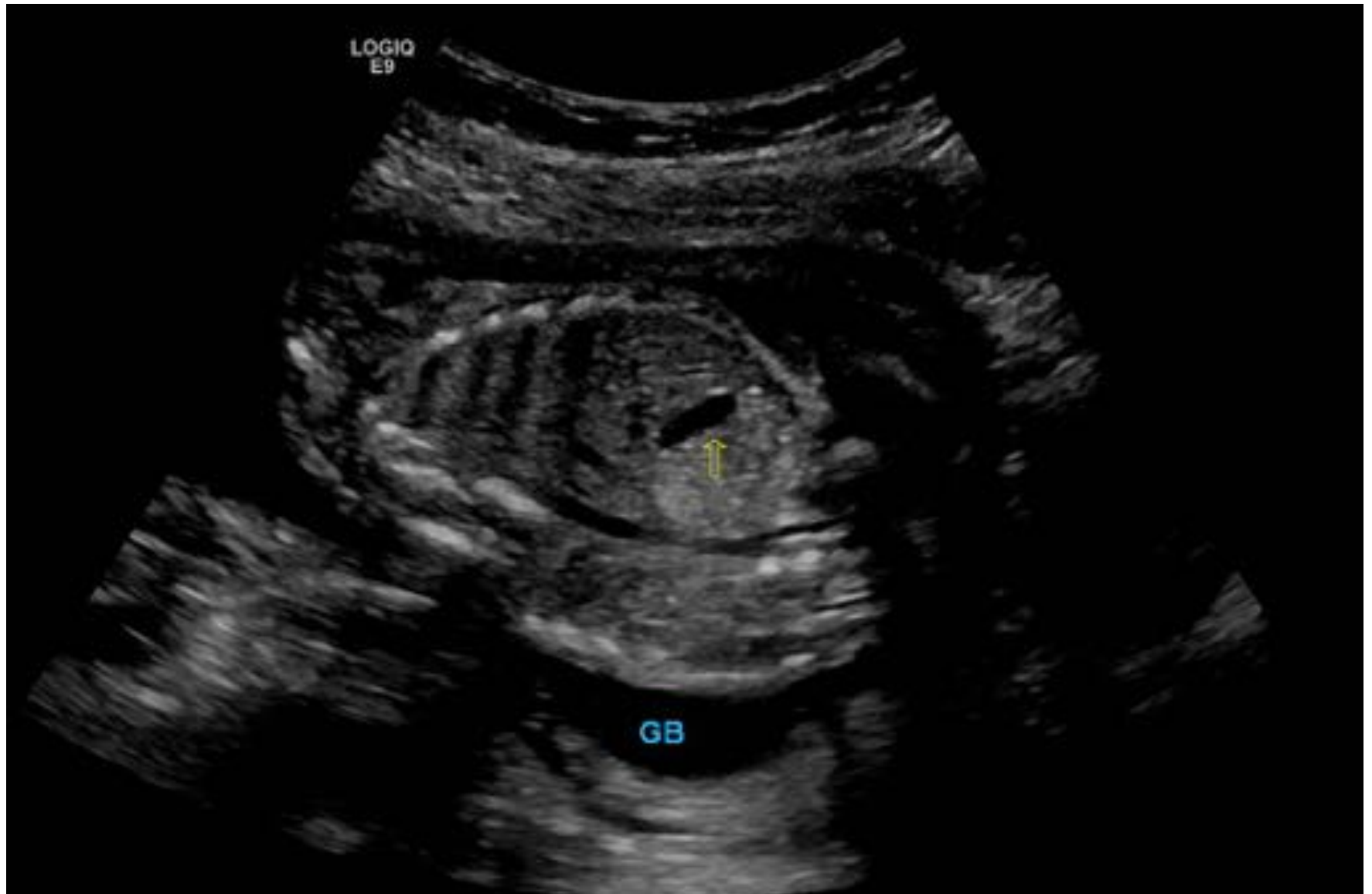

Fetal Sex/Female



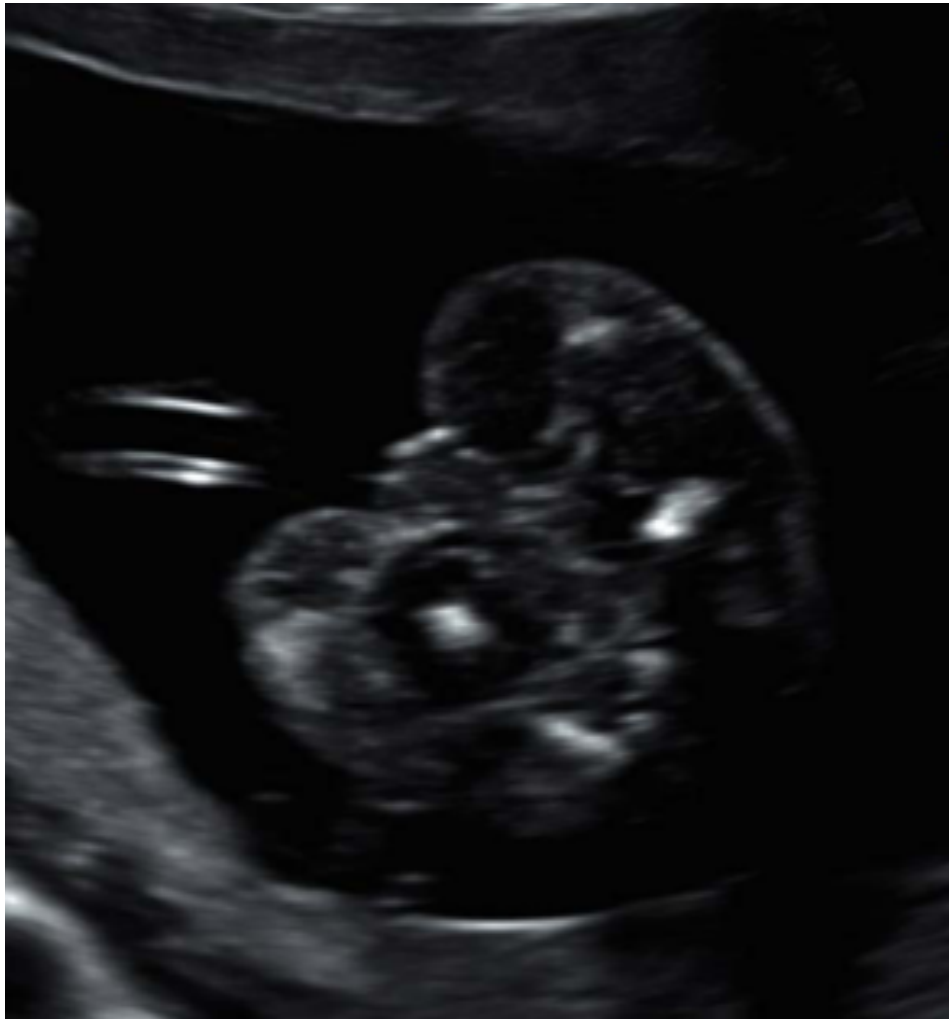

Fetal Sex/Male

